

Ondřej Naňka
Institute of Anatomy



LEBKA A OSOVÝ SKELET

SKULL AND AXIAL SKELETON

ala minor ossis
sphenoidalis

fissura orbitalis
superior

cellulae
ethmoidales

concha nasalis
media

concha nasalis
inferior

angulus
mandibulae

sutura
sagittalis

sutura
lambdoidea

sinus frontalis

lamina cribrosa
ossis
ethmoidalis

septum nasi

os zygomaticum

sinus maxillaris

mandibula











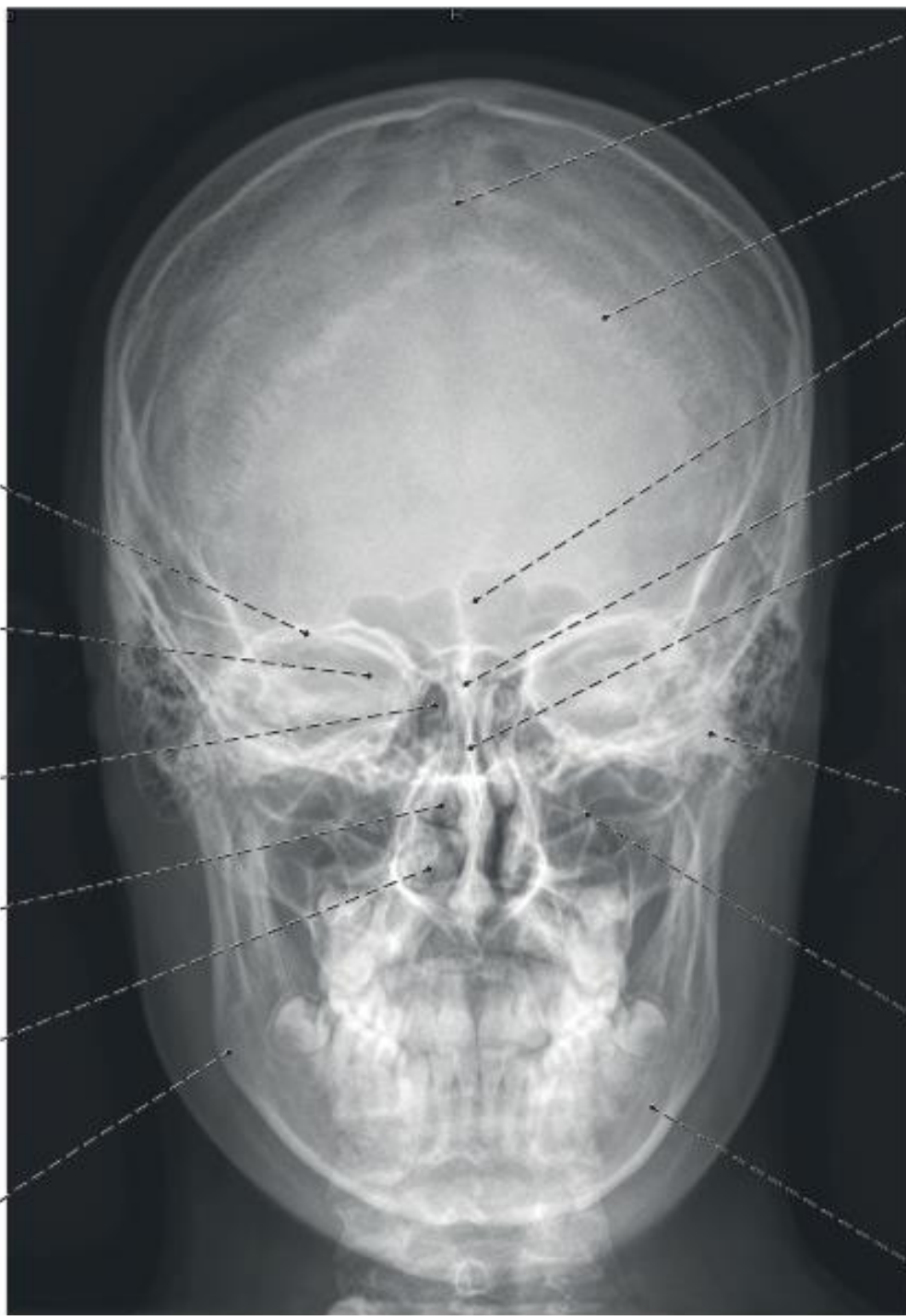

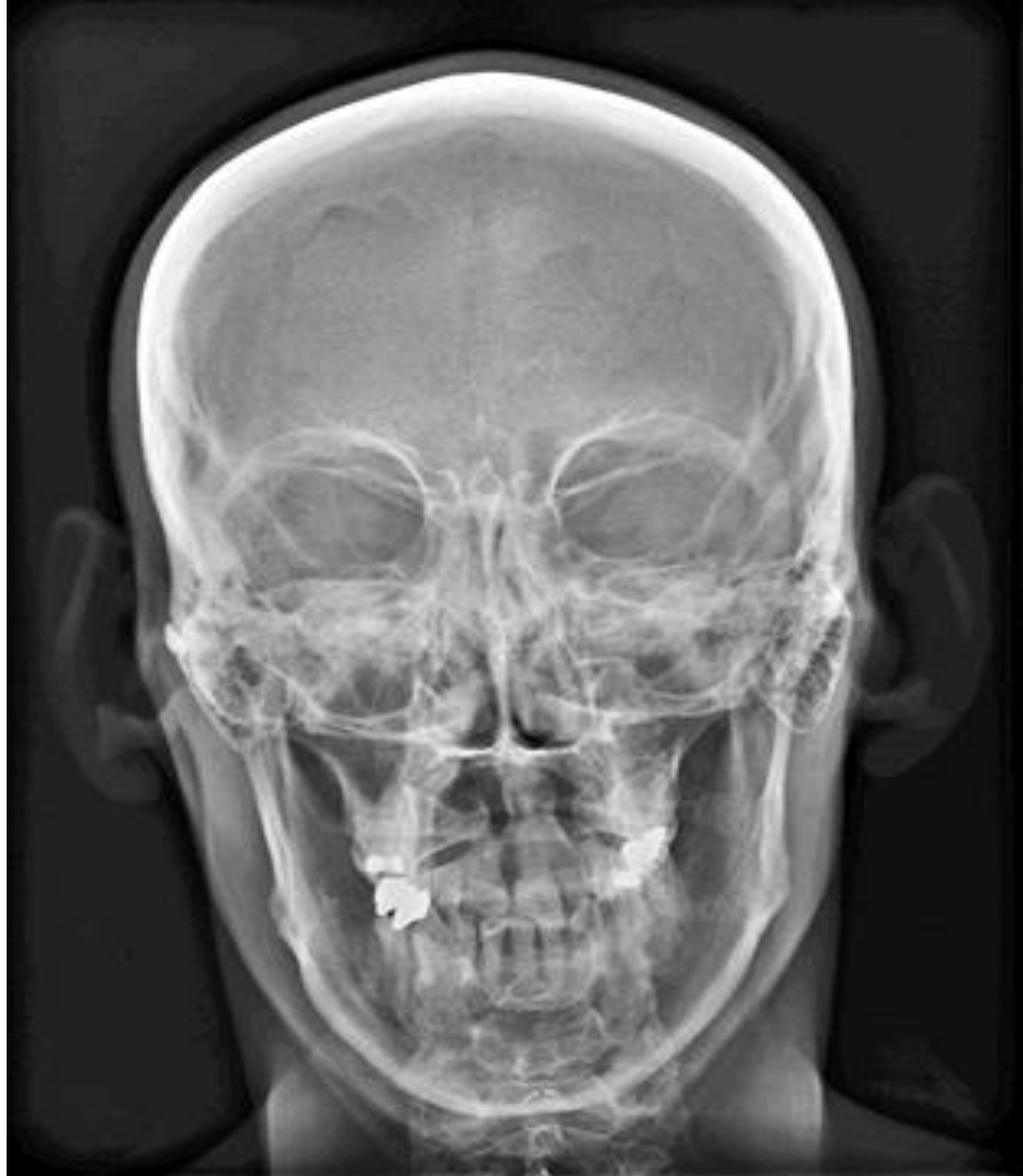

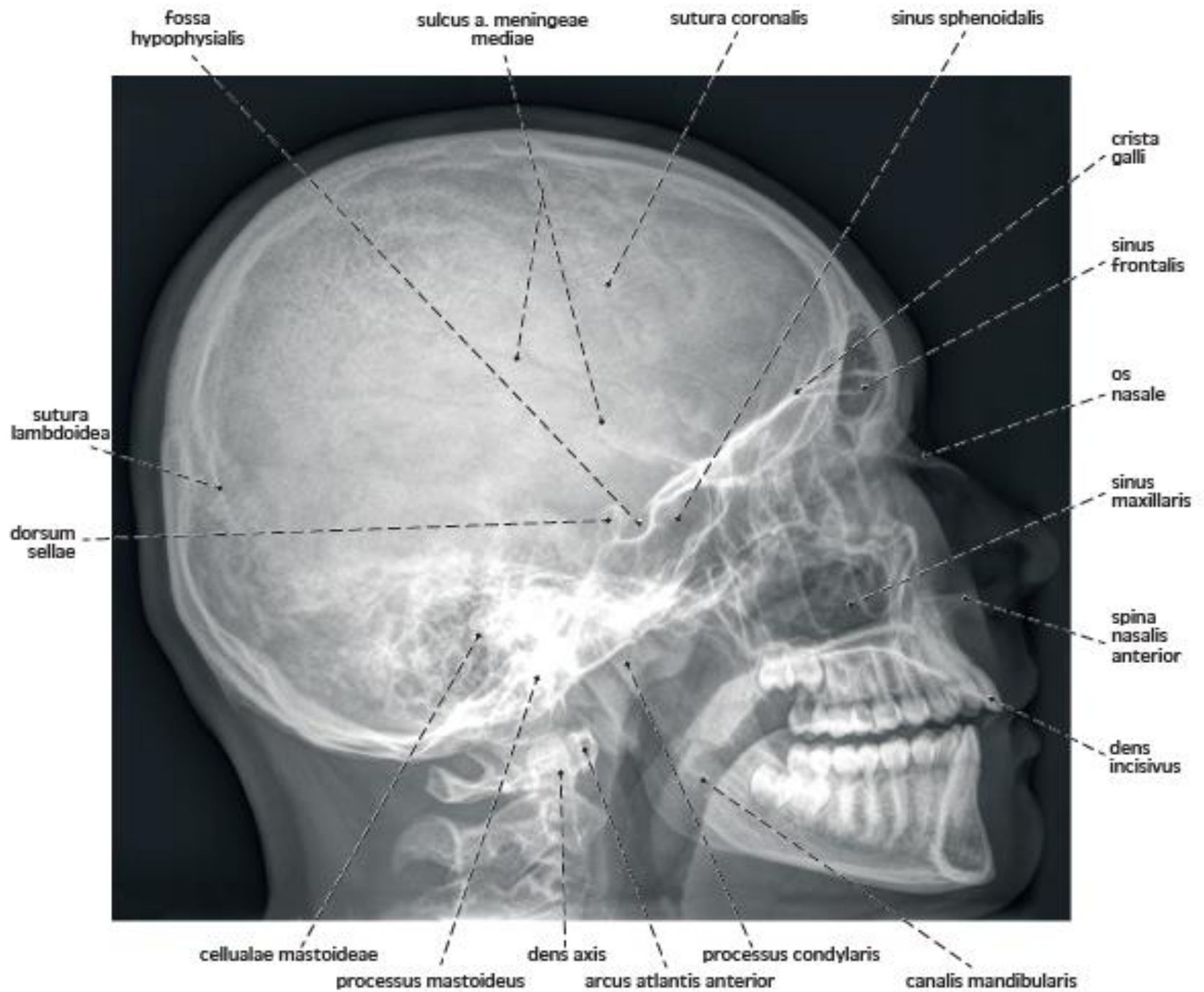

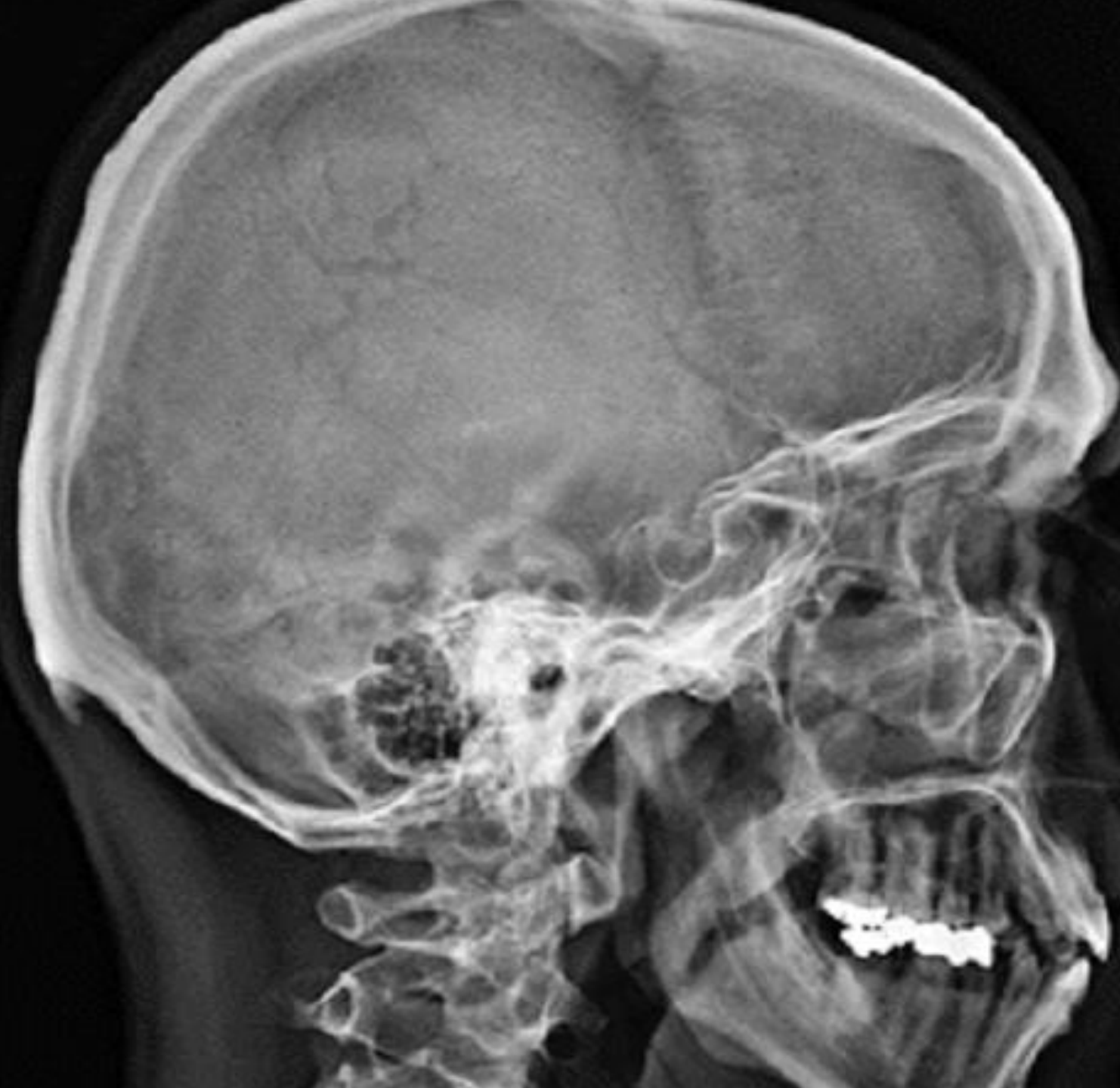

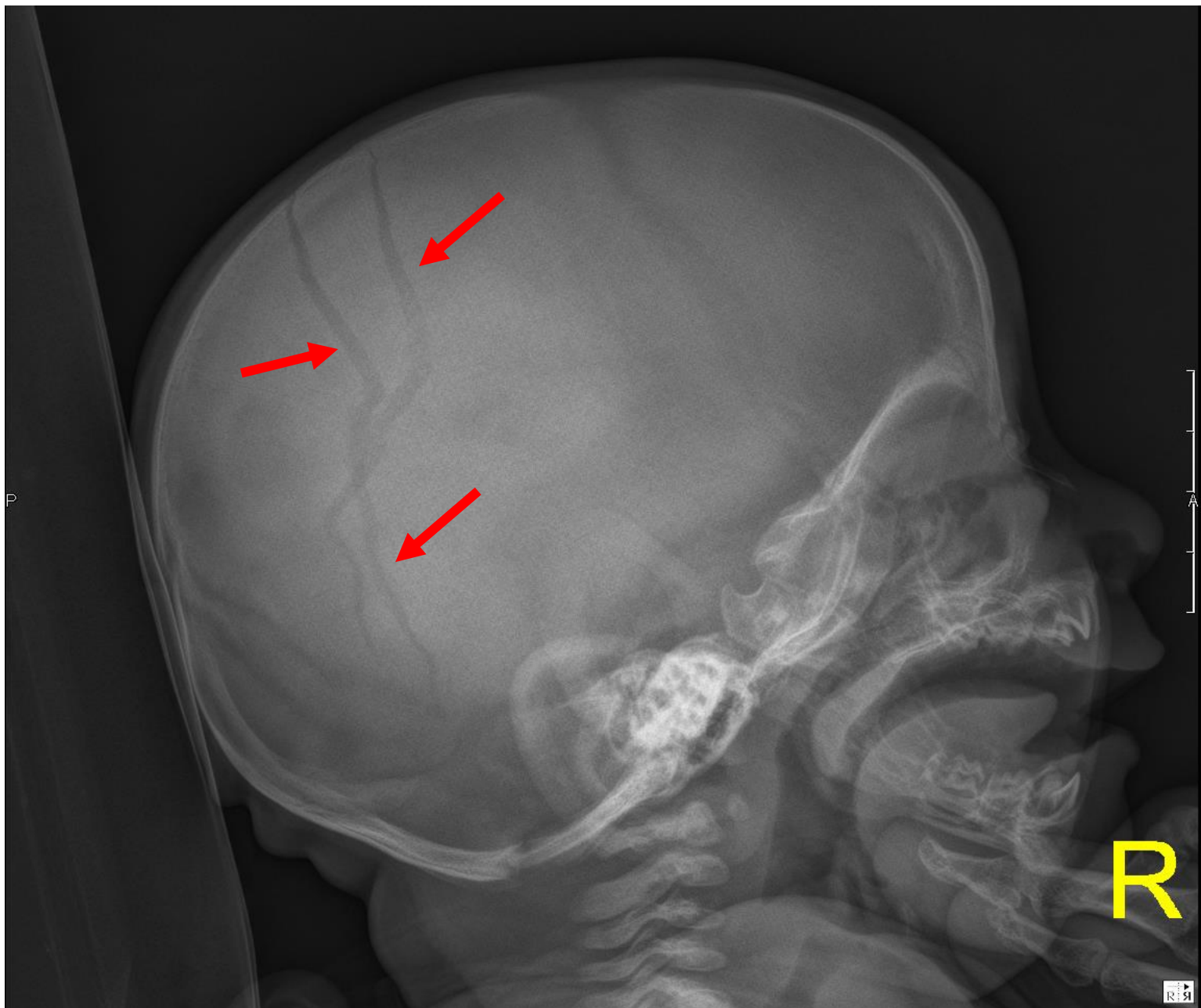

Fr. ossium parietalis bilateralis

fonticulus anterior

sutura sagitalis

os interparietale

sutura coronalis

sutura metopica

sutura lambdoidea

os occipitale

8 měsíků / 8 months





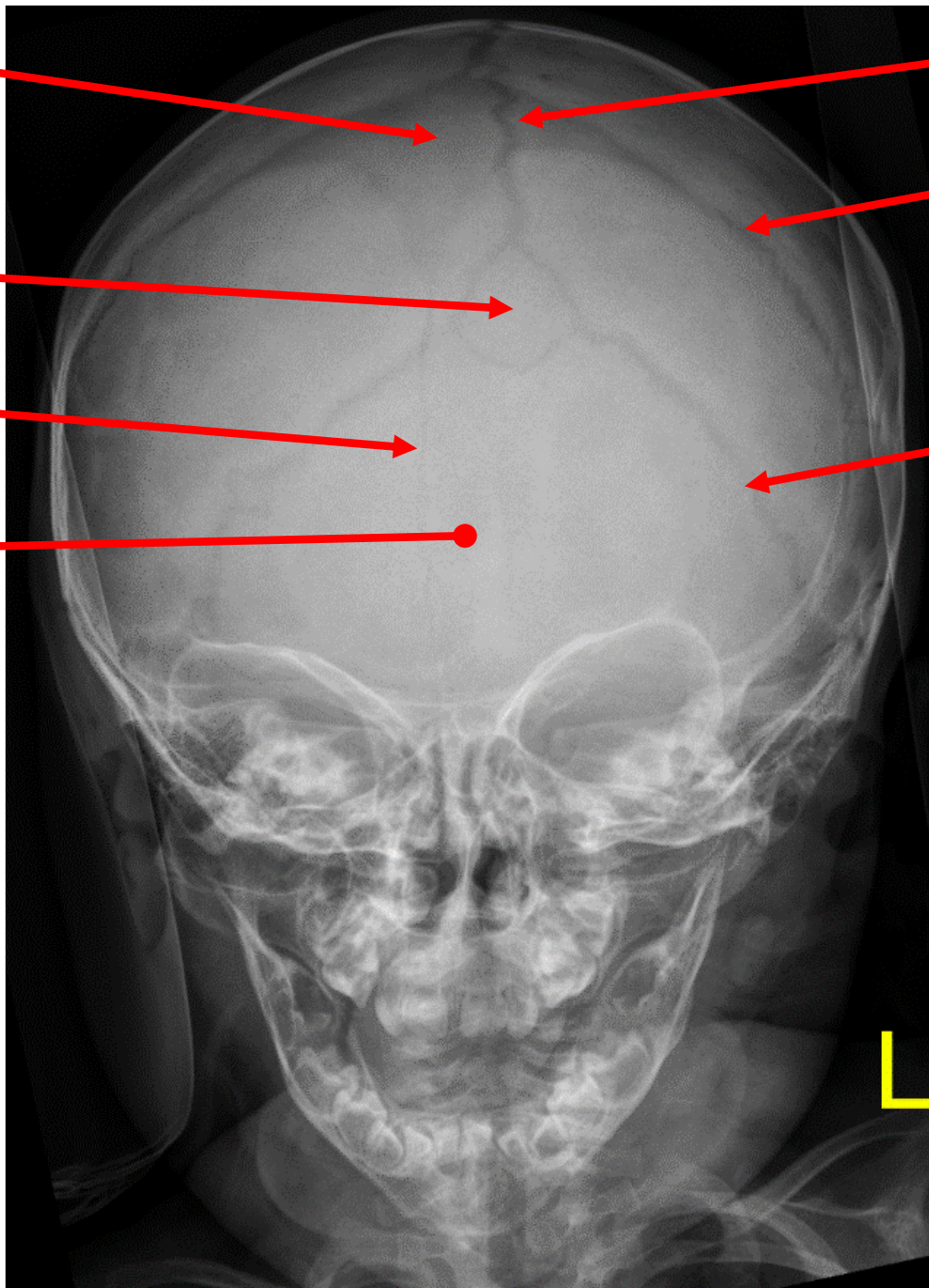

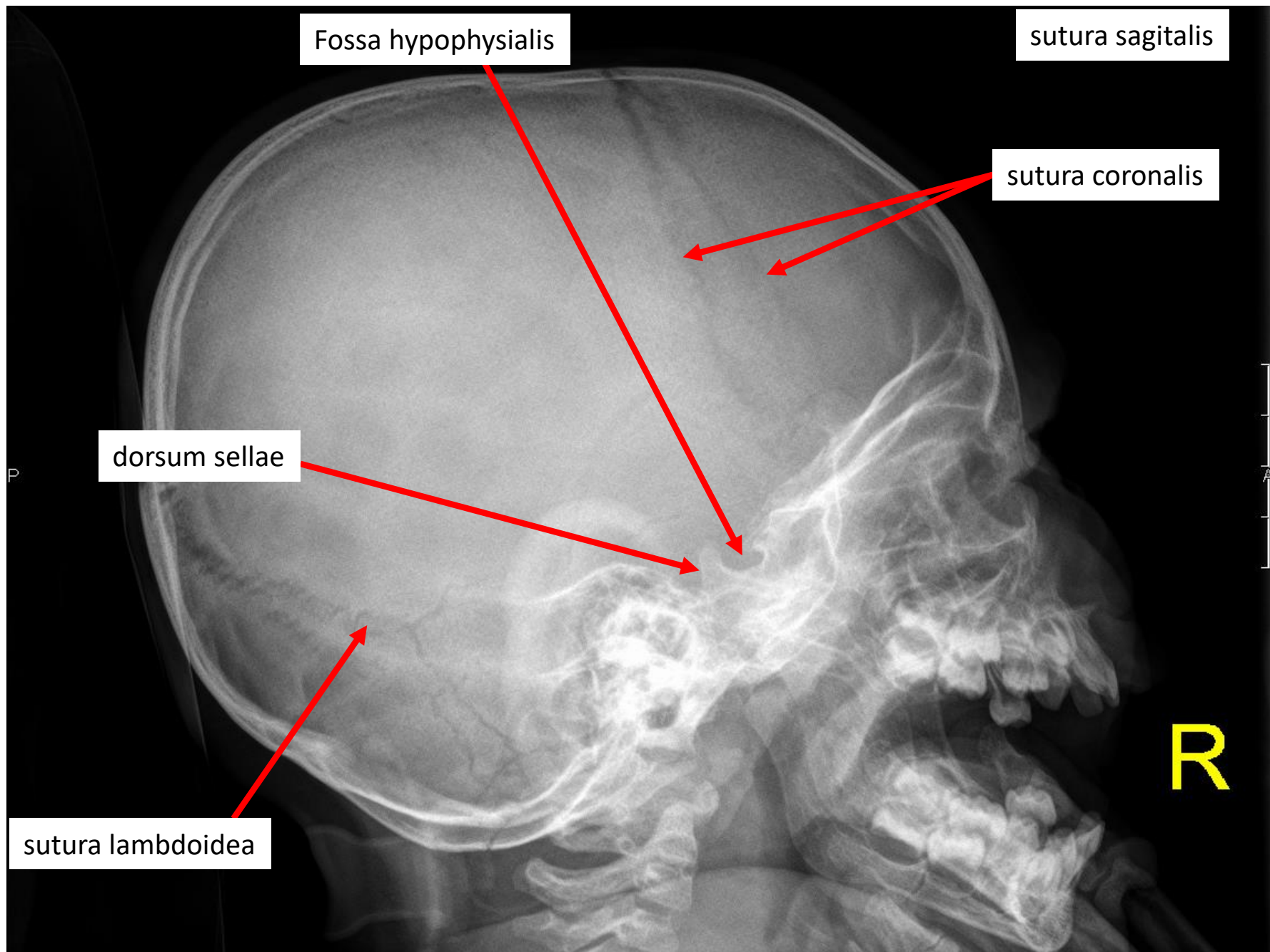

16 měsíců / 16 months

sinus frontalis

orbita

sinus maxillaris

dens axis

os zygomaticum

foramen magnum

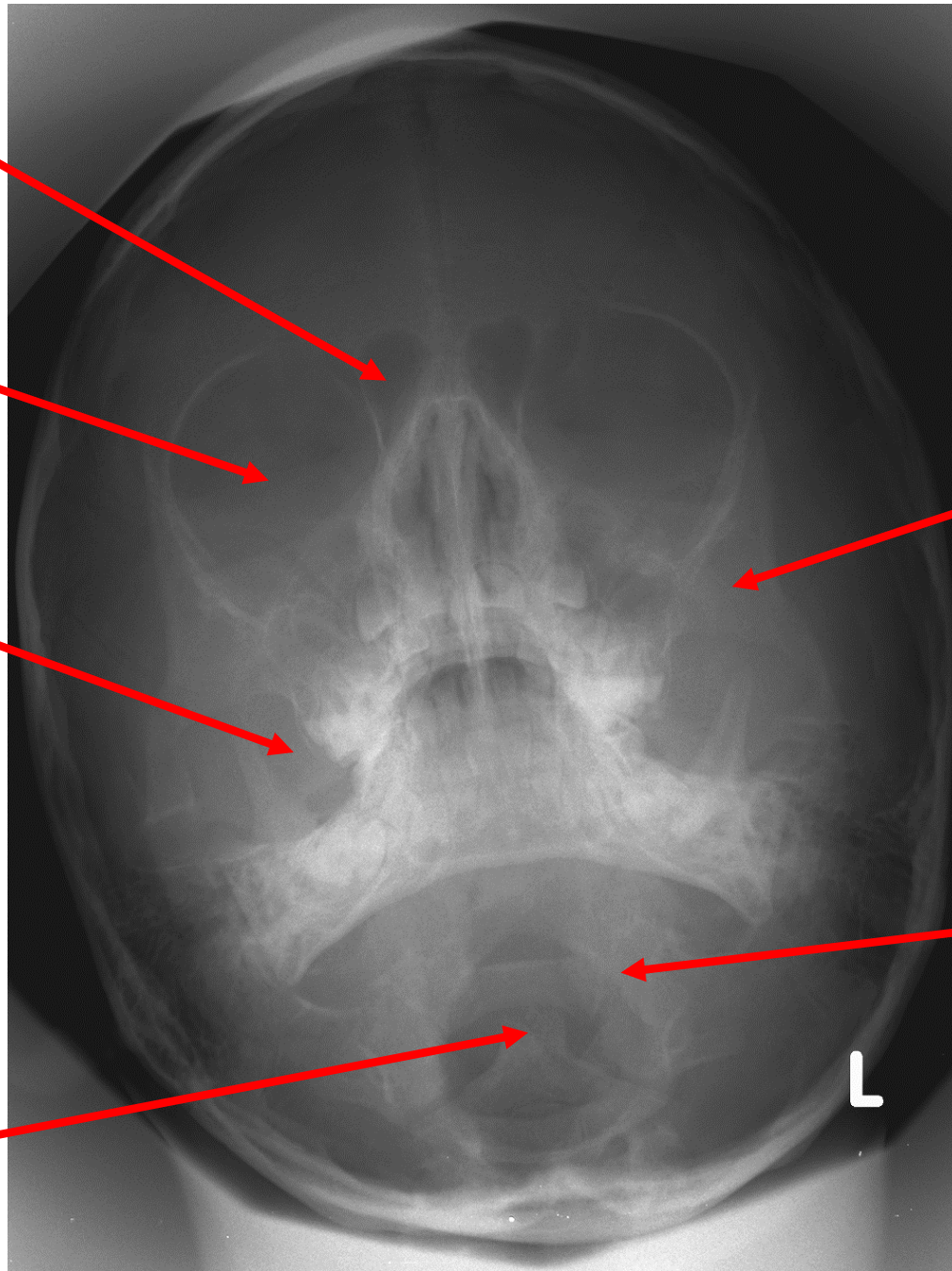

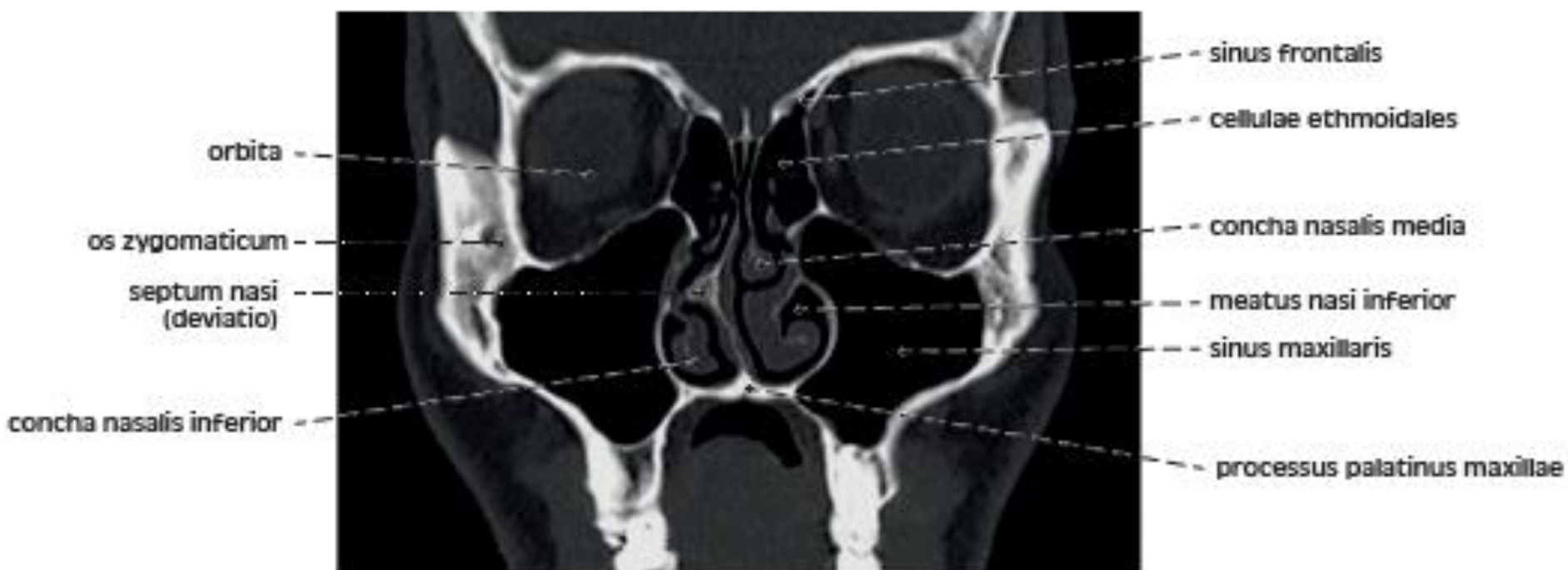

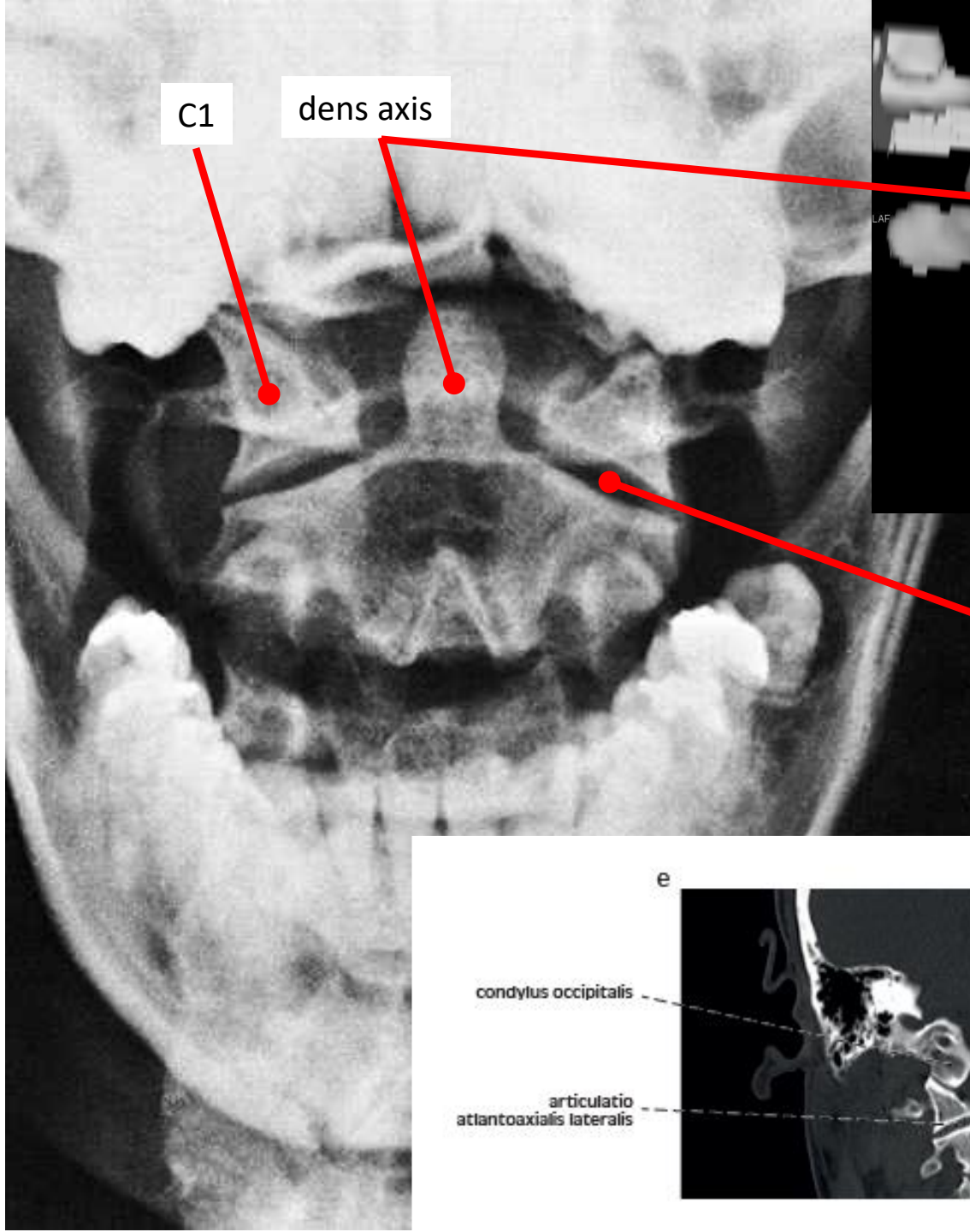

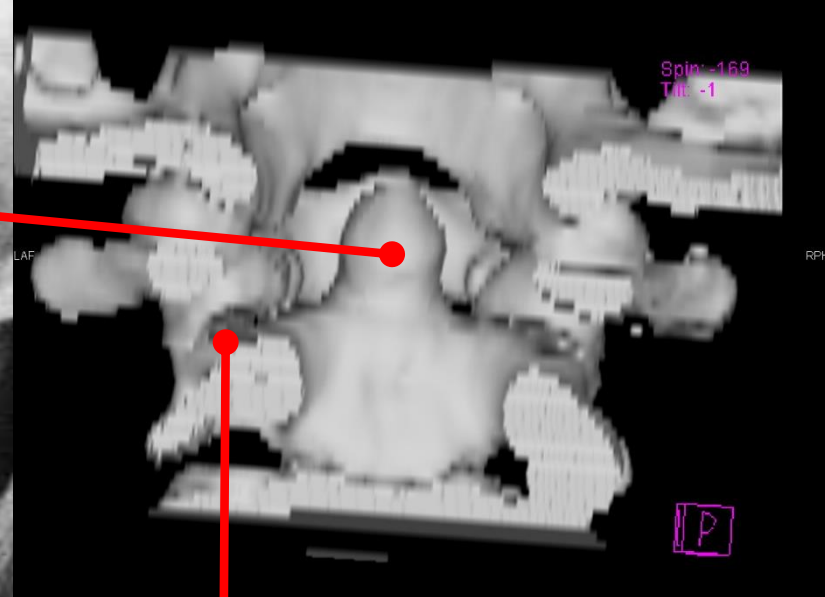

art. atlanto-axialis lateralis







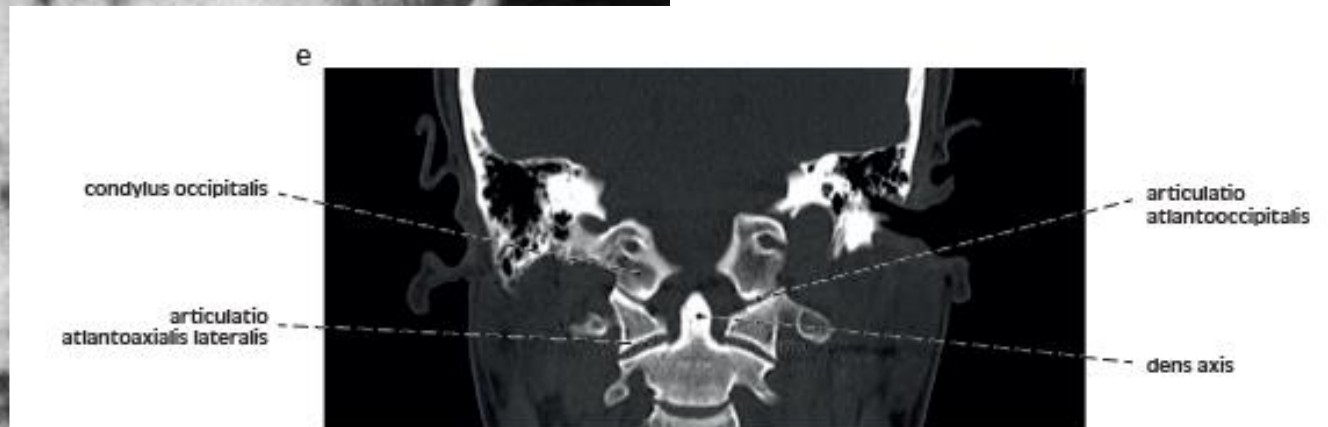

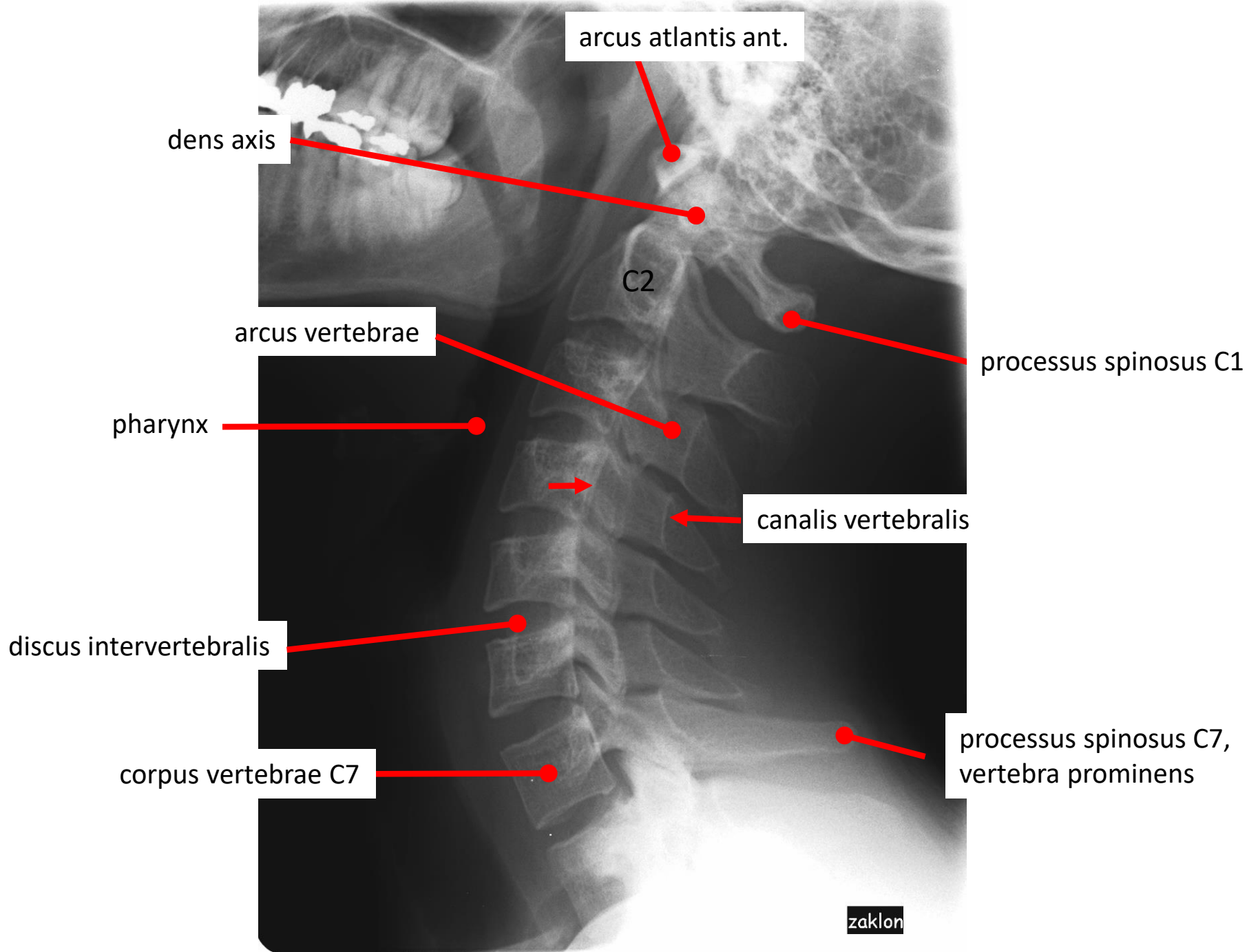

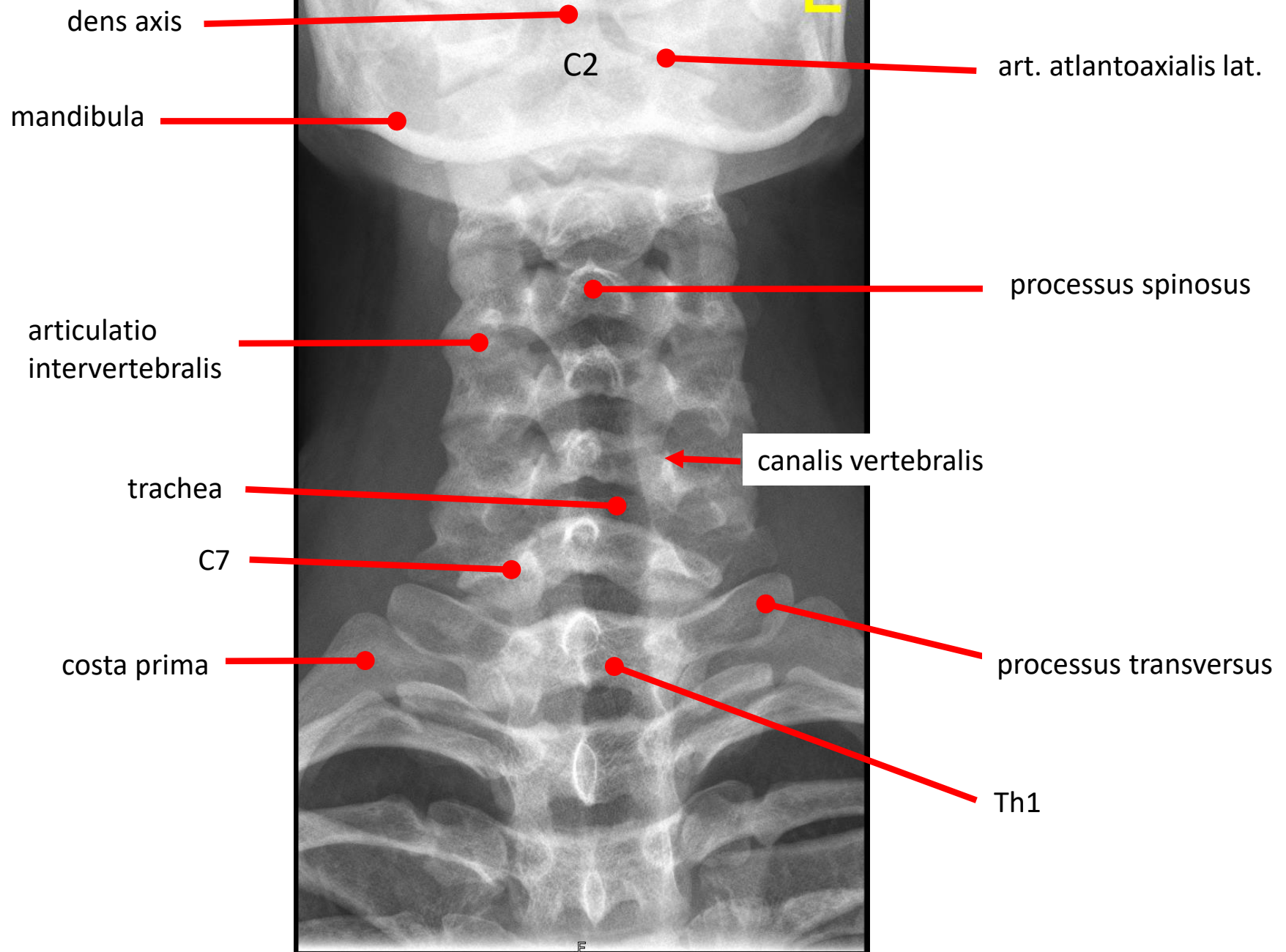

301 Sn 13
SP 57.6

arcus atlantis ant.

C2

dens axis

pharynx

P

canalis vertebralis,
medulla spinalis

discus intervertebralis

processus spinosus

SL 4
TR 6716.2
TE 110.0
90
corpus vertebrae C7

W 1648

C 948

F



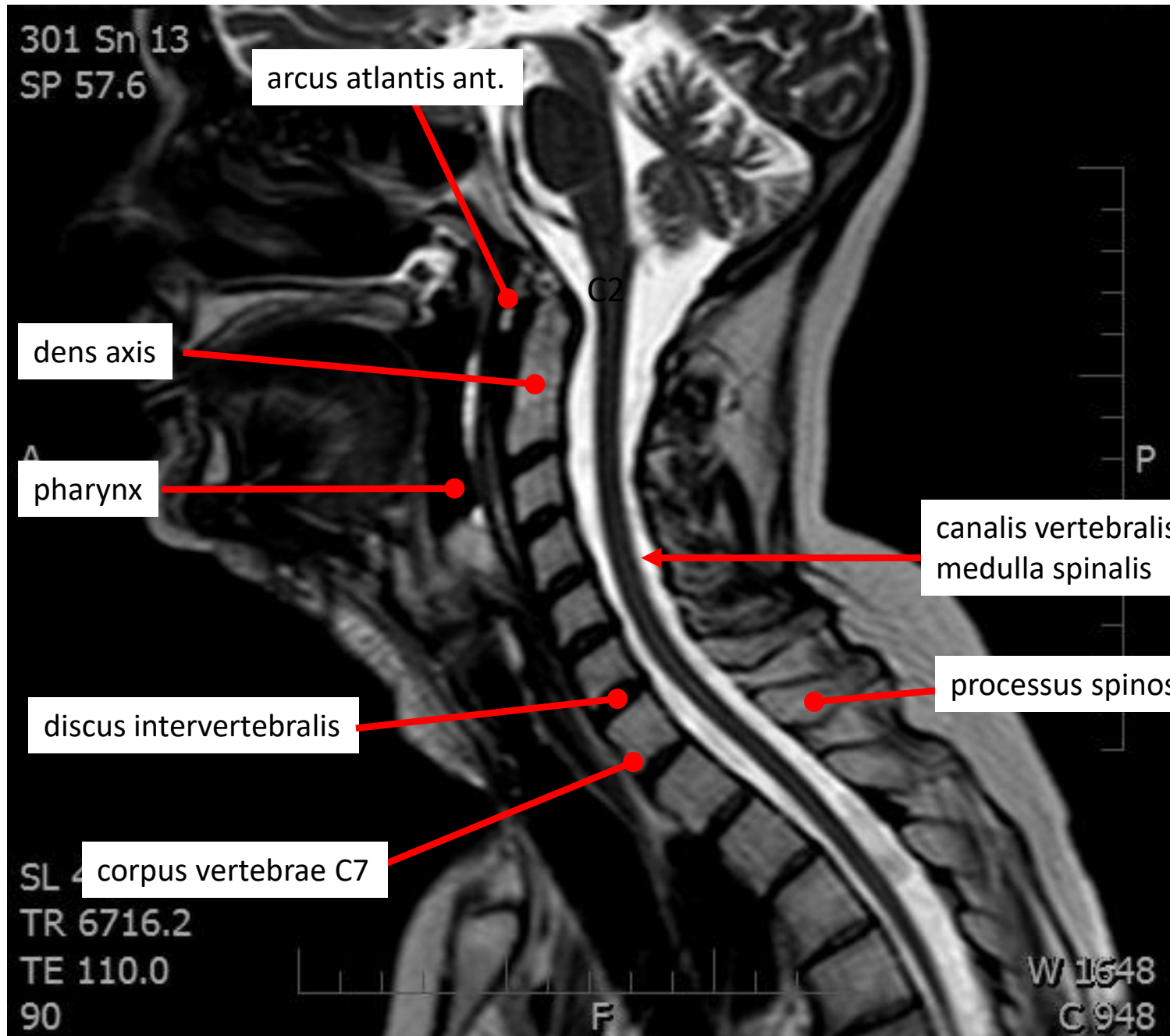

Canalis vertebralis C4



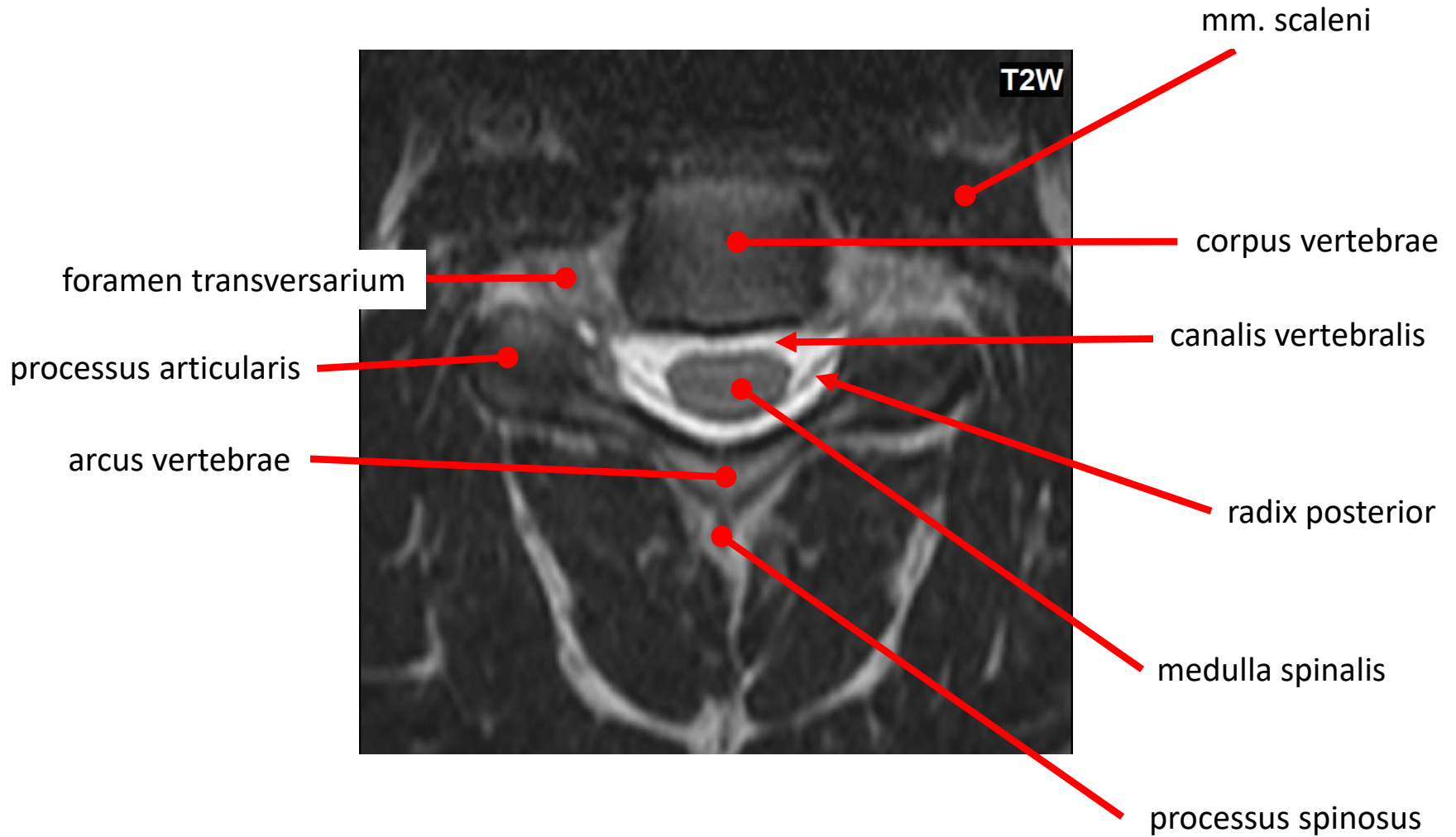

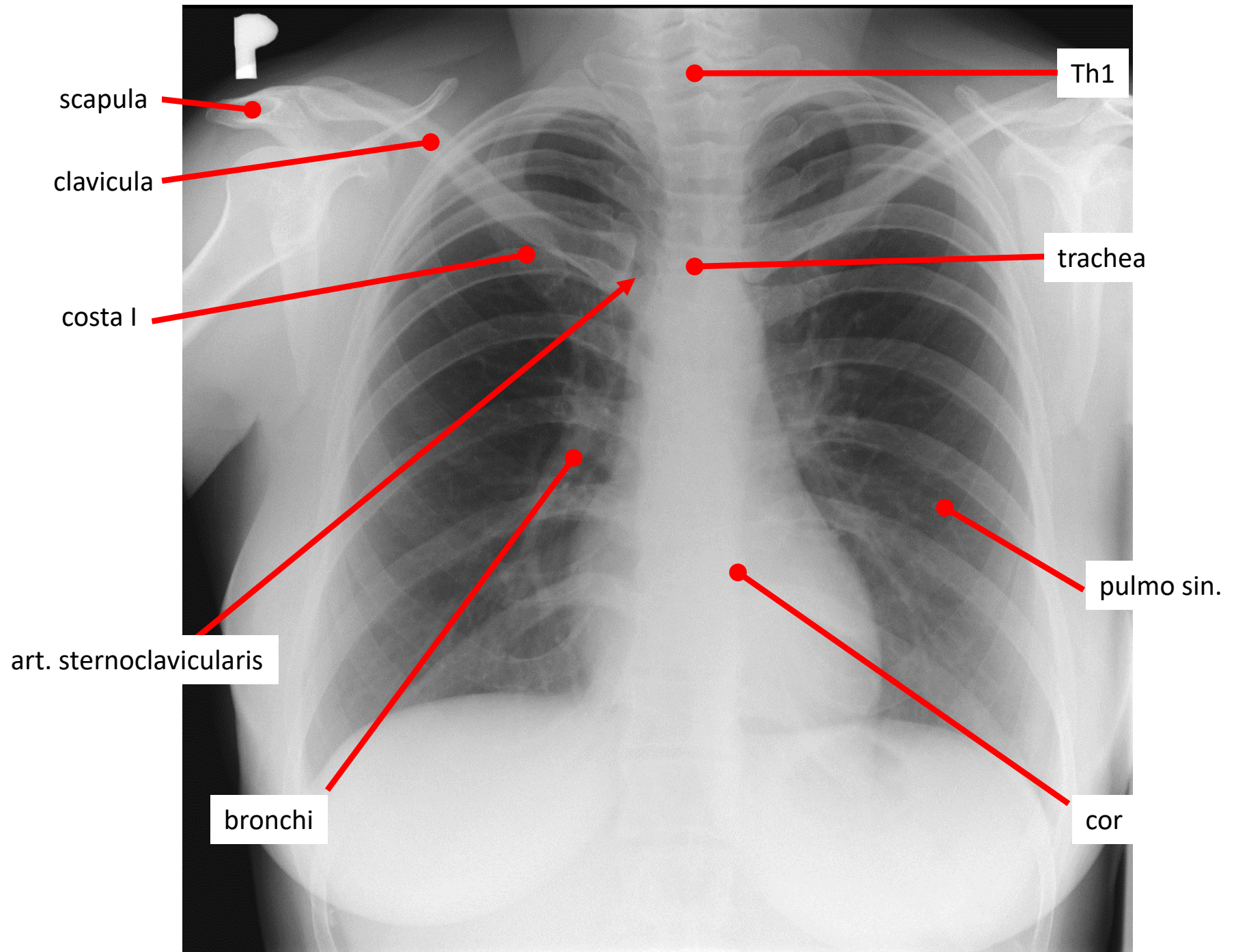

costa X

costa XII

processus costarius

R

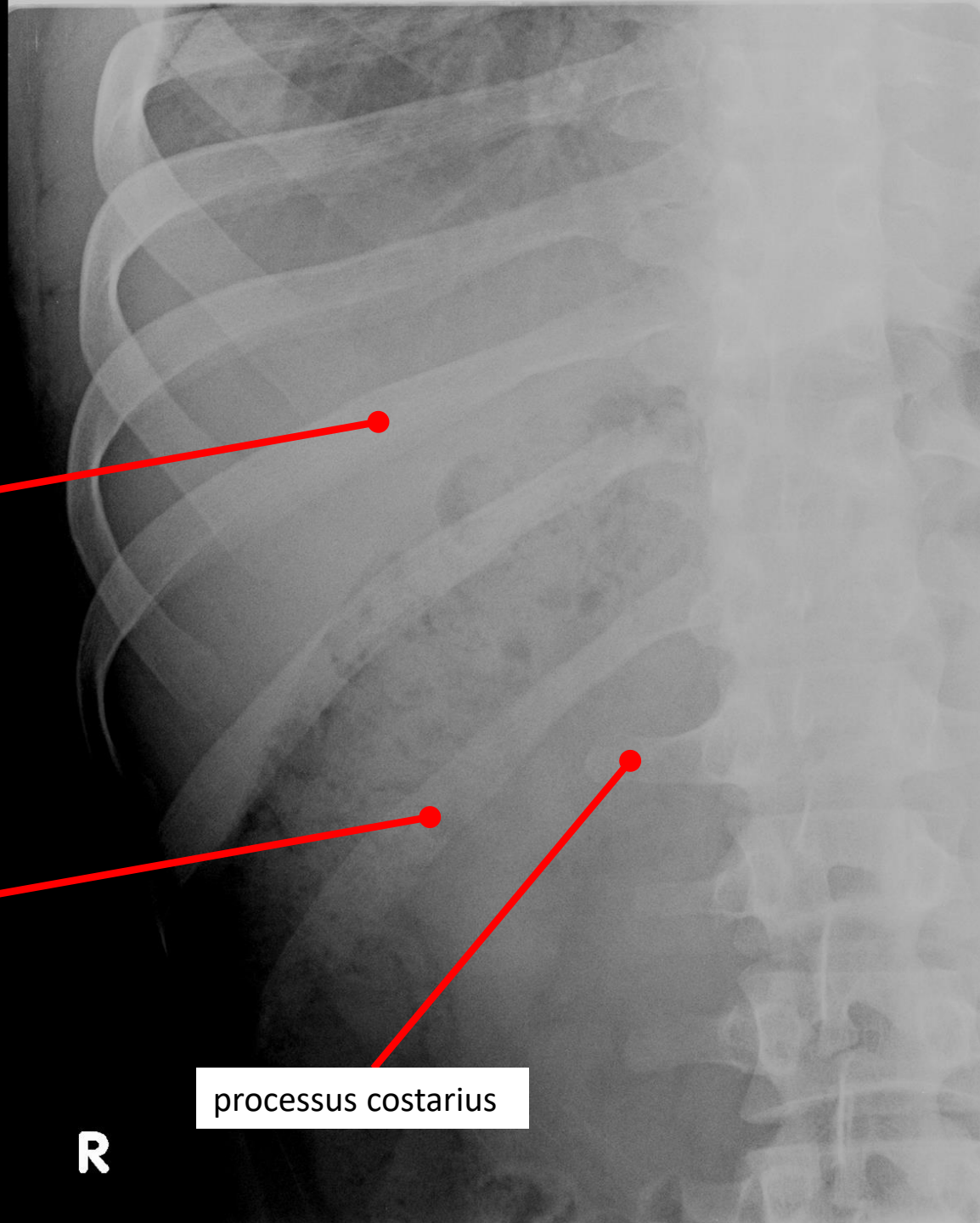

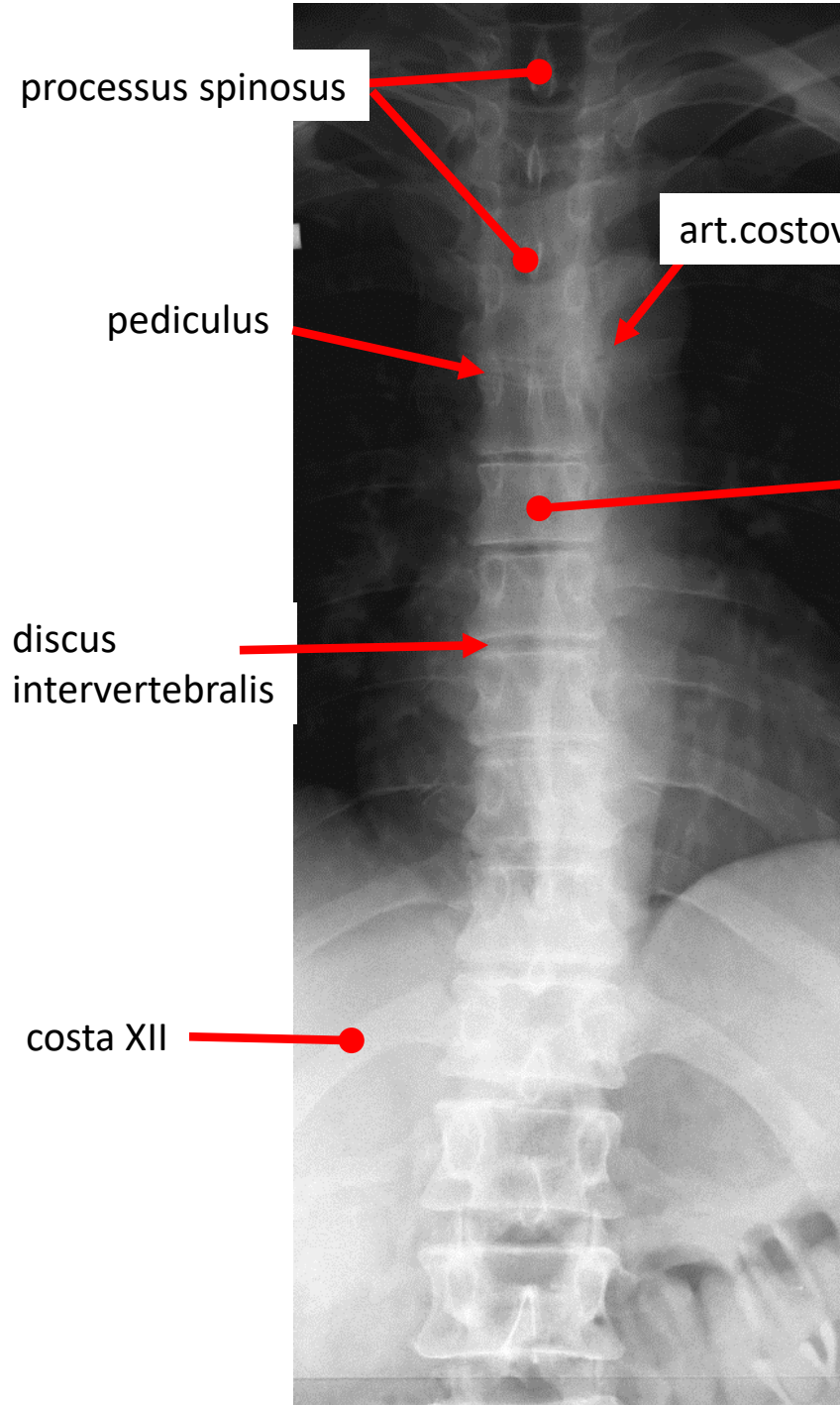

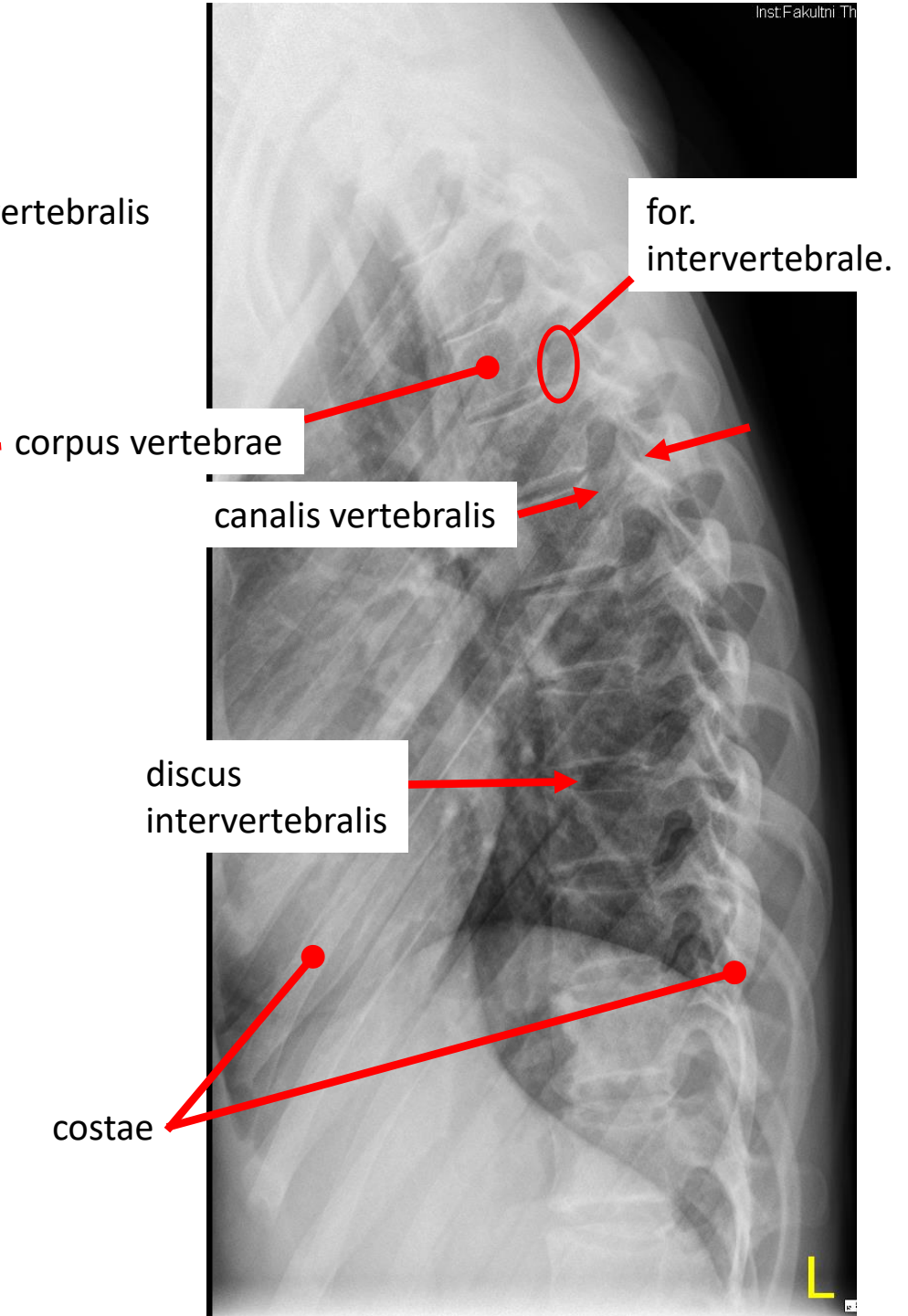

Canalis vertebralis Th8







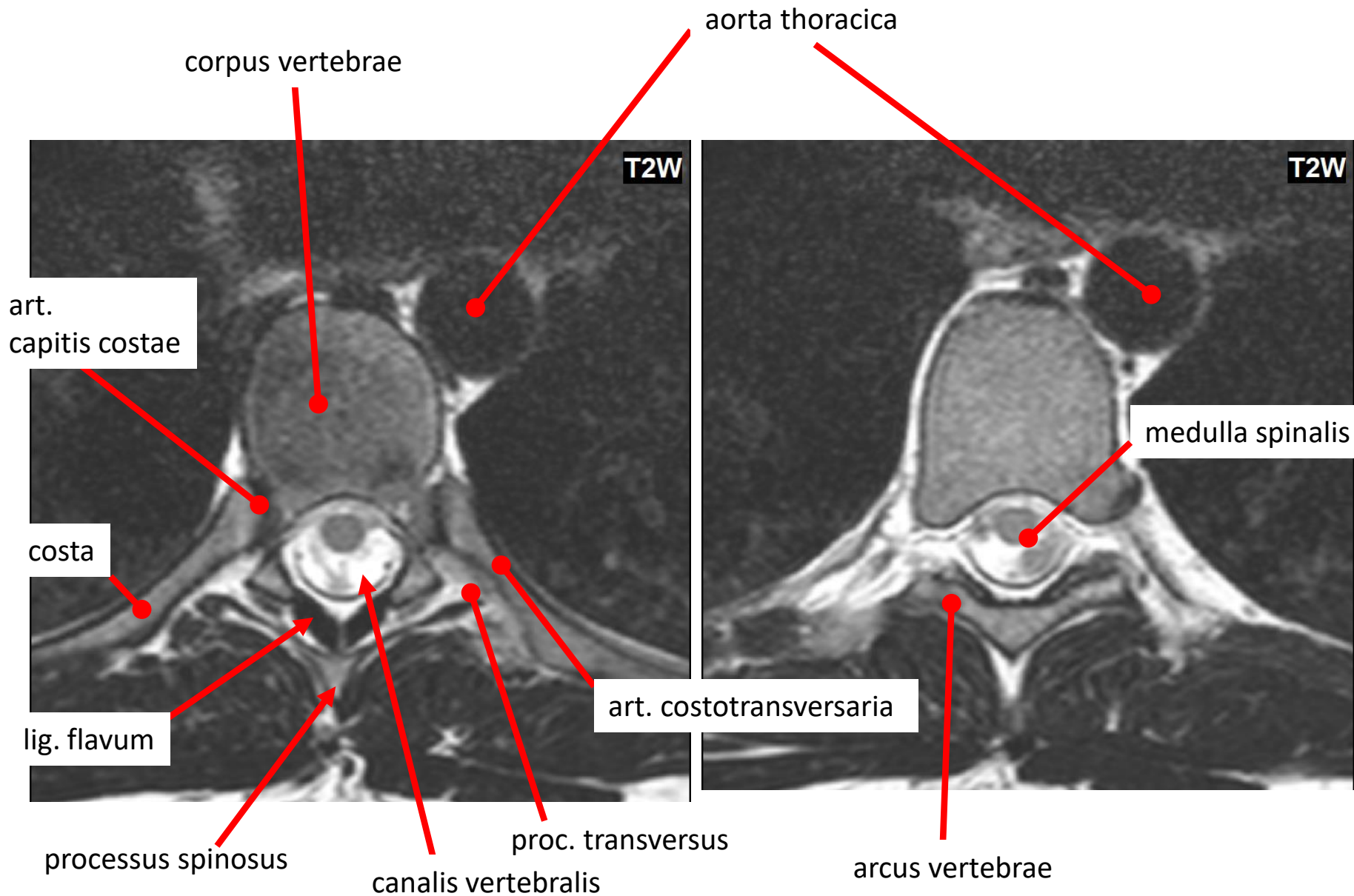

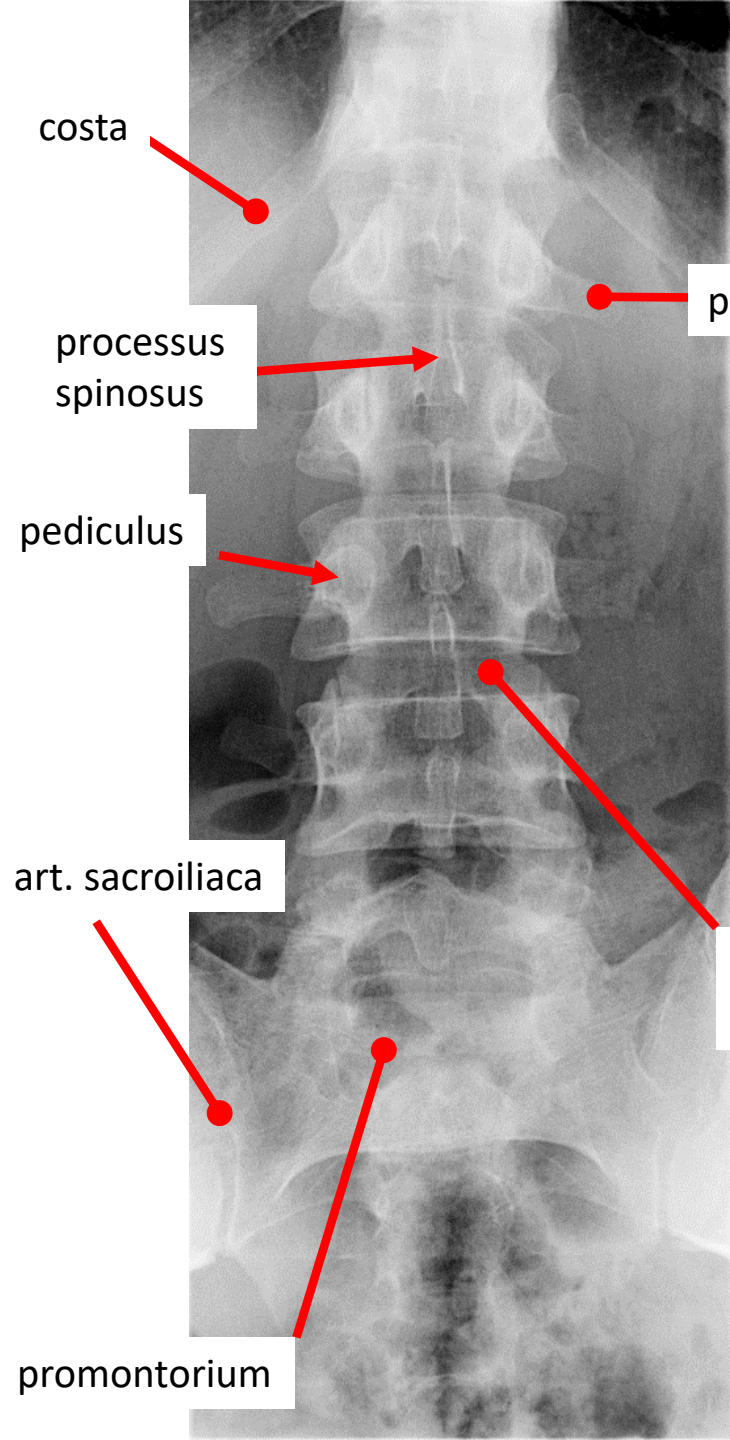

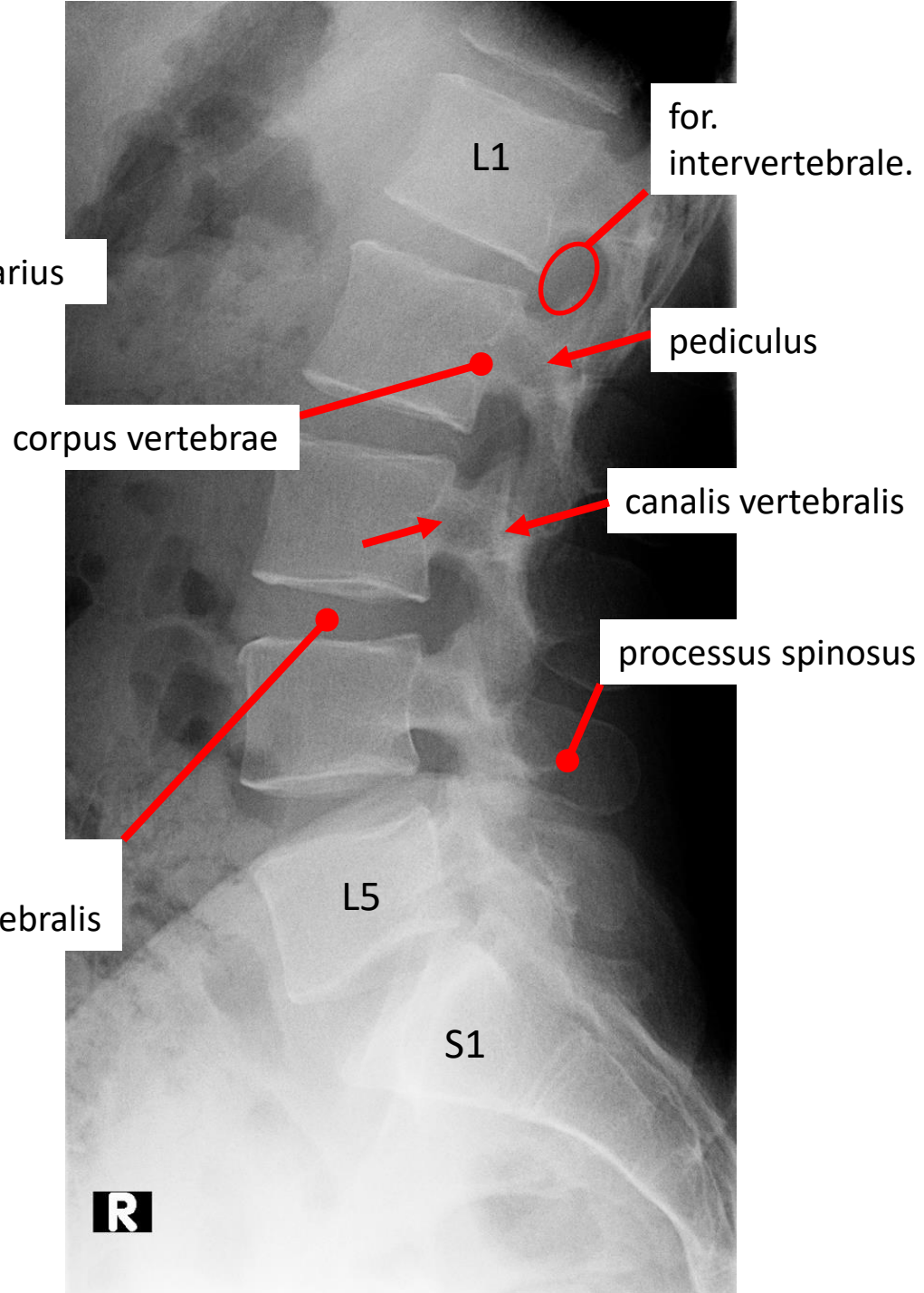

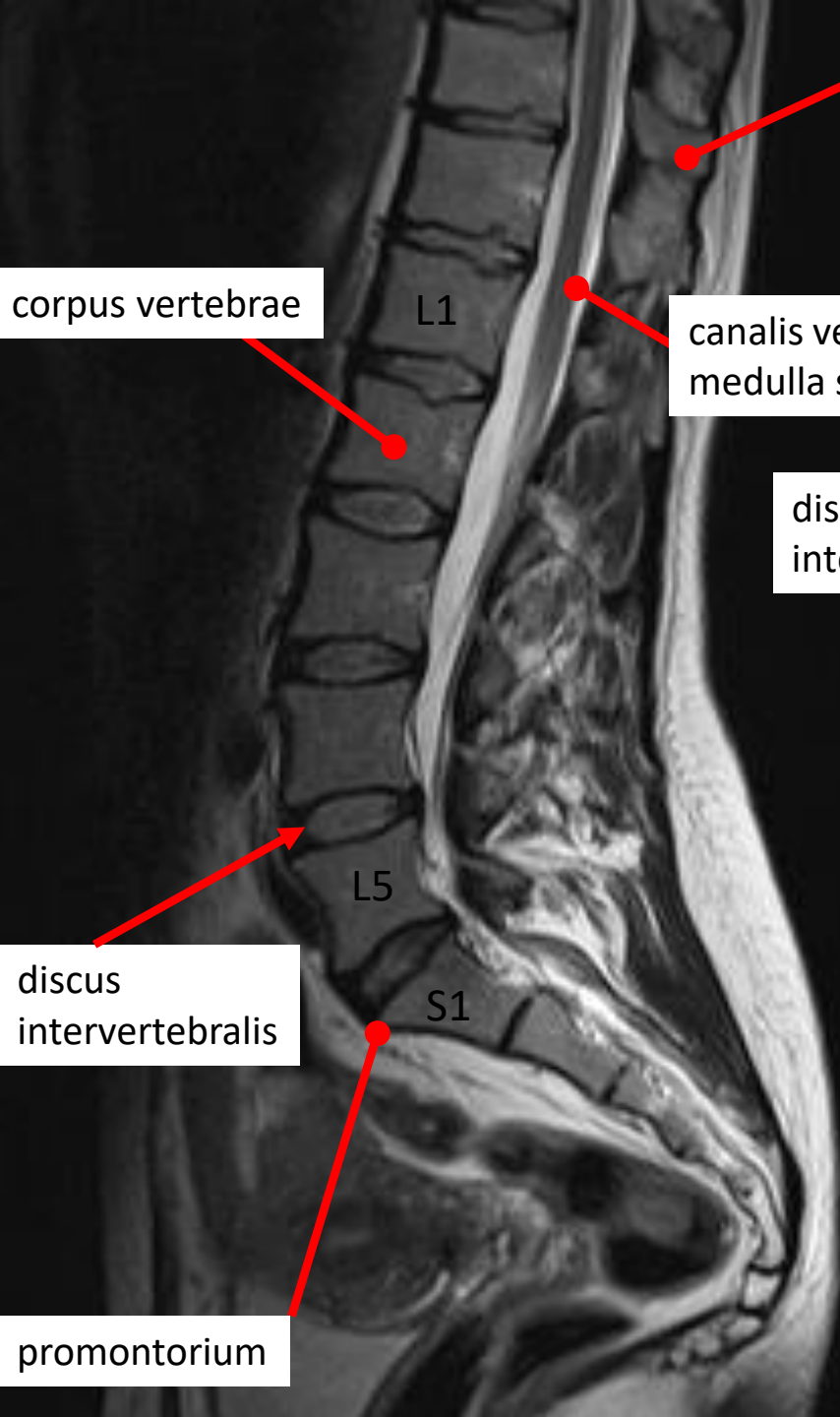

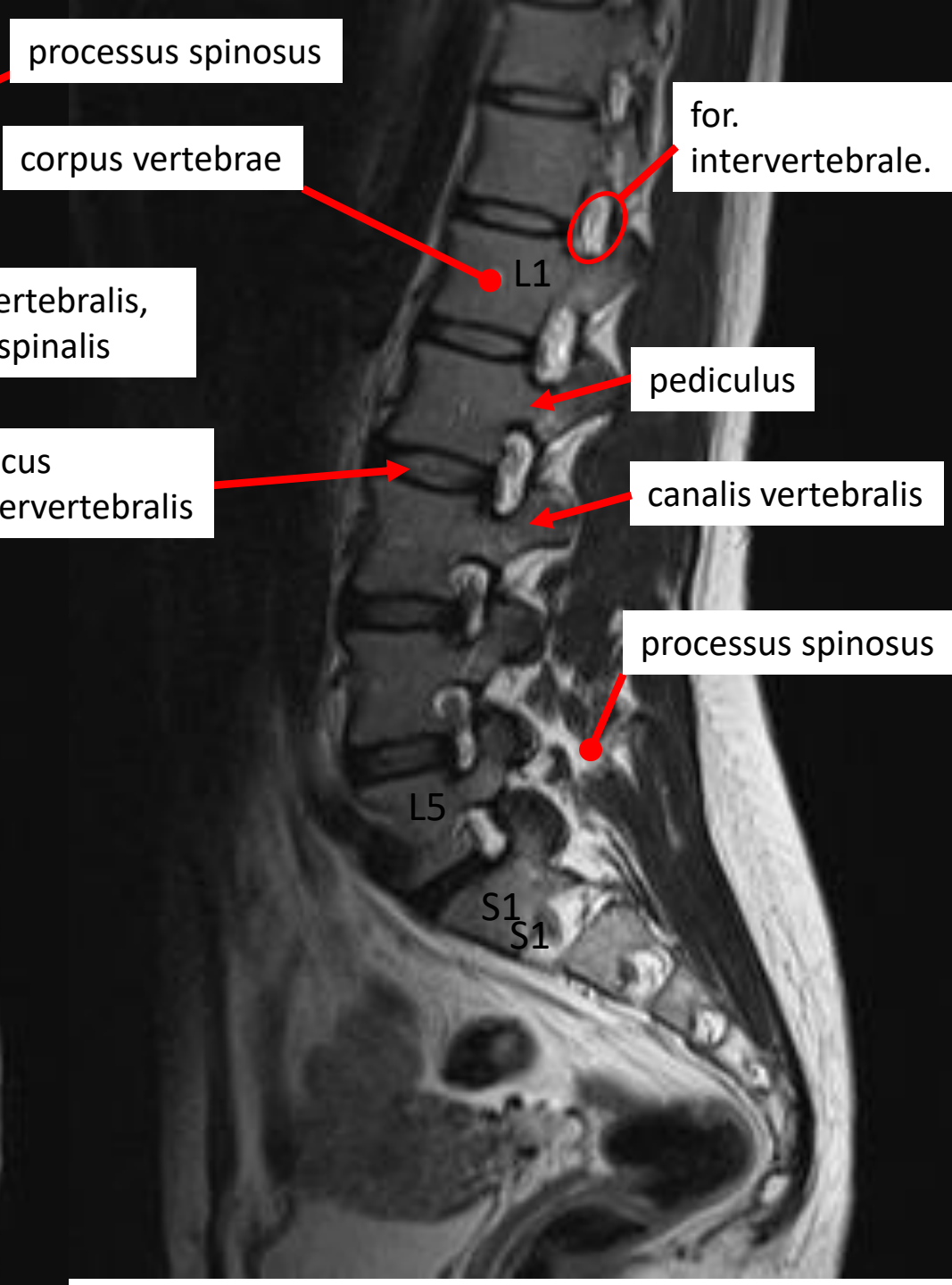

Canalis vertebralis L3

corpus vertebrae

canalis vertebralis

proc. costarius

R

m. psoas major

art. zygoapophysealis

processus spinosus





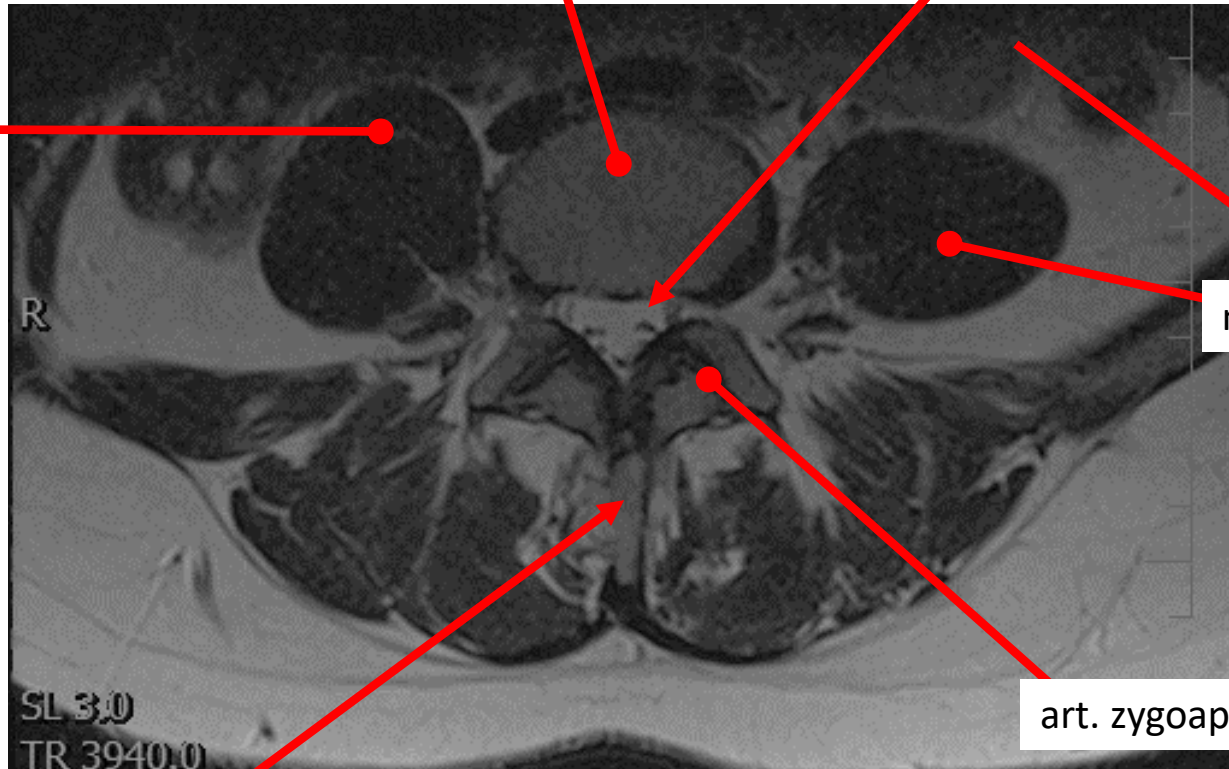

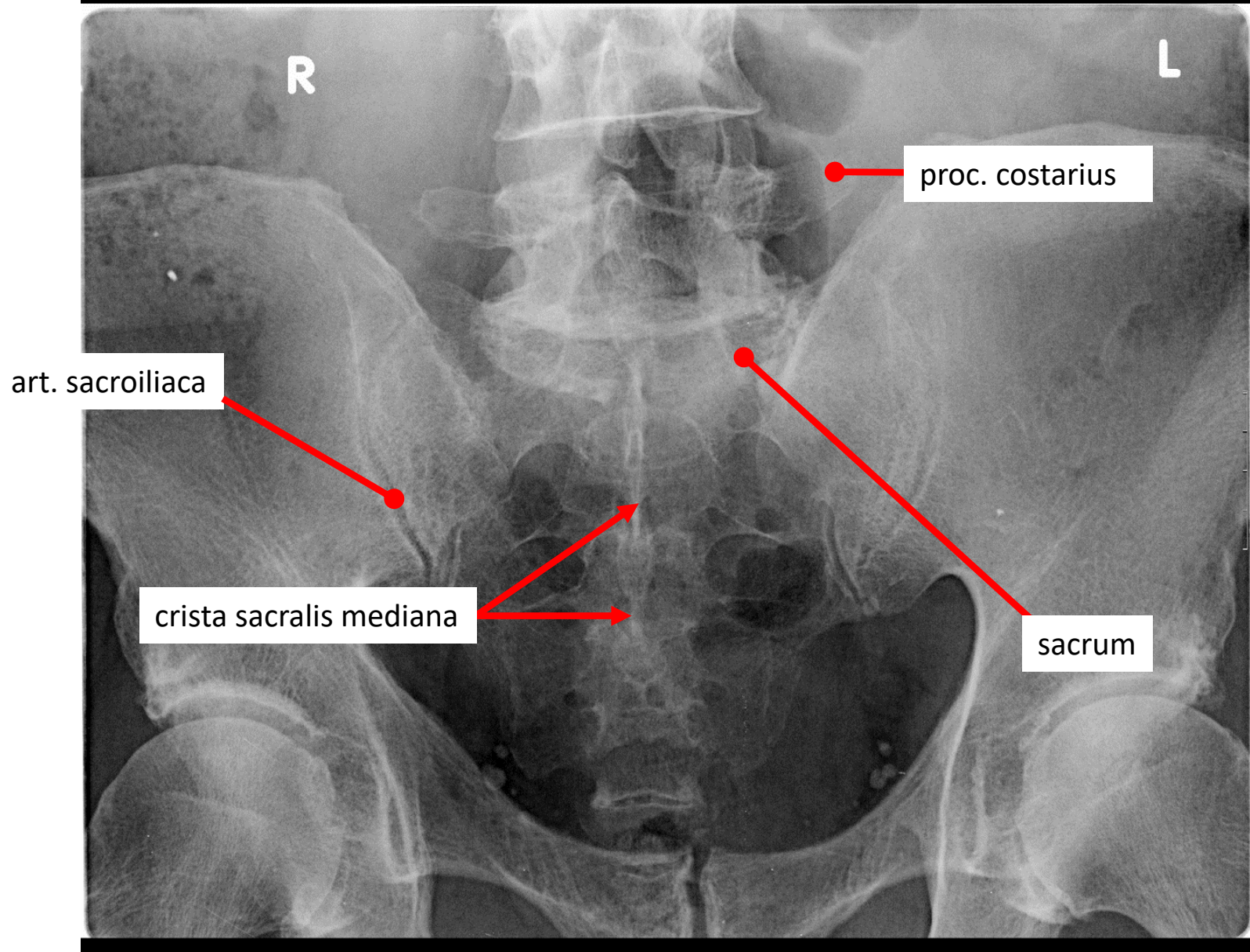

Canalis sacralis S1

