Ondřej Naňka
Institute of Anatomy



ZOBRAZENÍ TEPEŇ IMAGING OF ARTERIES

MRI angiography, lateral view

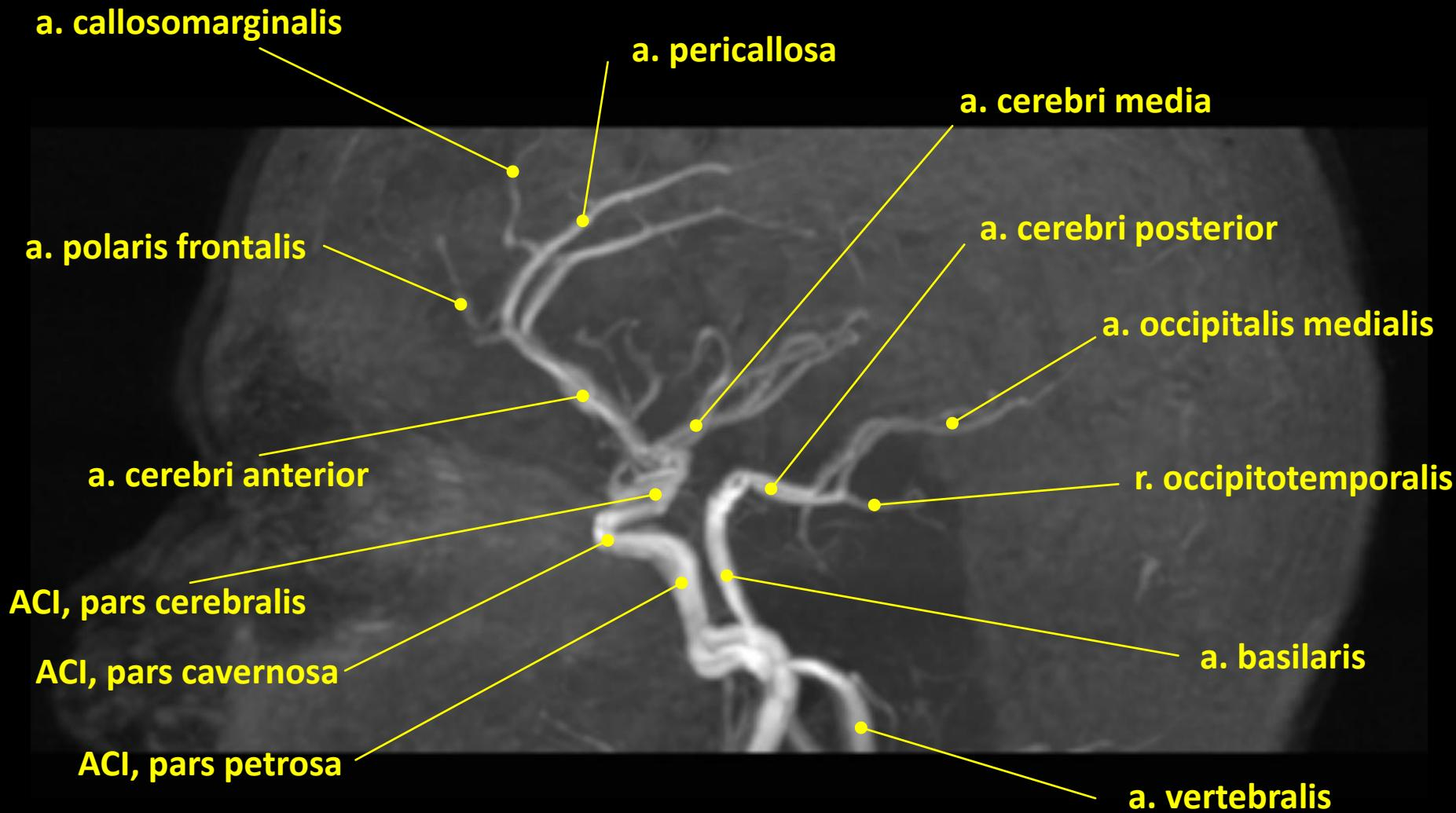

ACI – a. carotis interna

MRI angiography, lateral view

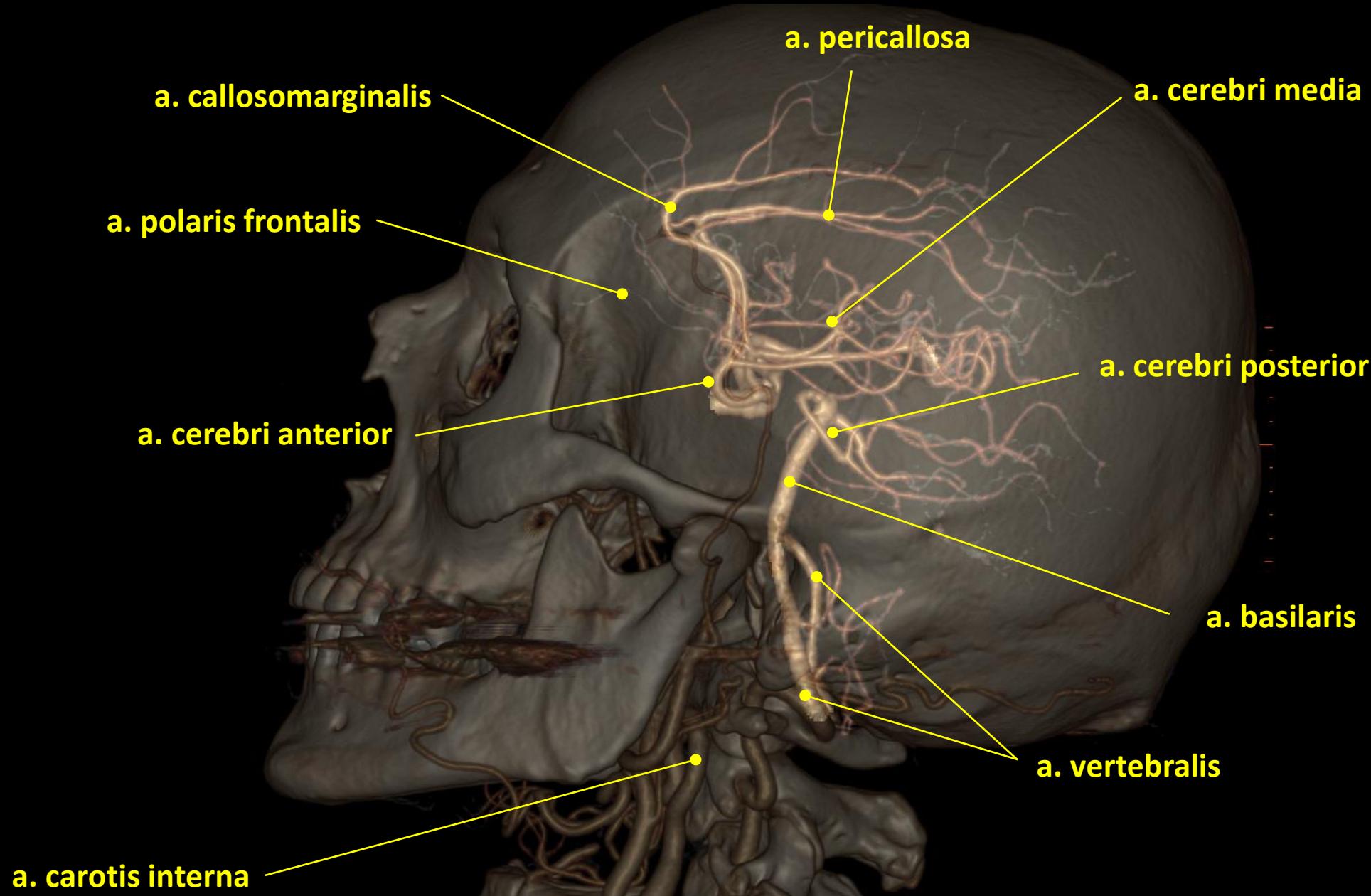

MRI angiography, frontal view

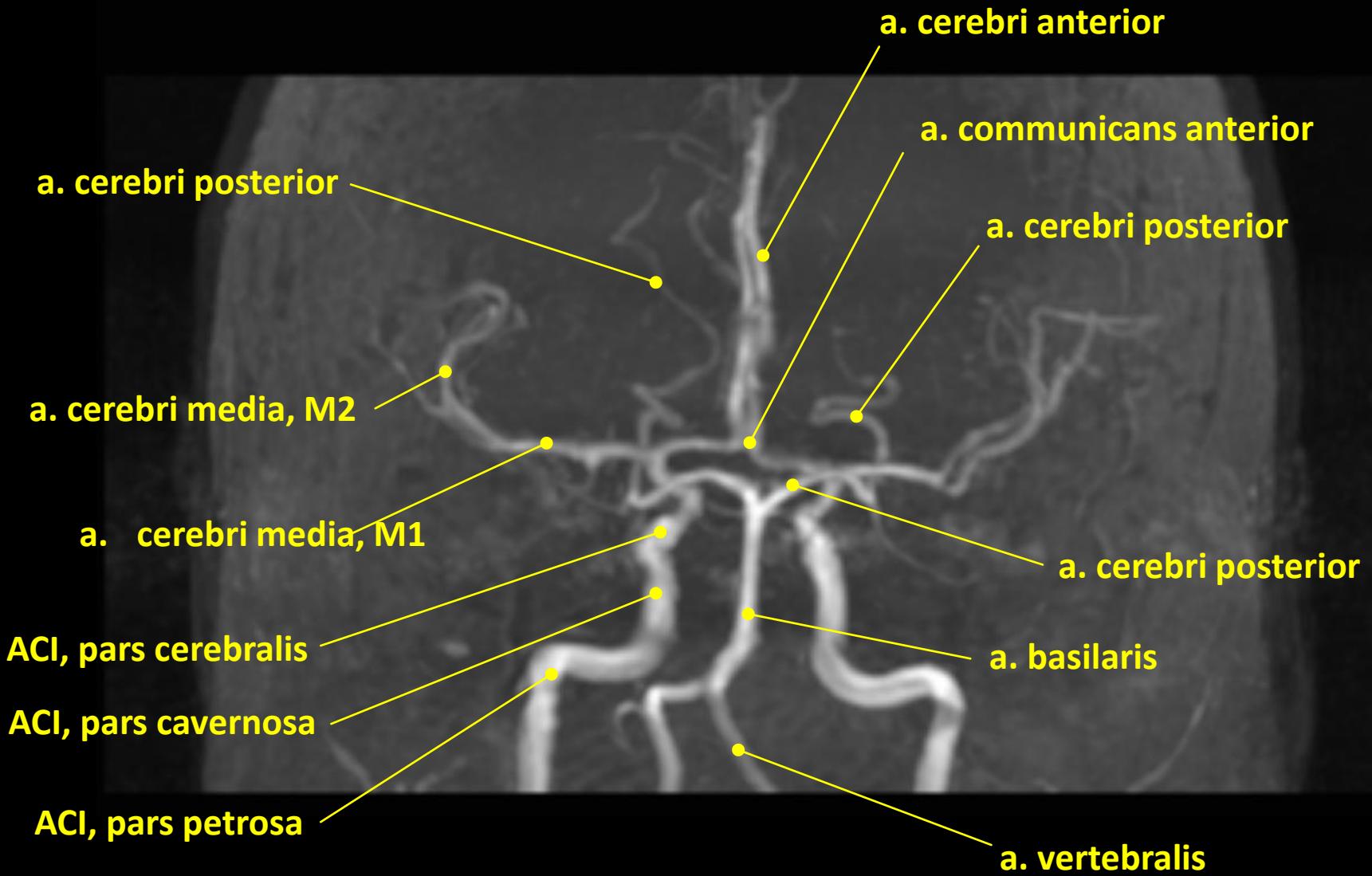

ACI – a. carotis interna

MRI angiography, frontal view



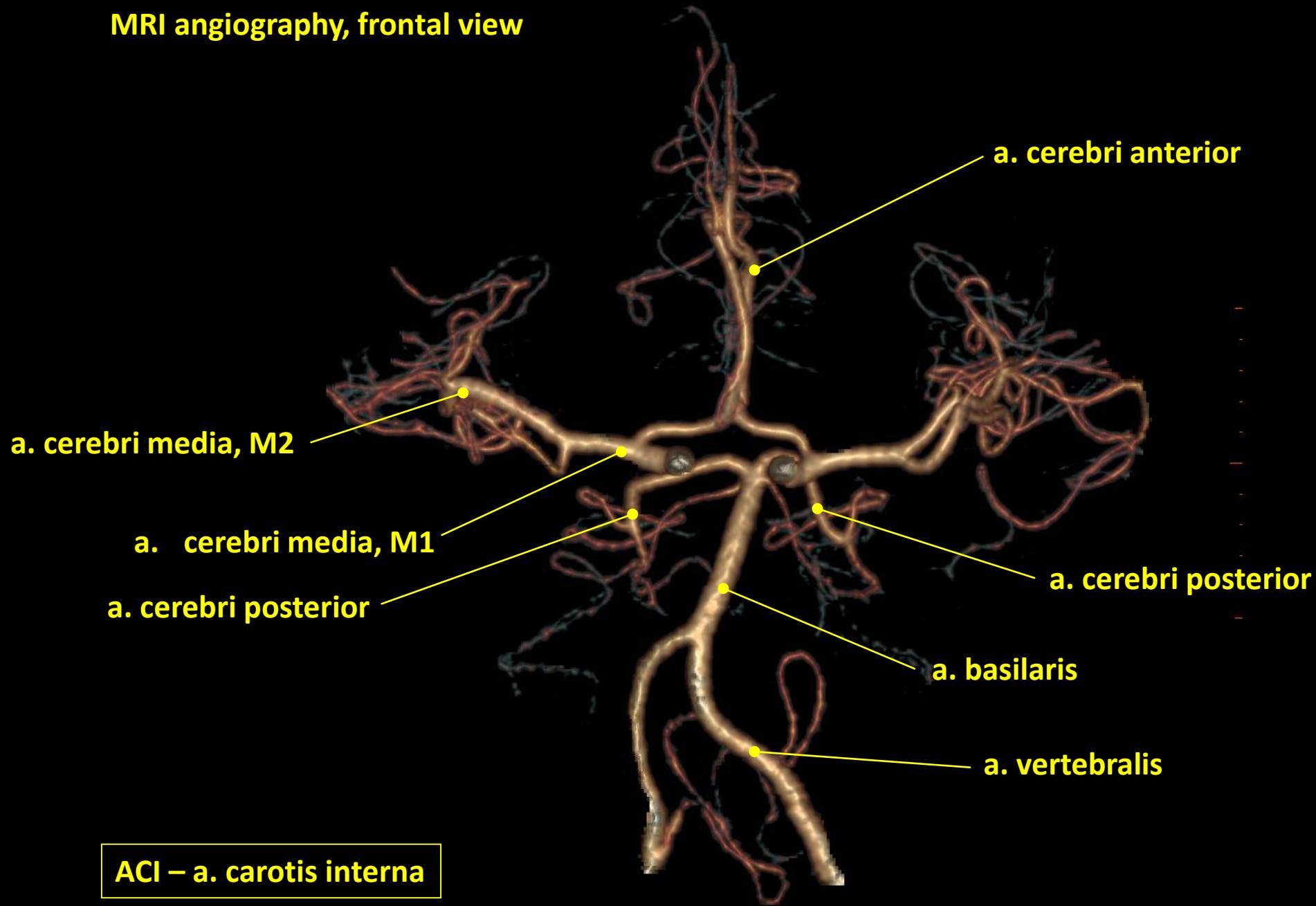

MRI angiography, superior view



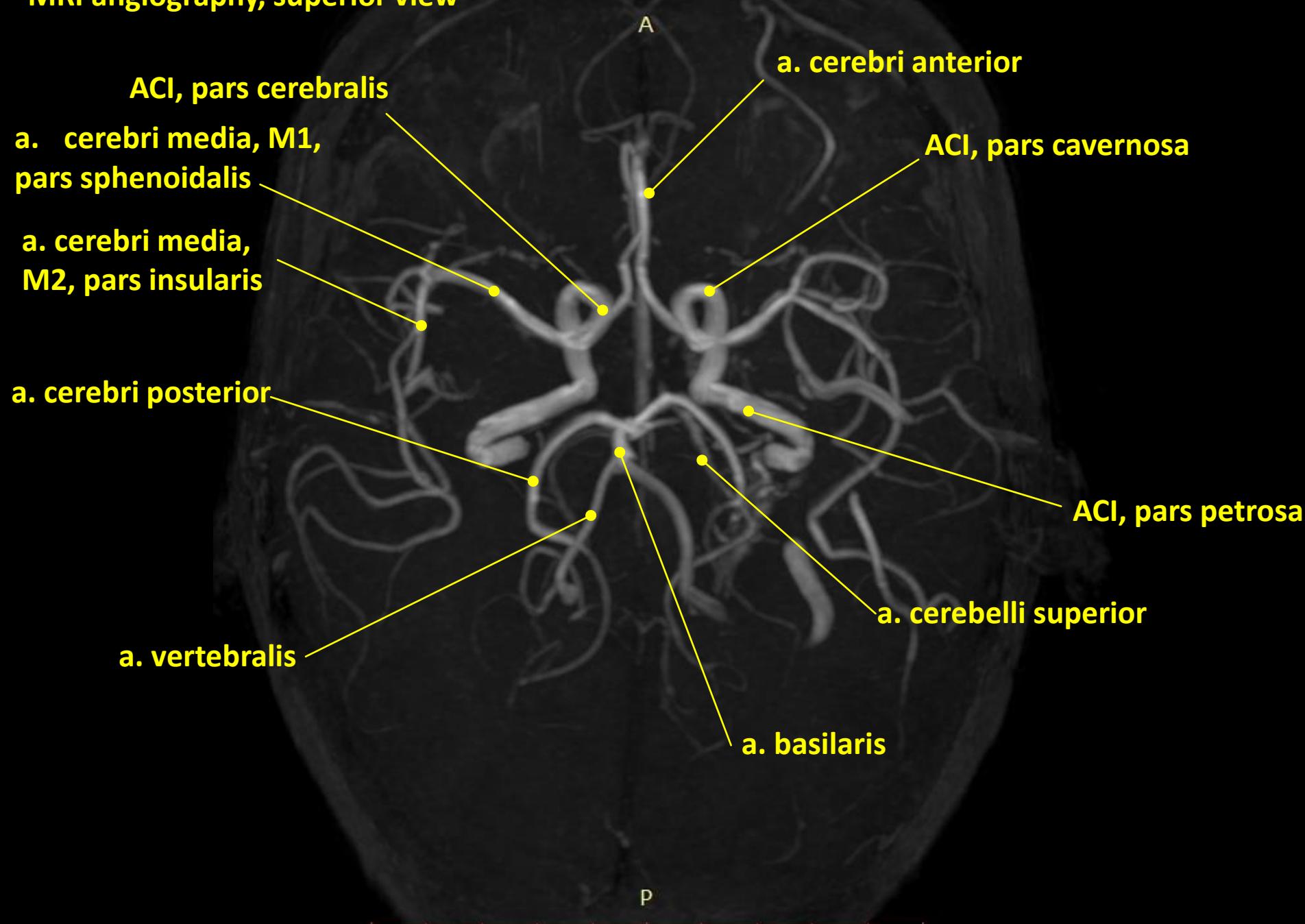

MRI angiography, superior view

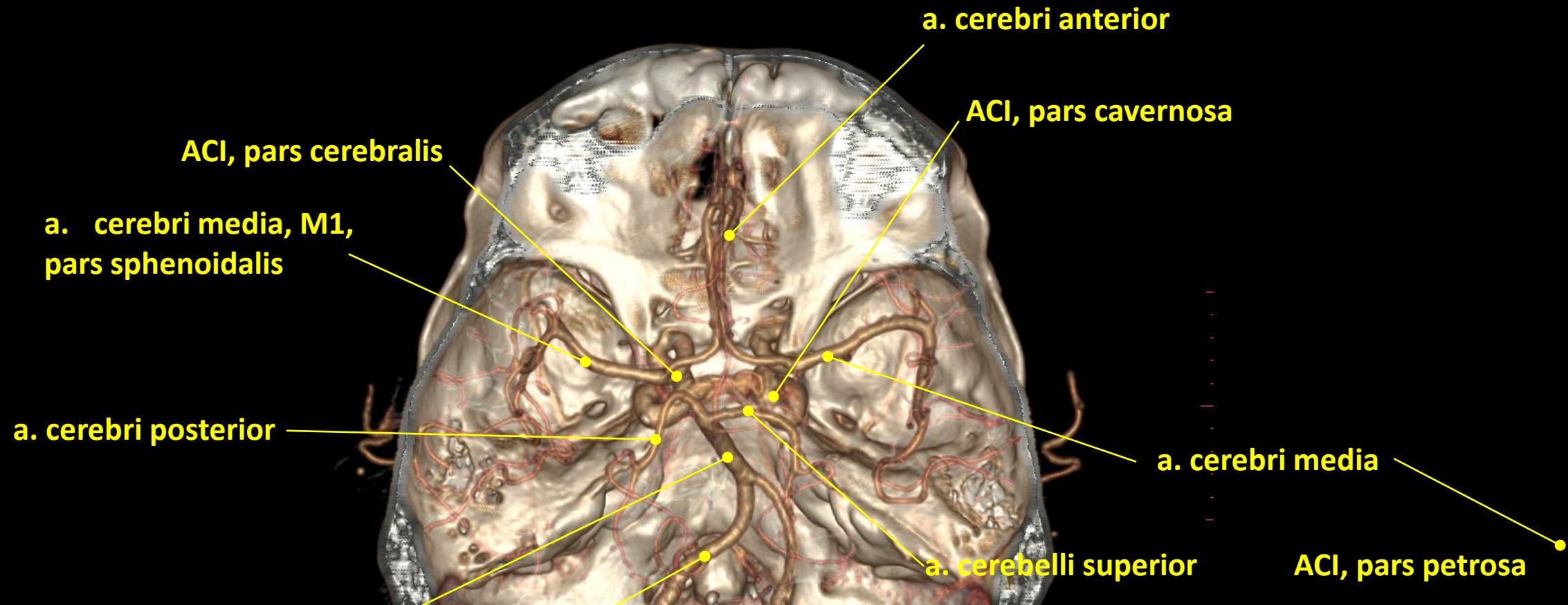

Digital subtraction angiography
Brachiocephalic vein, anterior view,



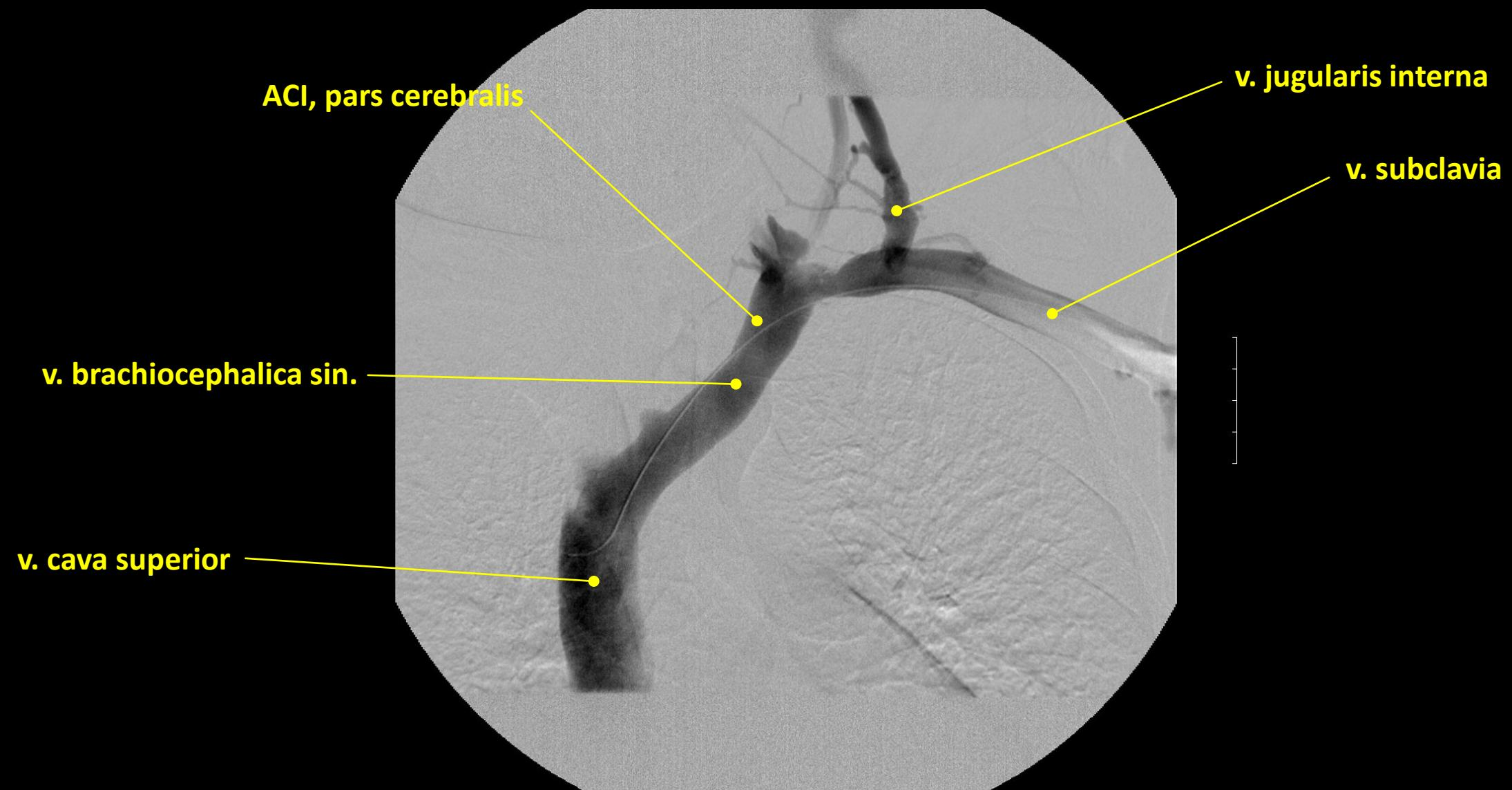

Digital subtraction angiography

Axillary artery, anterior view,



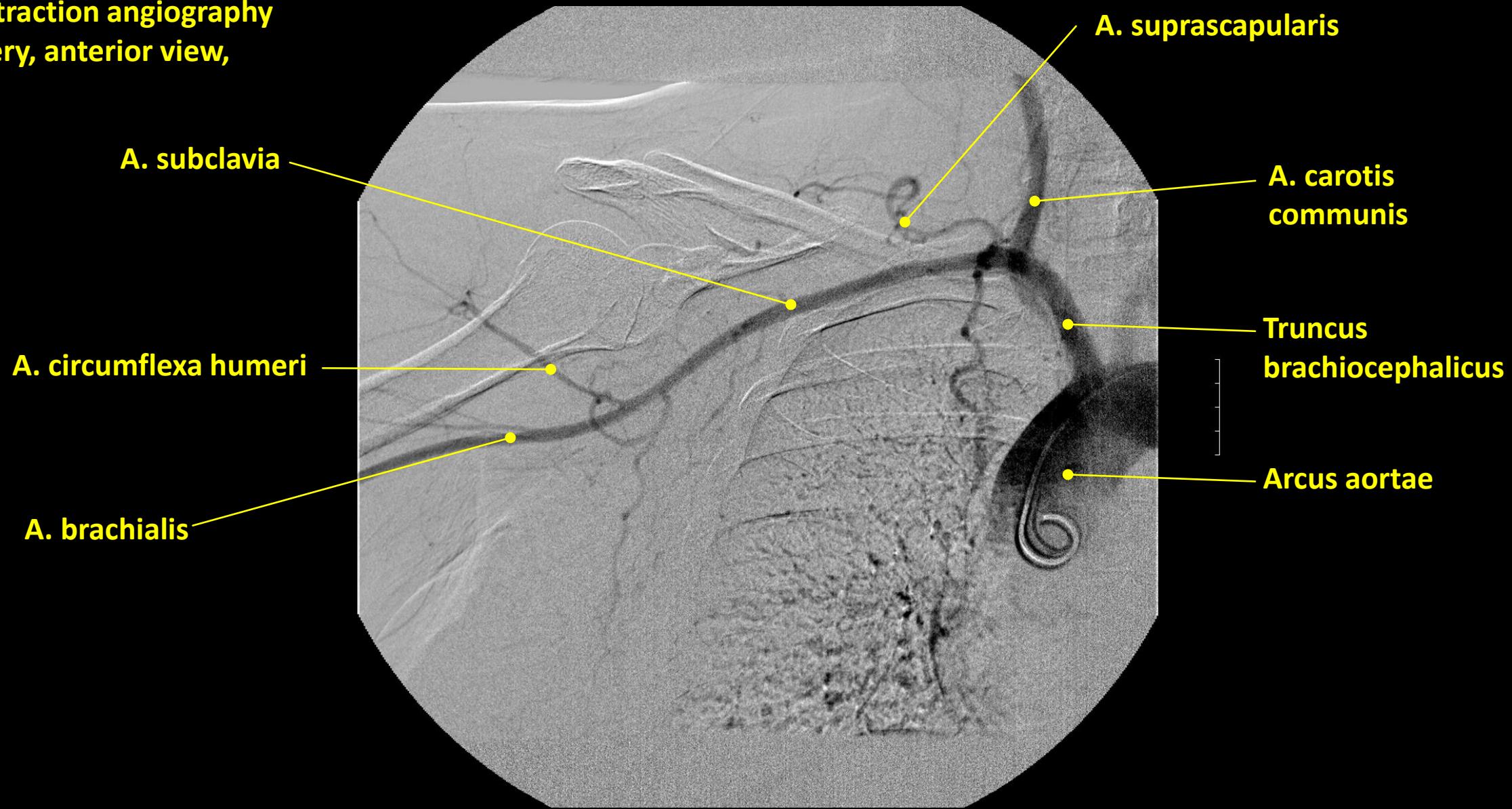

Digital subtraction angiography

Arteries of arm and forearm



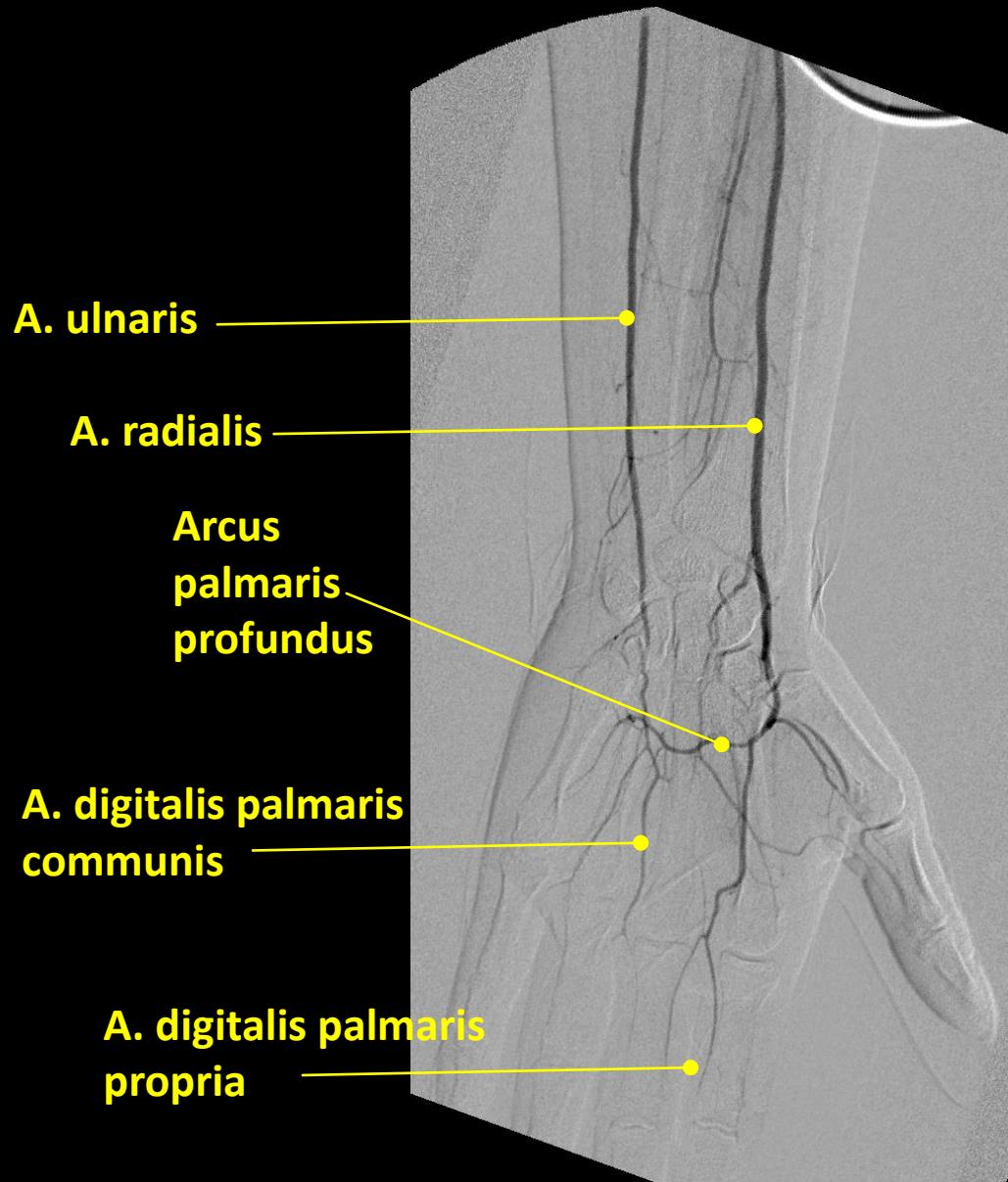

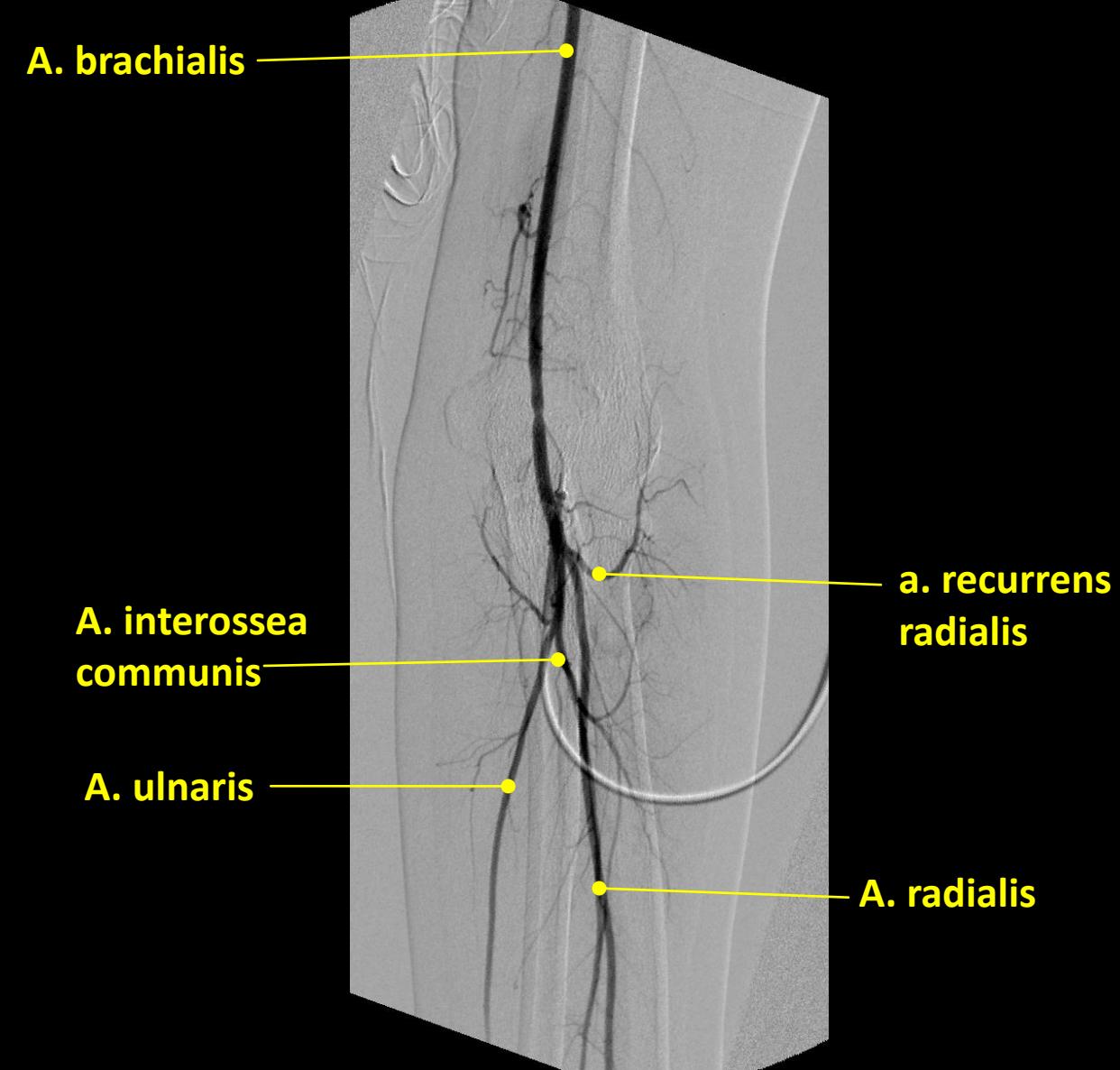

3D CT reconstruction - CT angiography

Anterior view

A. circumflexa
femoris lateralis

A. profunda femoris

A. femoralis

A. Iliaca communis

A. Iliaca externa

Spin: 1
Tilt: 2

A. tibialis anterior

A



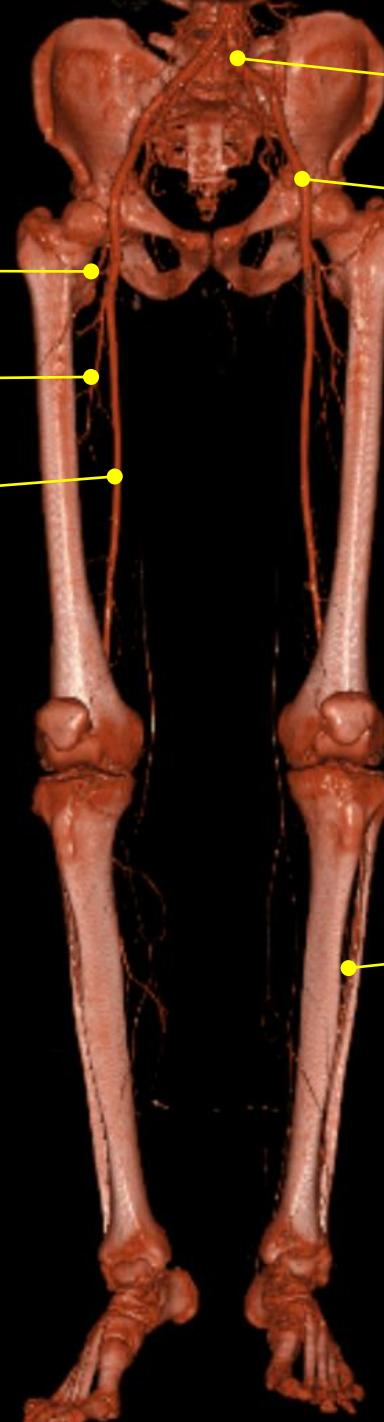

3D CT reconstruction - CT angiography

Posterior view



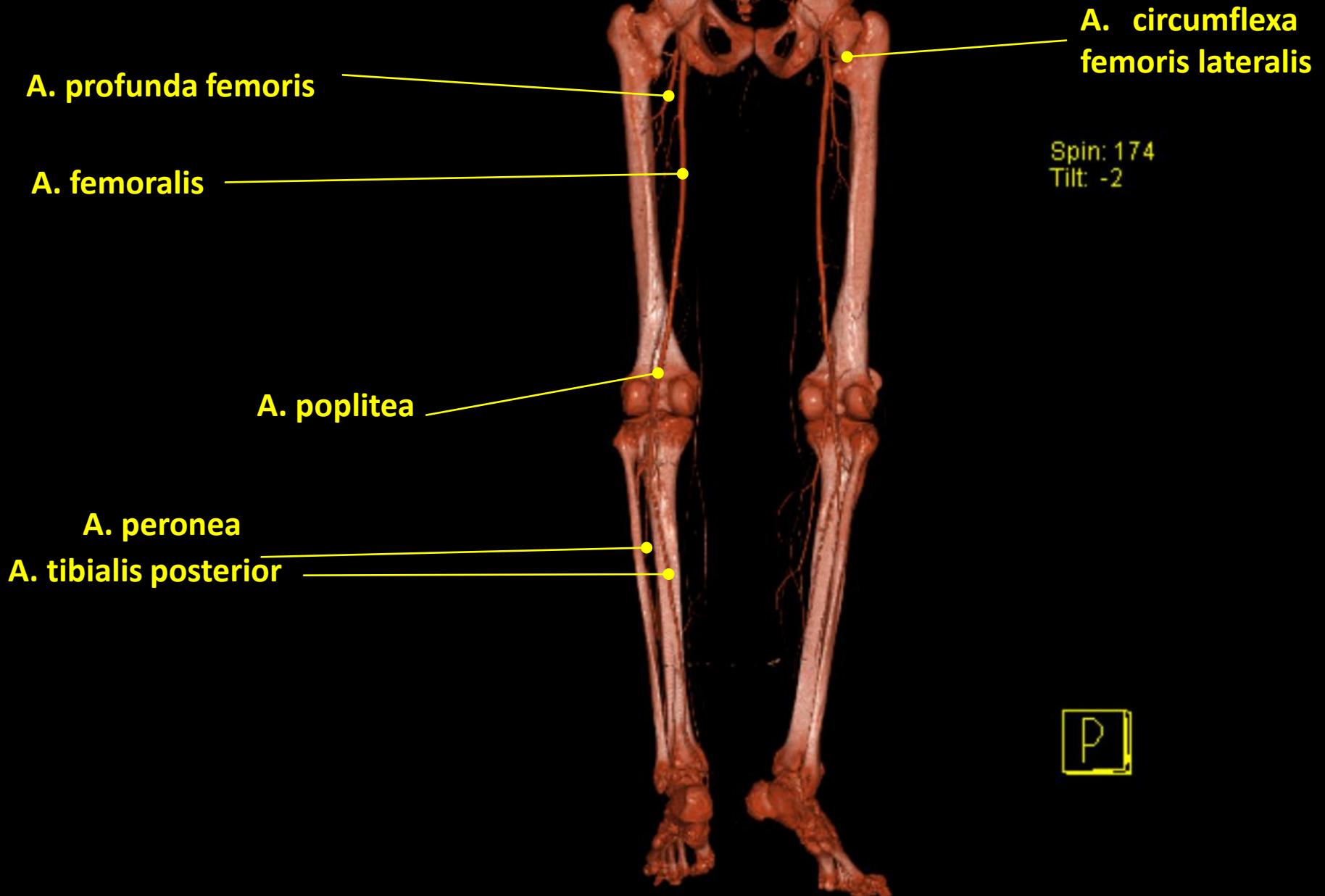

P

b



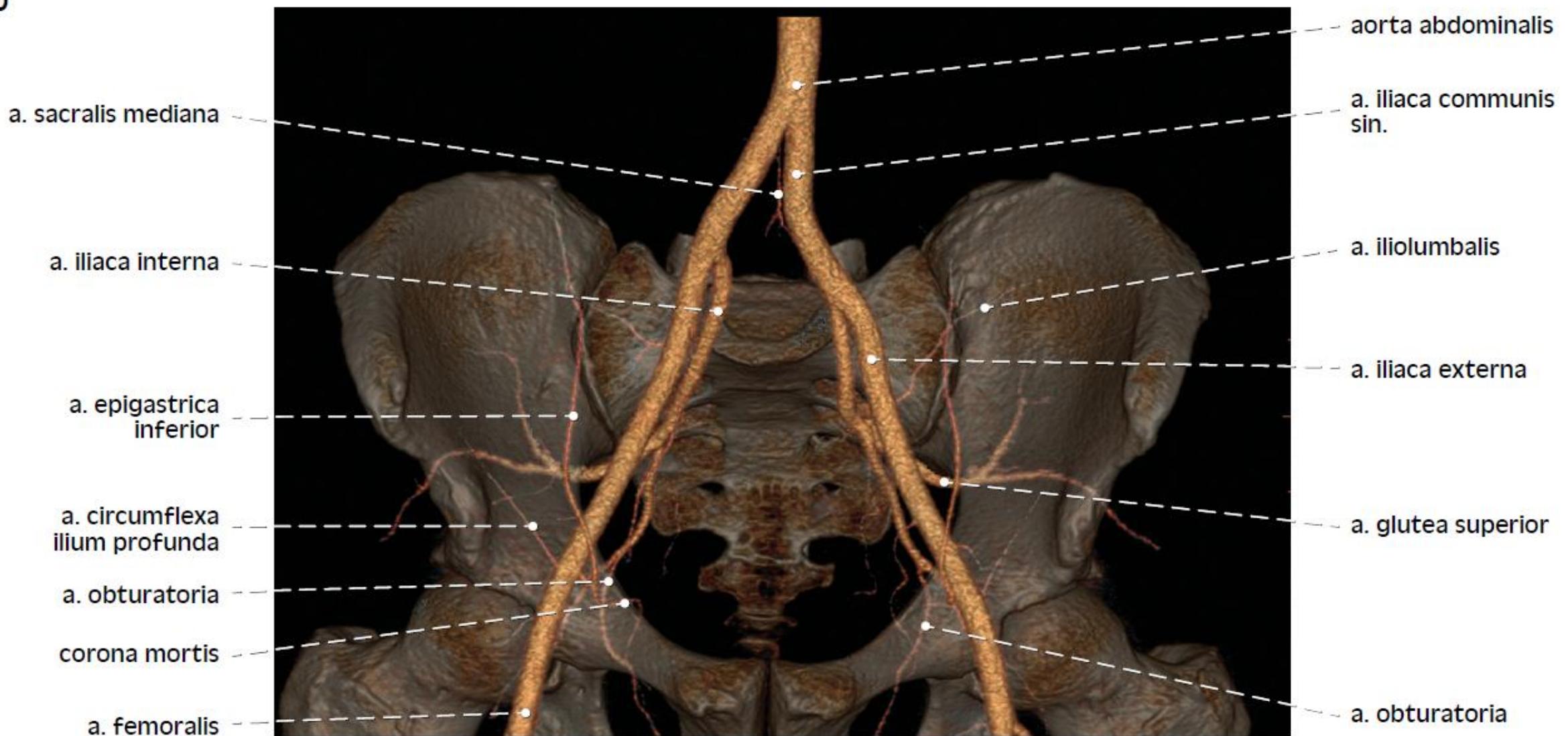

b



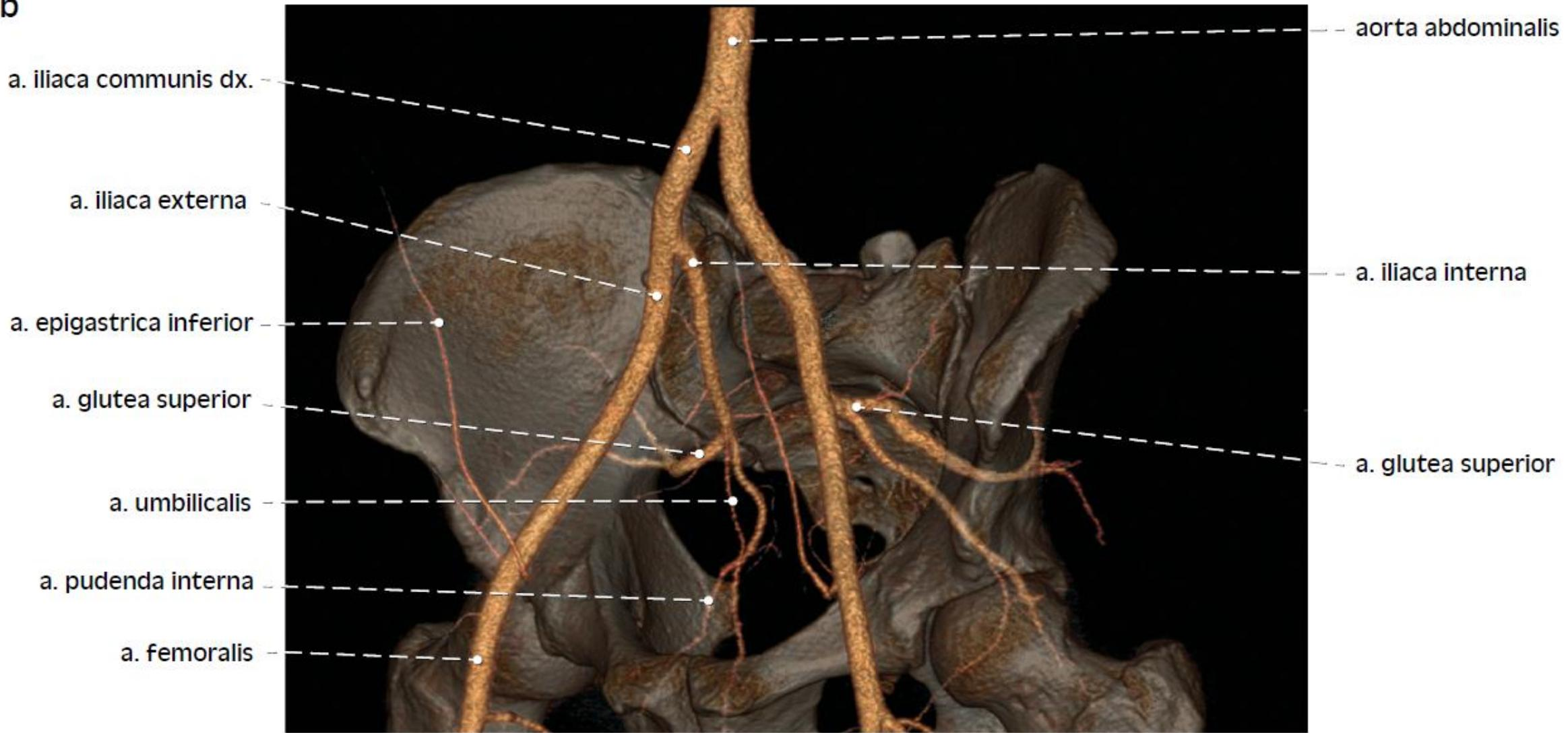

Digital subtraction angiography

Femoral artery



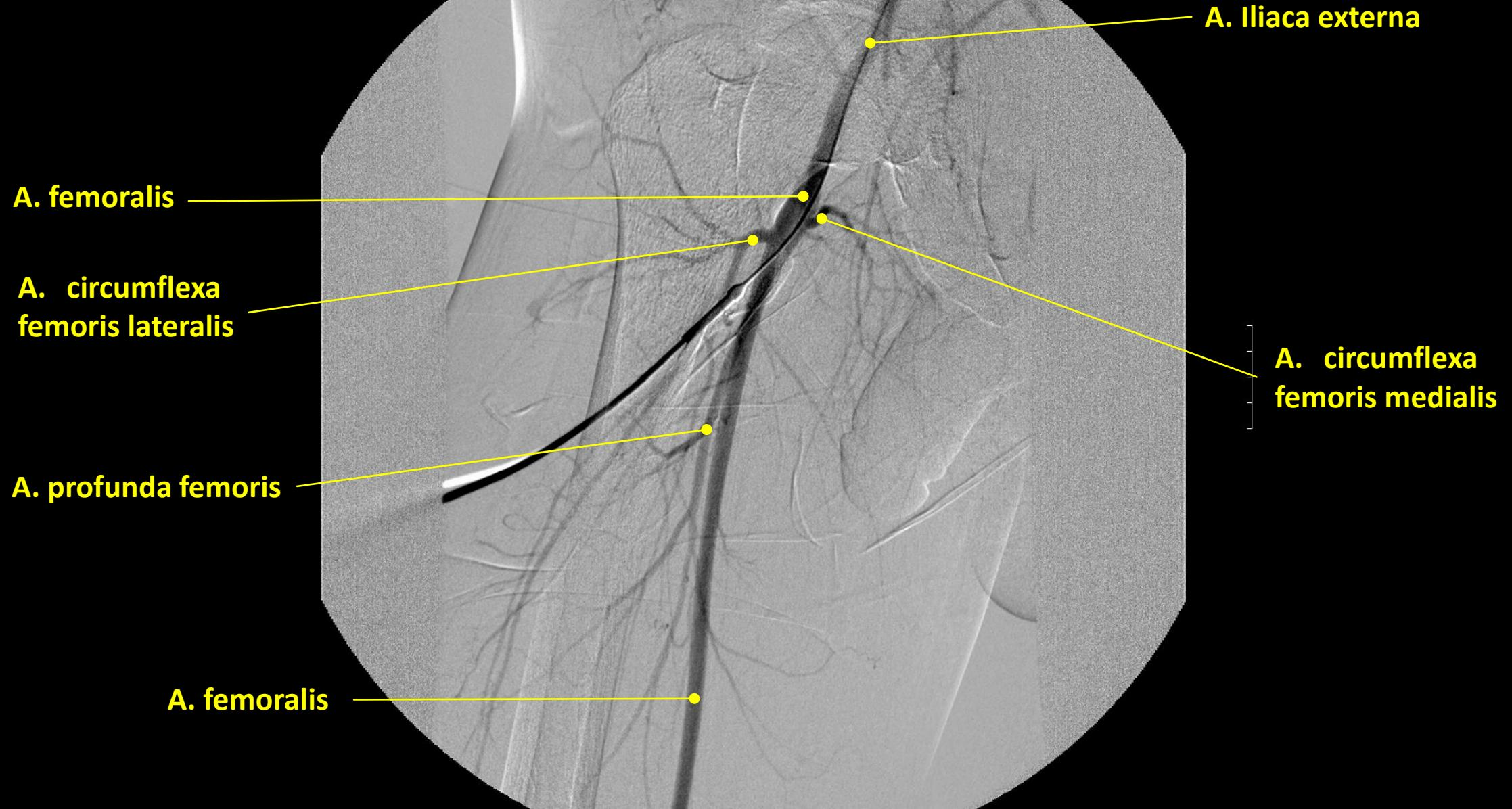

Digital subtraction angiography
Popliteal artery

