Anatomie kloubů HK



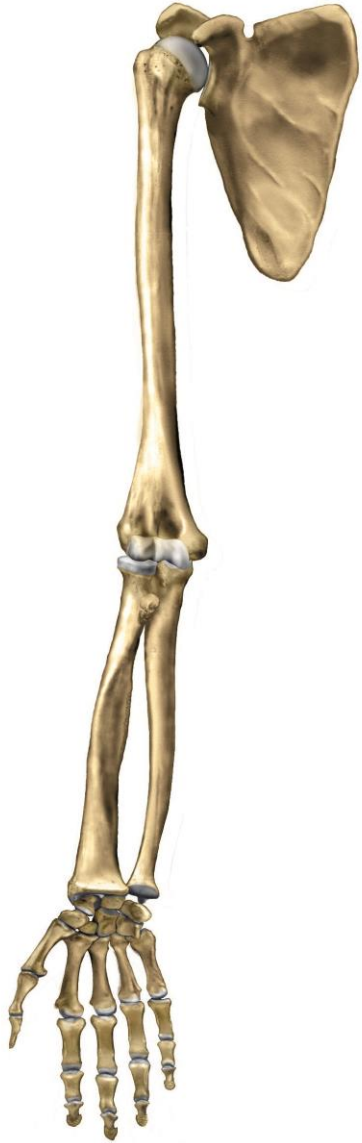

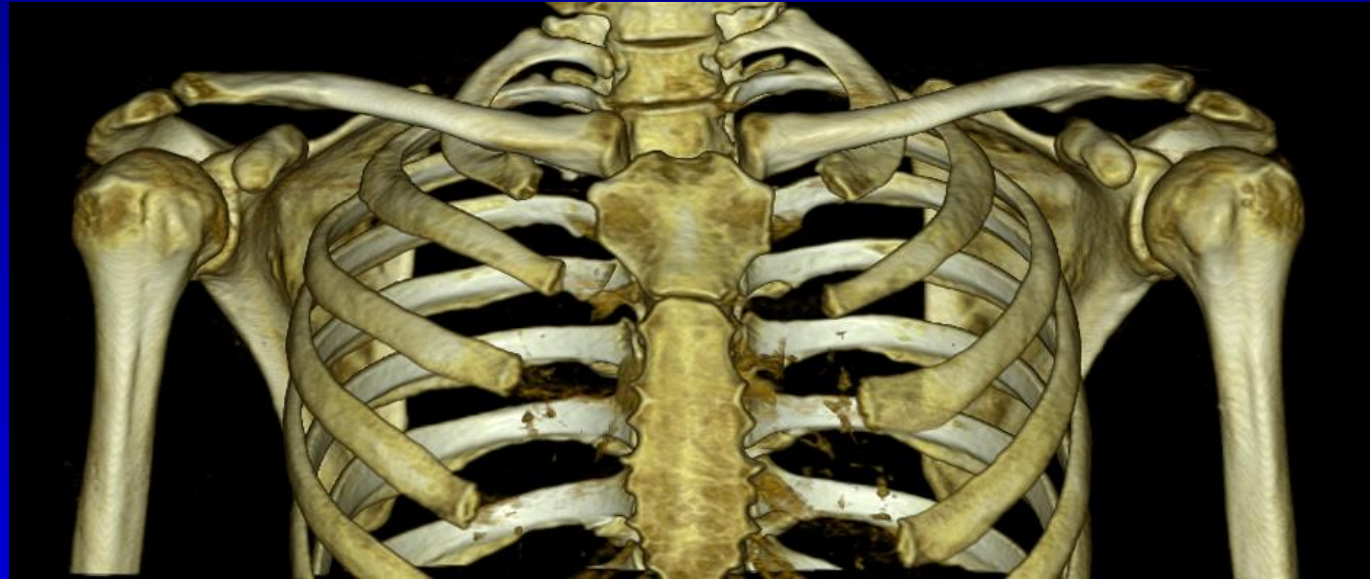

Ramenní pletenec

- Klíček
- Lopatka
- PH
- StC kloub
- AC kloub
- GH kloub
- SuA burza
- TSc junkce

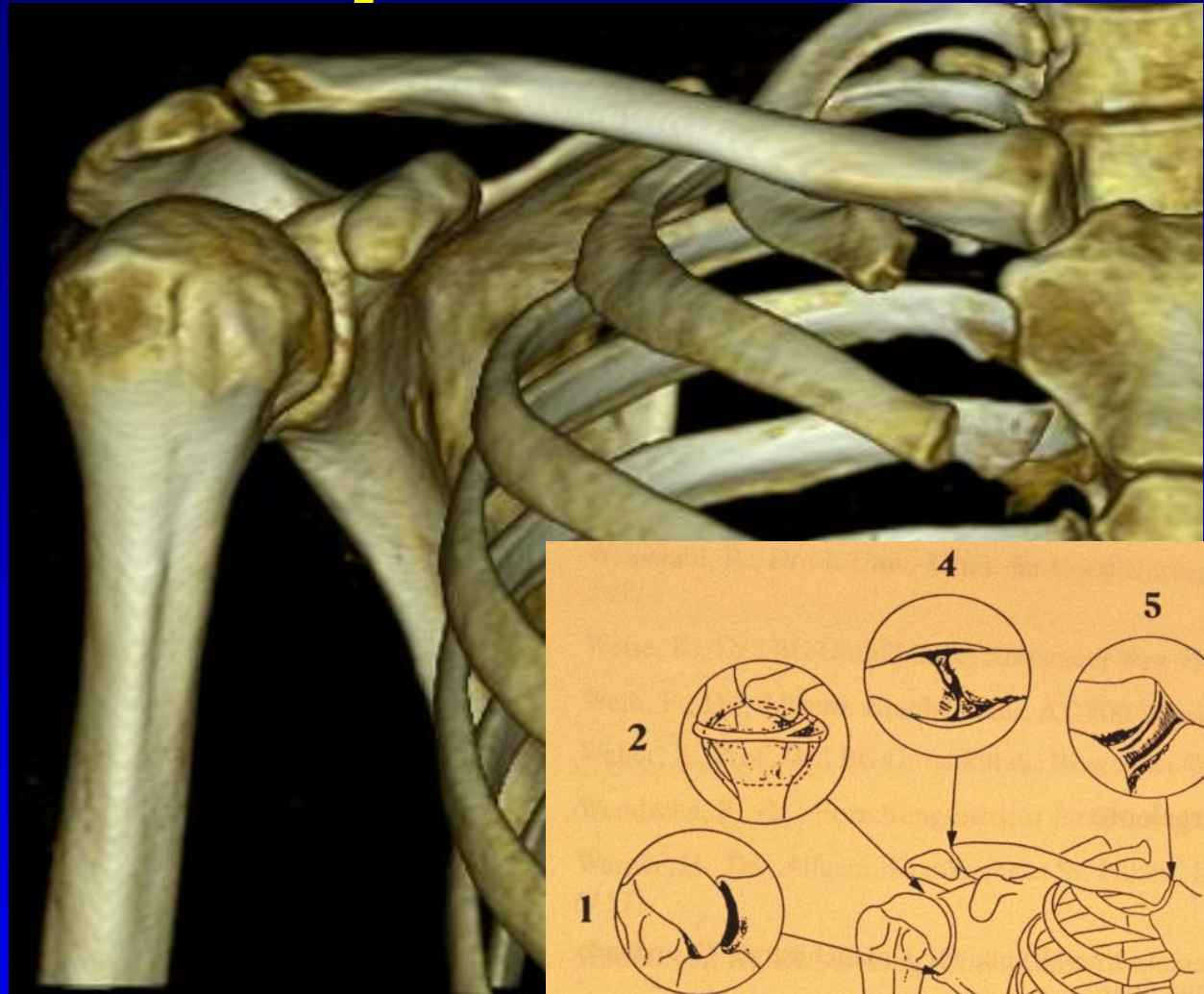

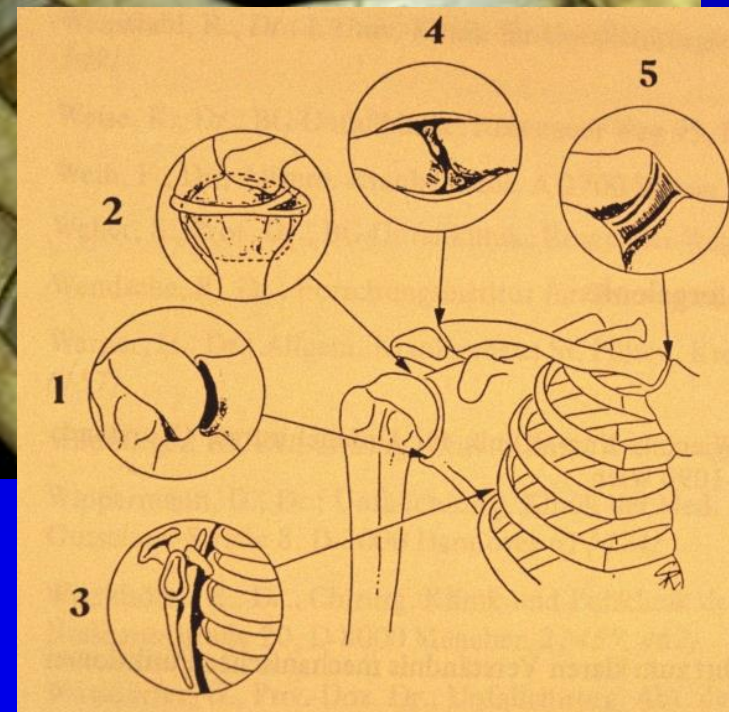

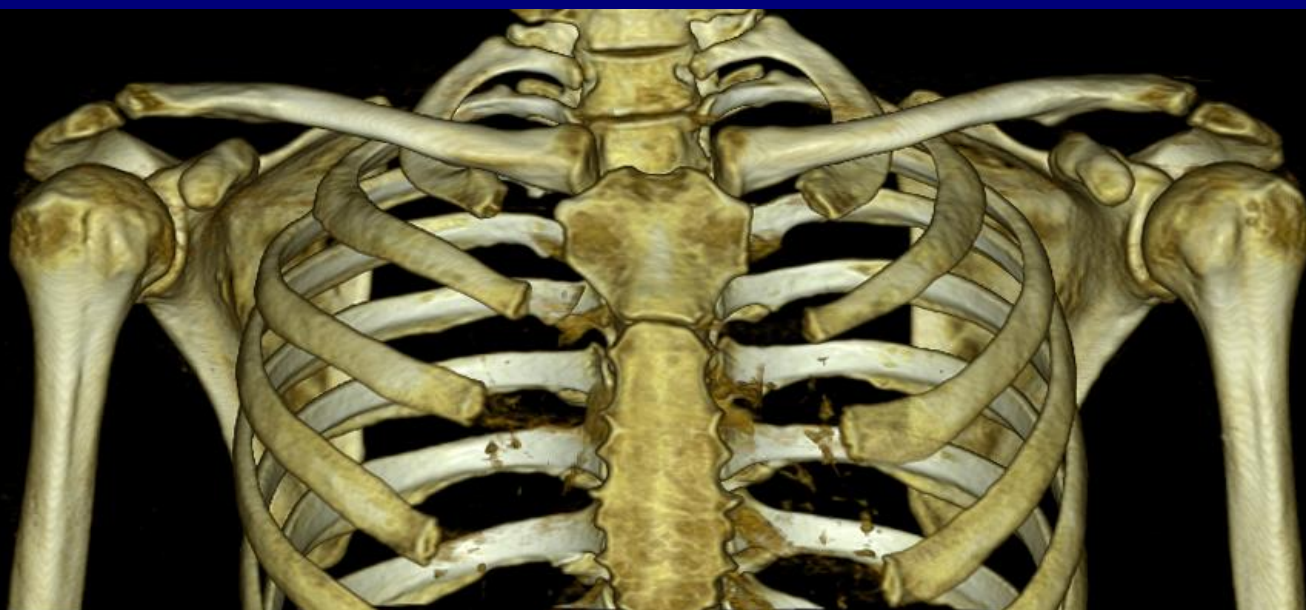

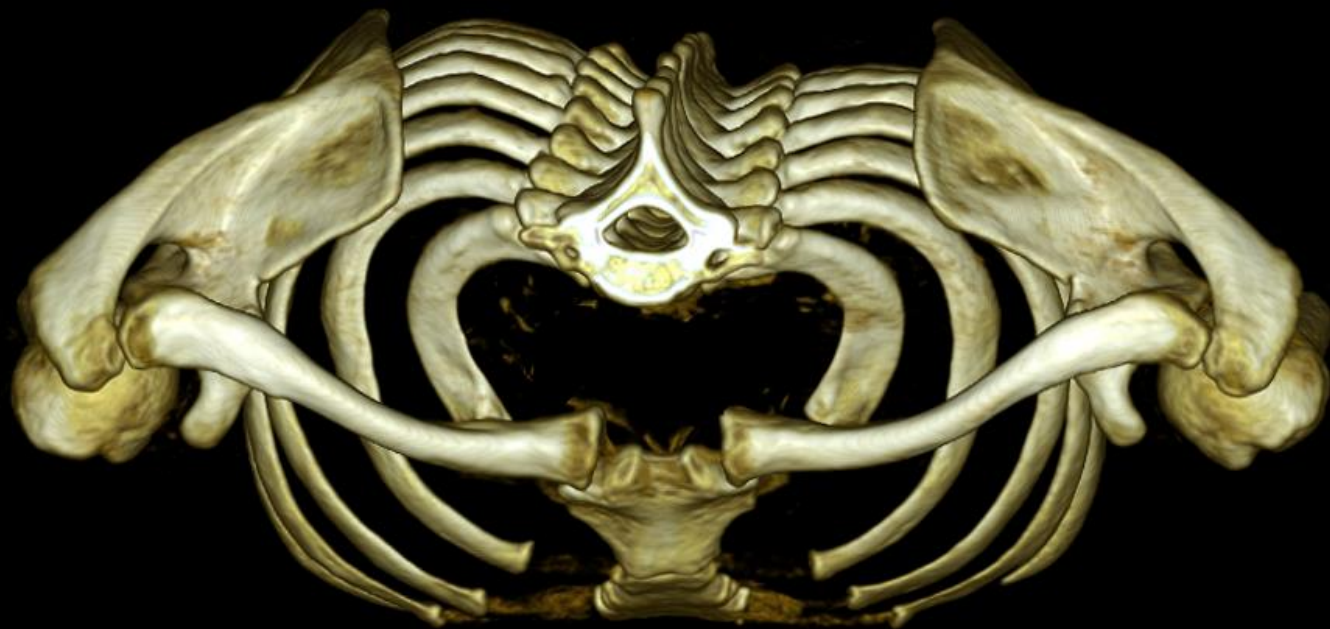

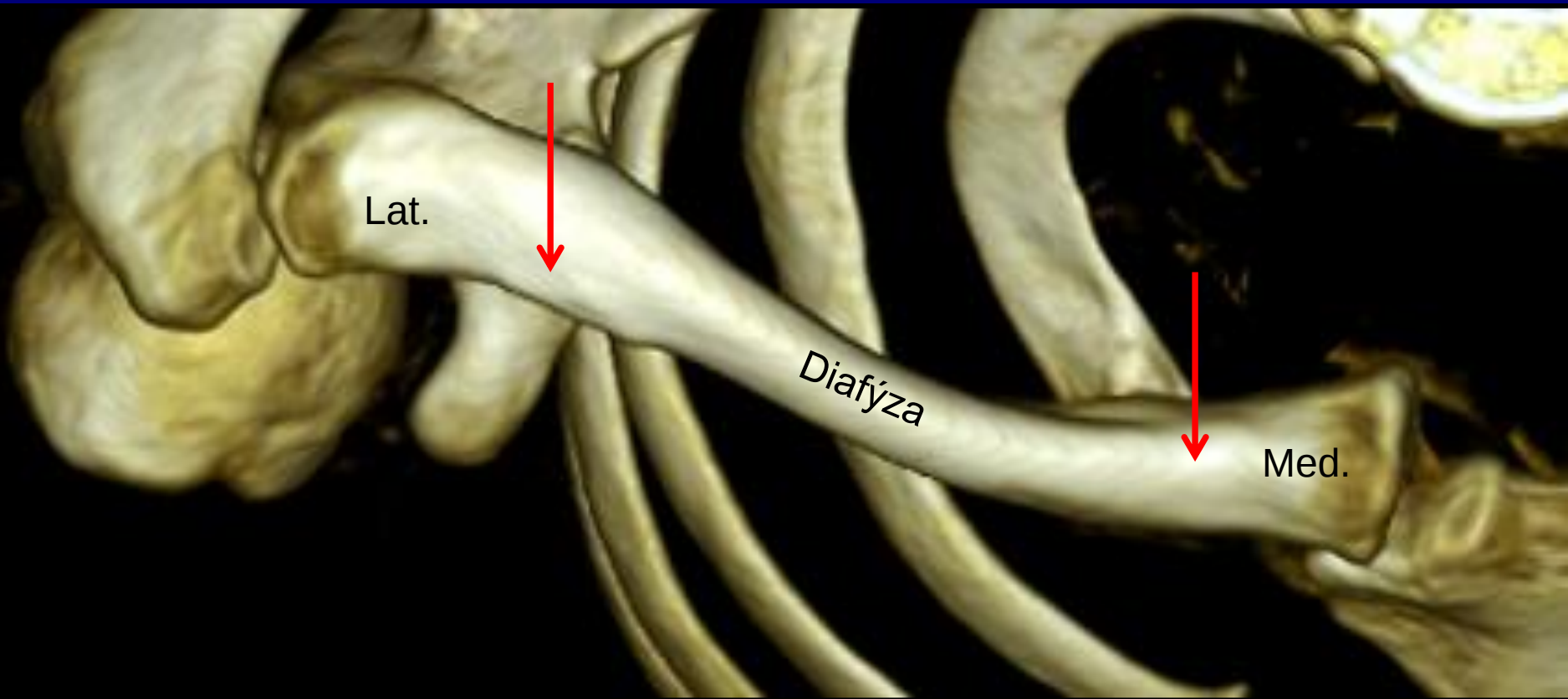

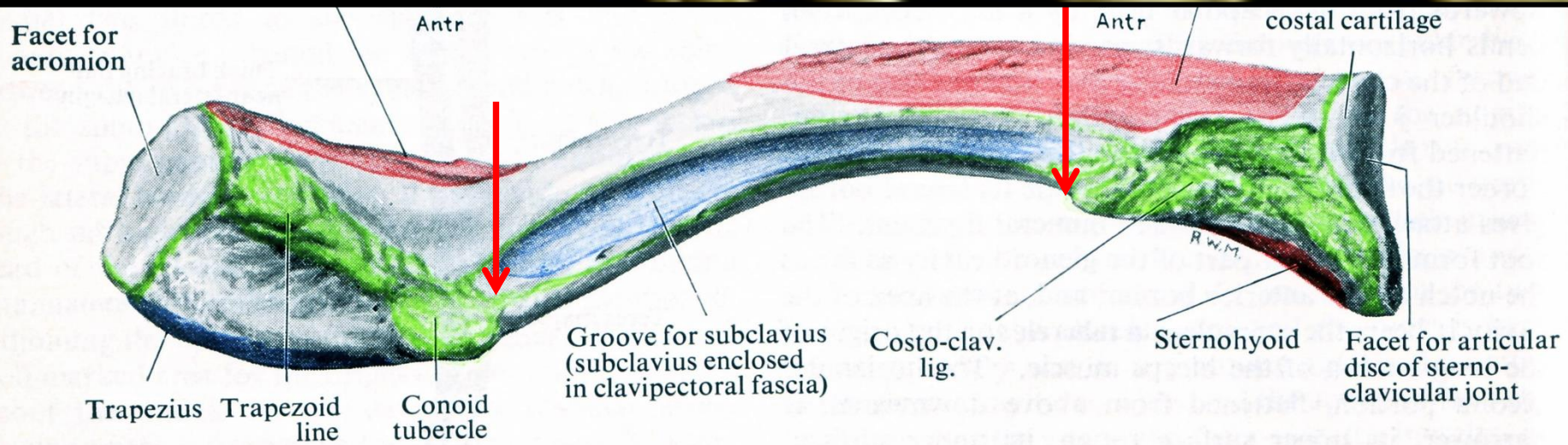

Zlomenina klíčku





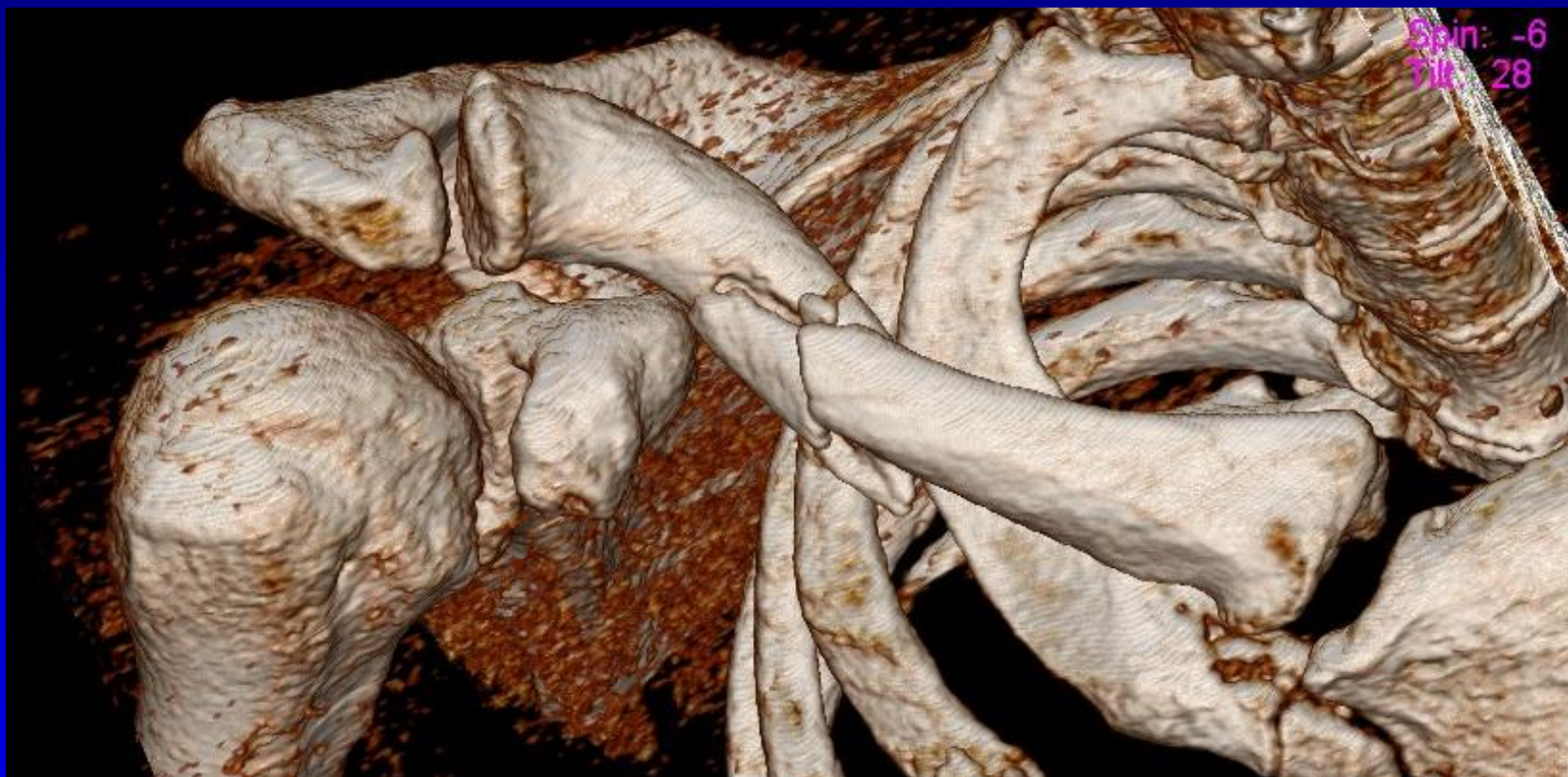

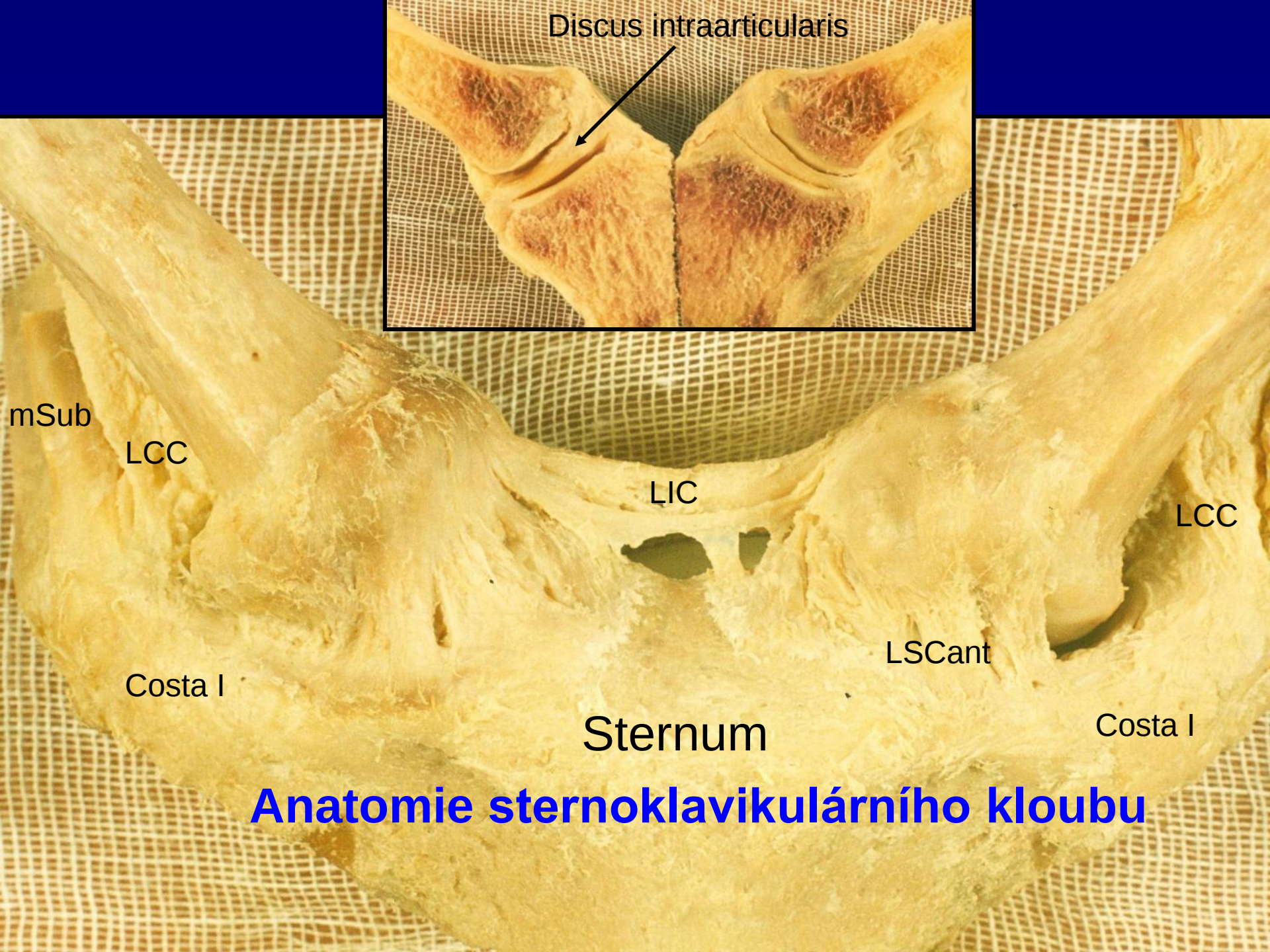

Discus intraarticularis

mSub

LCC

LIC

LCC

Costa I

LSCant

Costa I

Sternum

Anatomie sternoklavikulárního kloubu

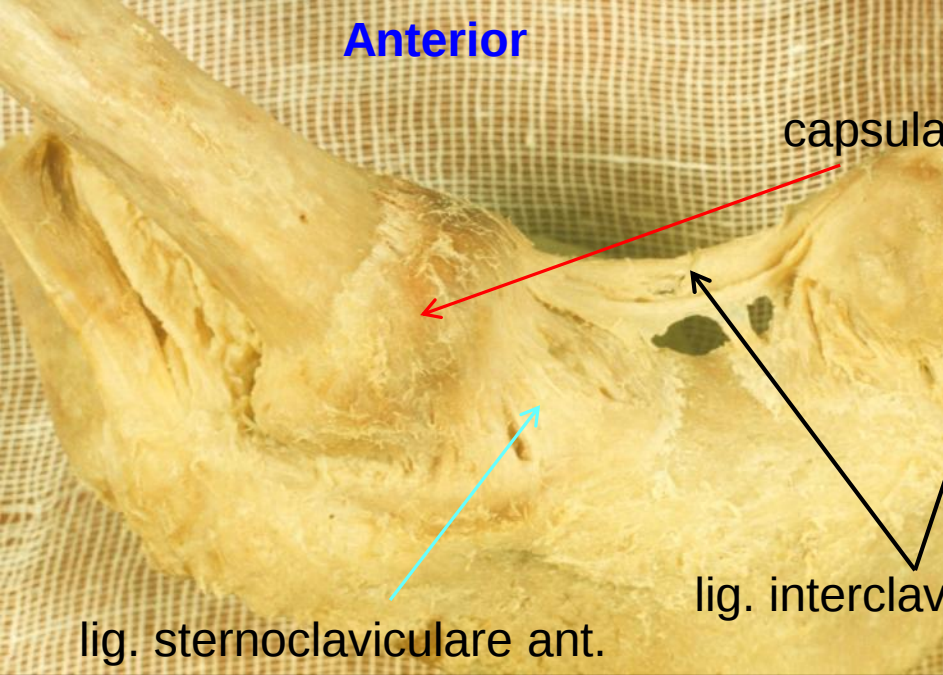

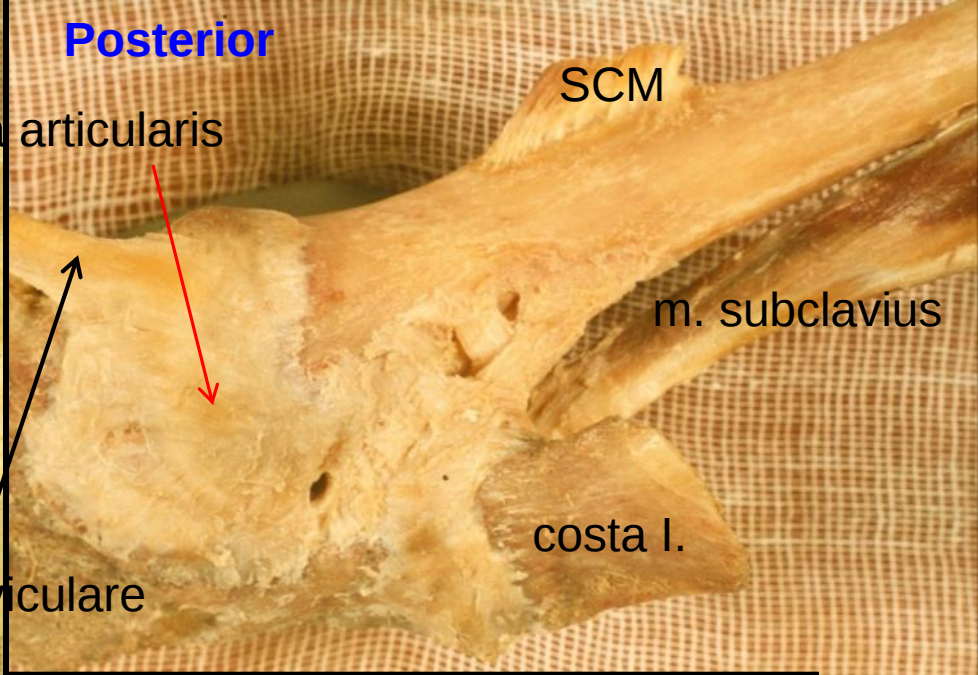

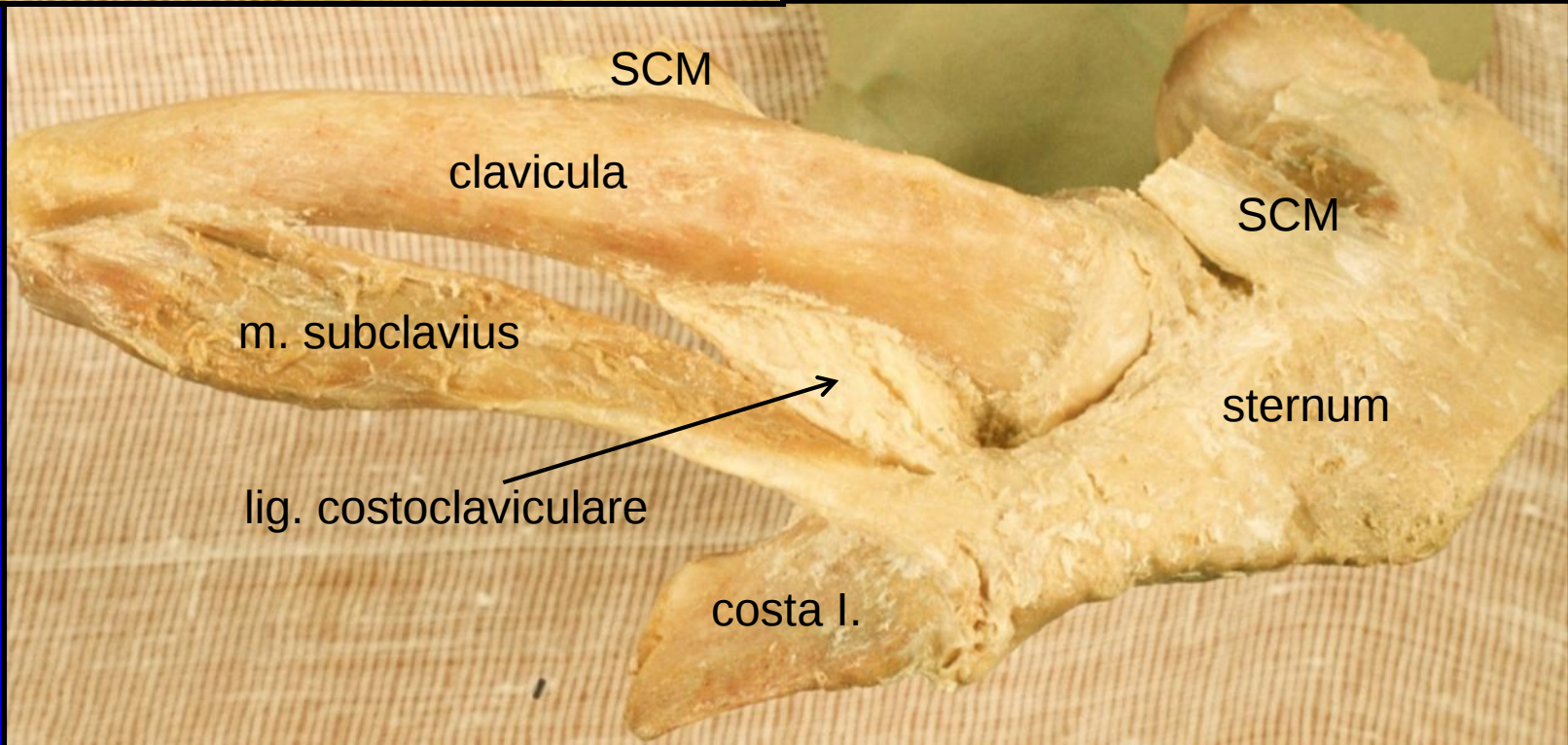

AC kloub

akromion-klíček

AC vazy, lig. CoCa, lig. CoAc

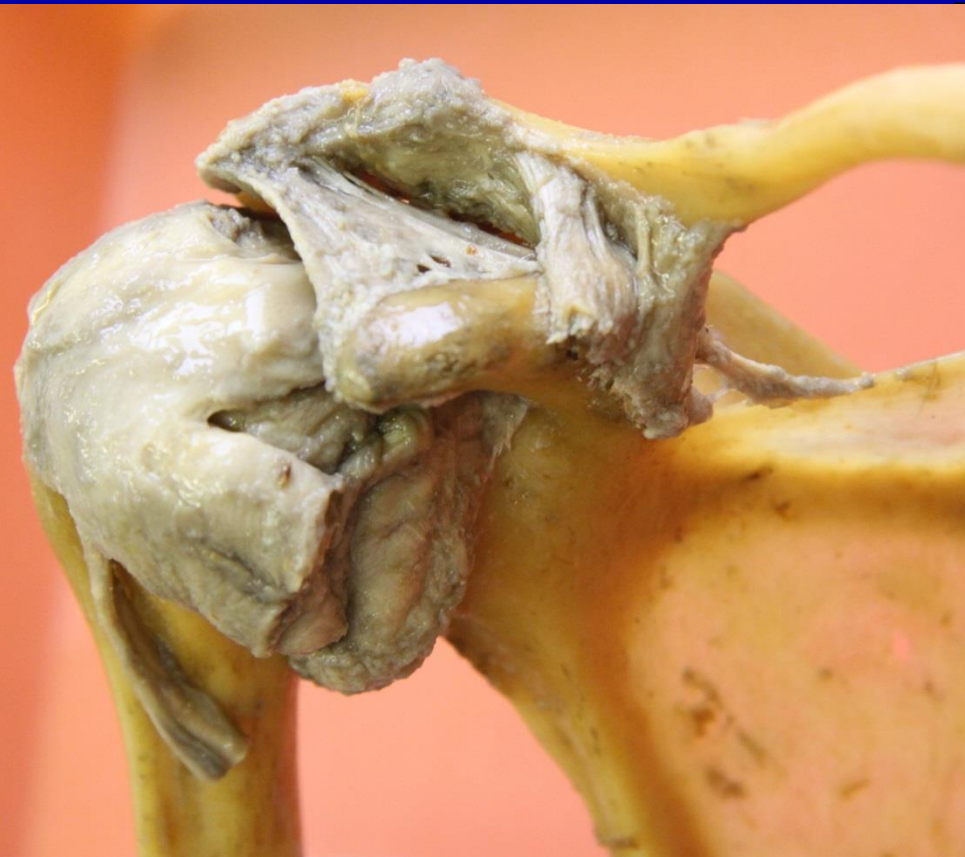

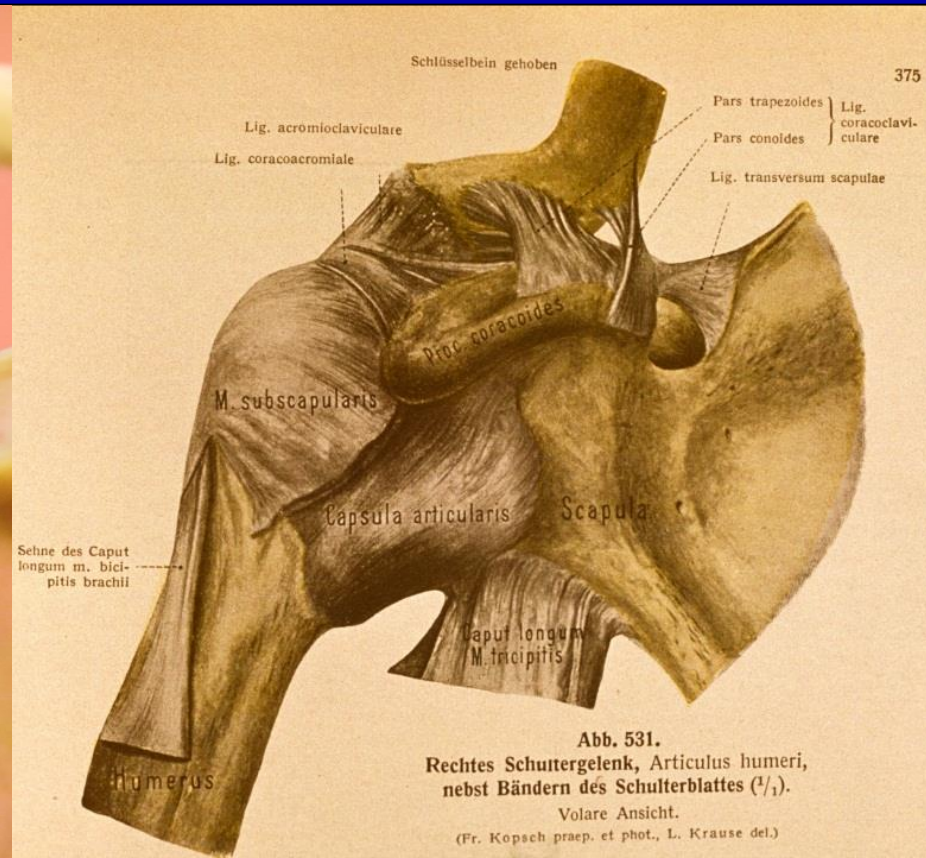

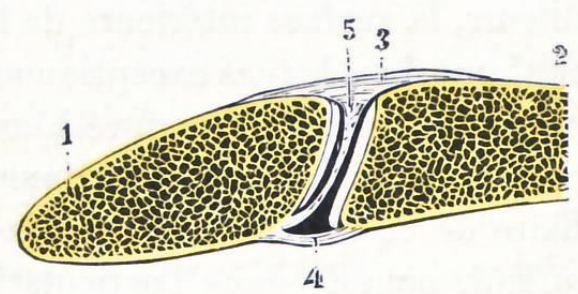

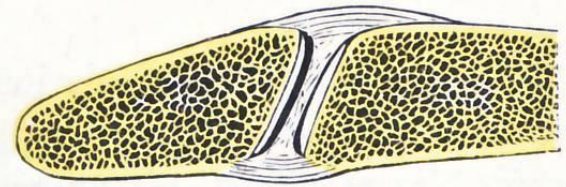

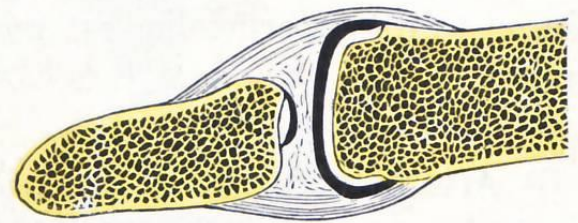

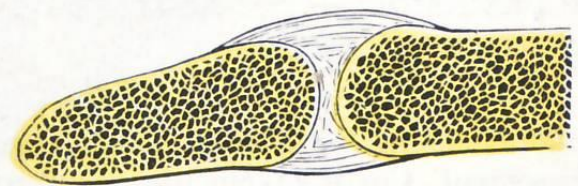

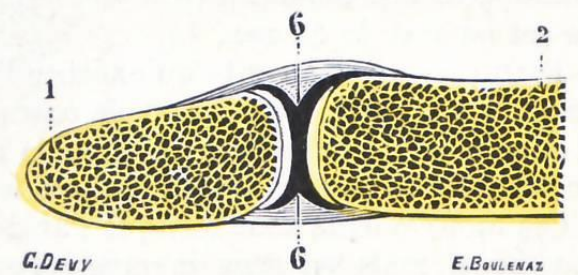

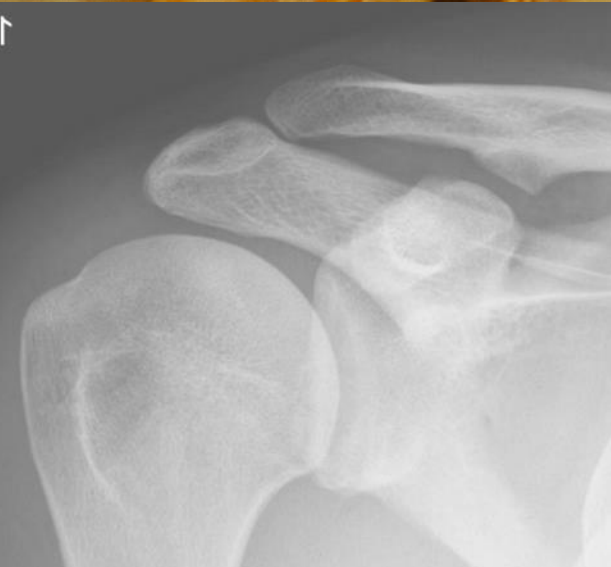

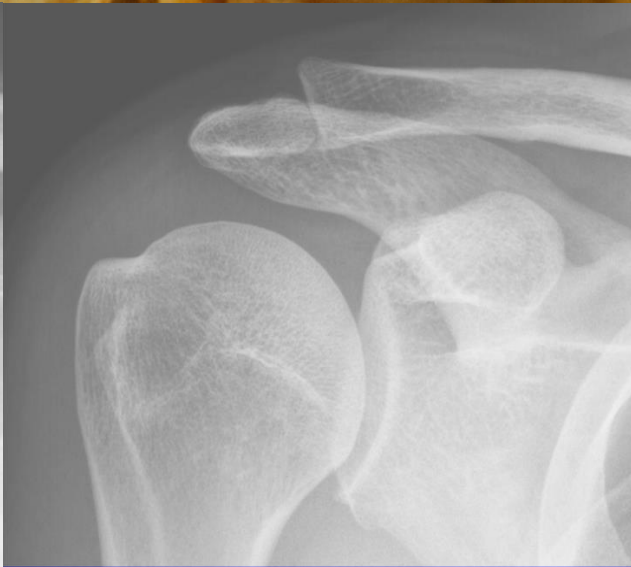

G. DEY

E. BOULENAZ

AC kloub

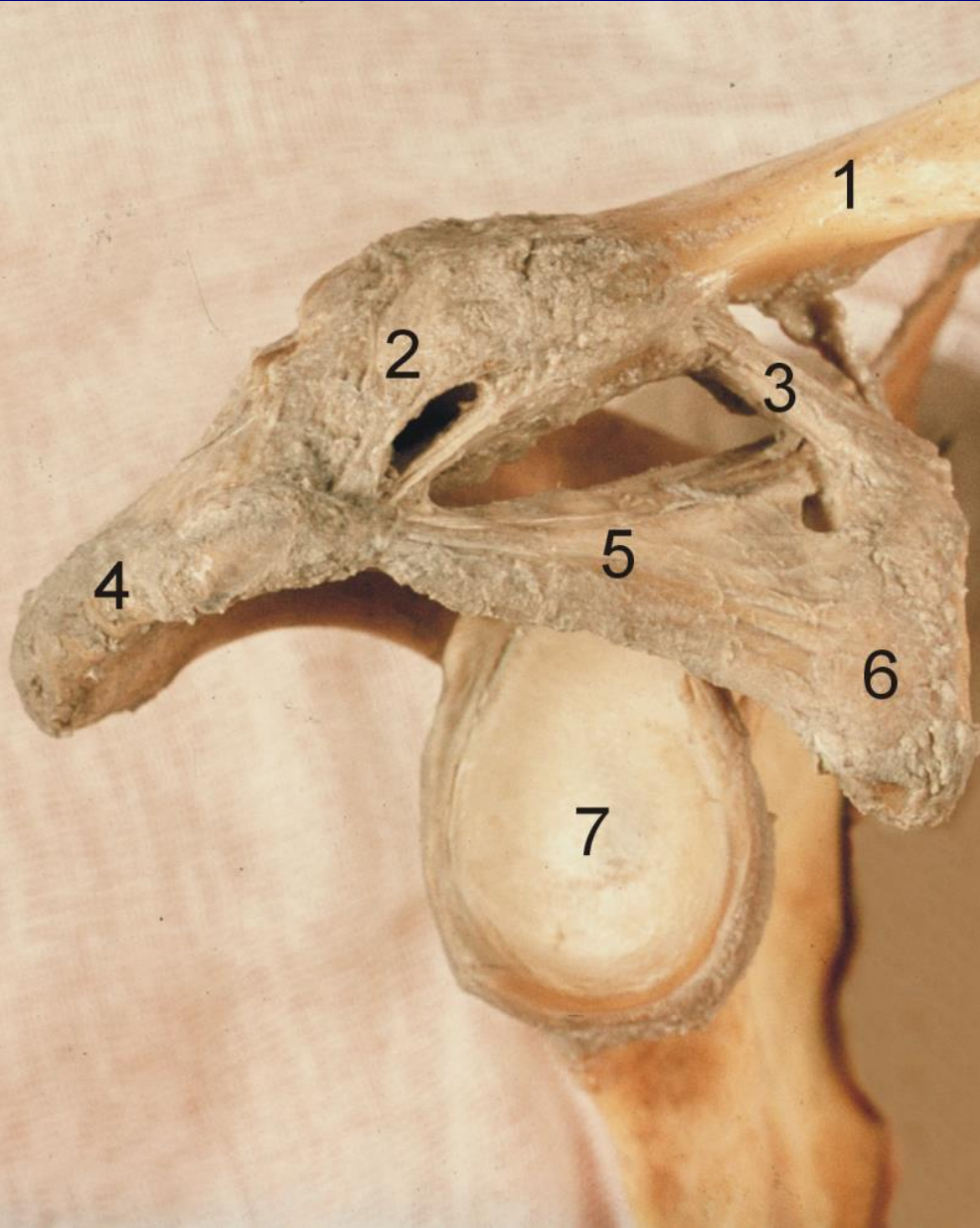

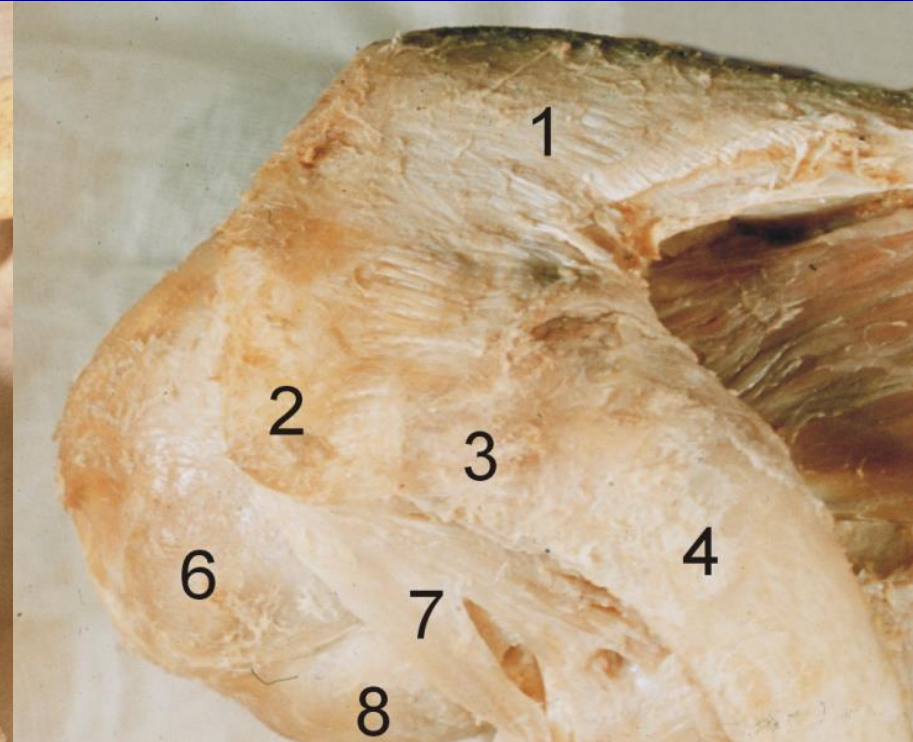

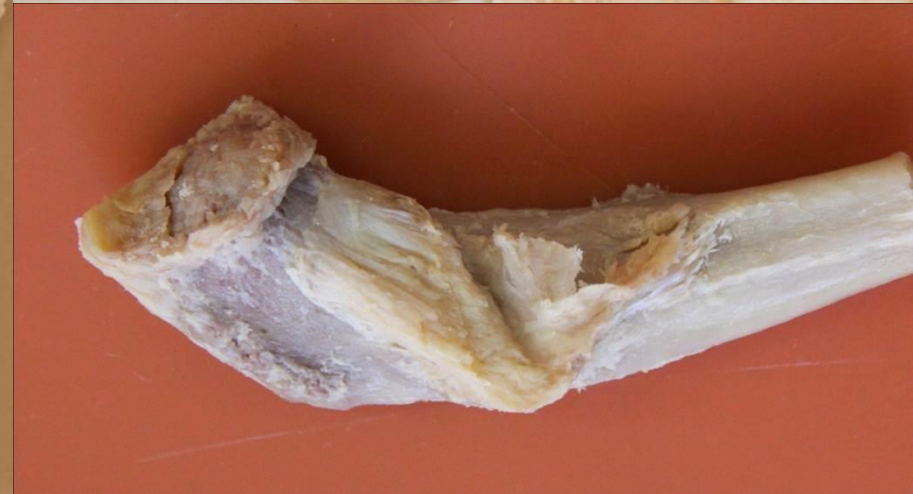

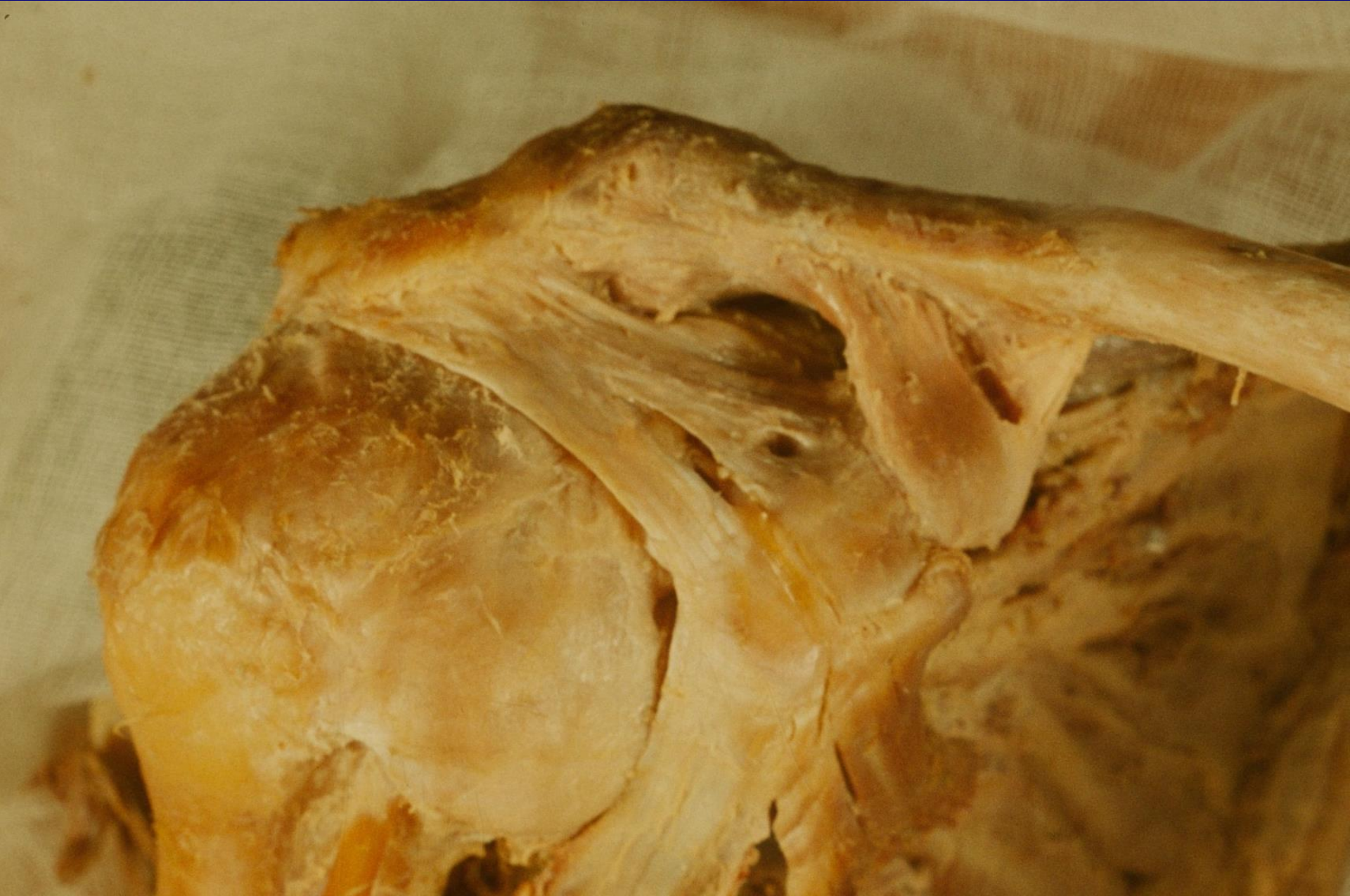

AC luxace

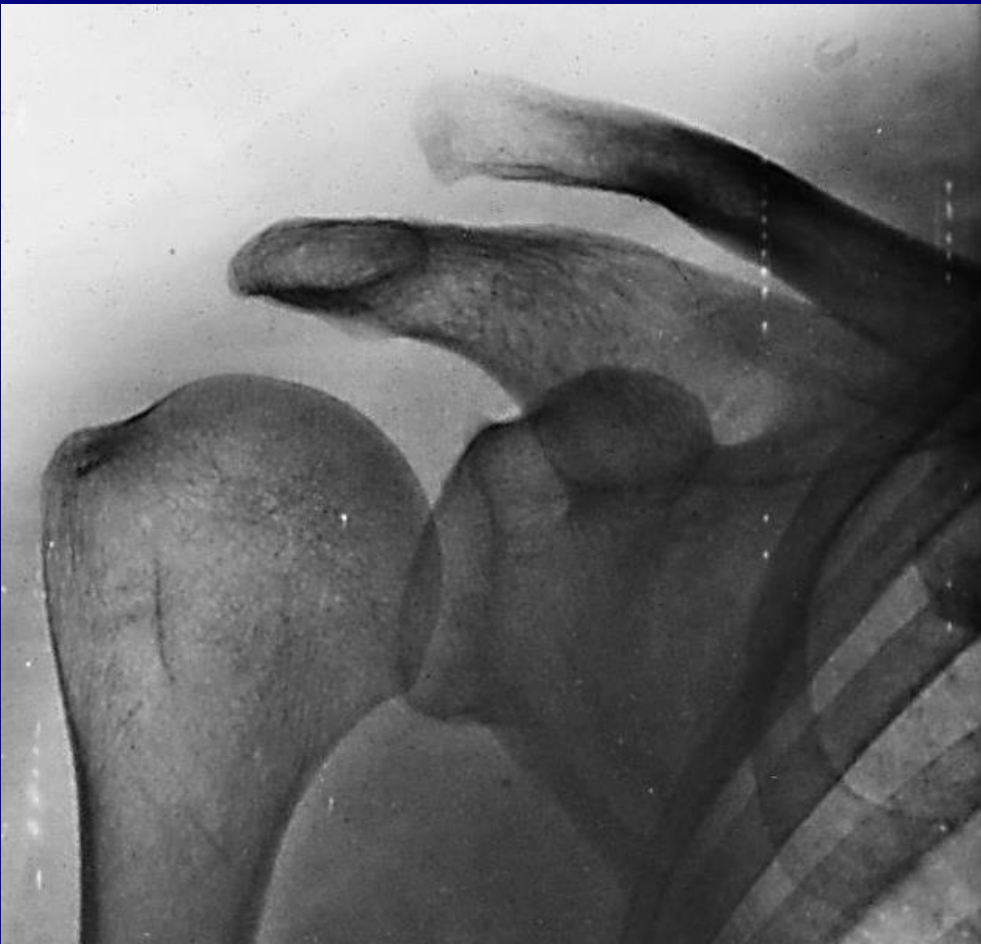

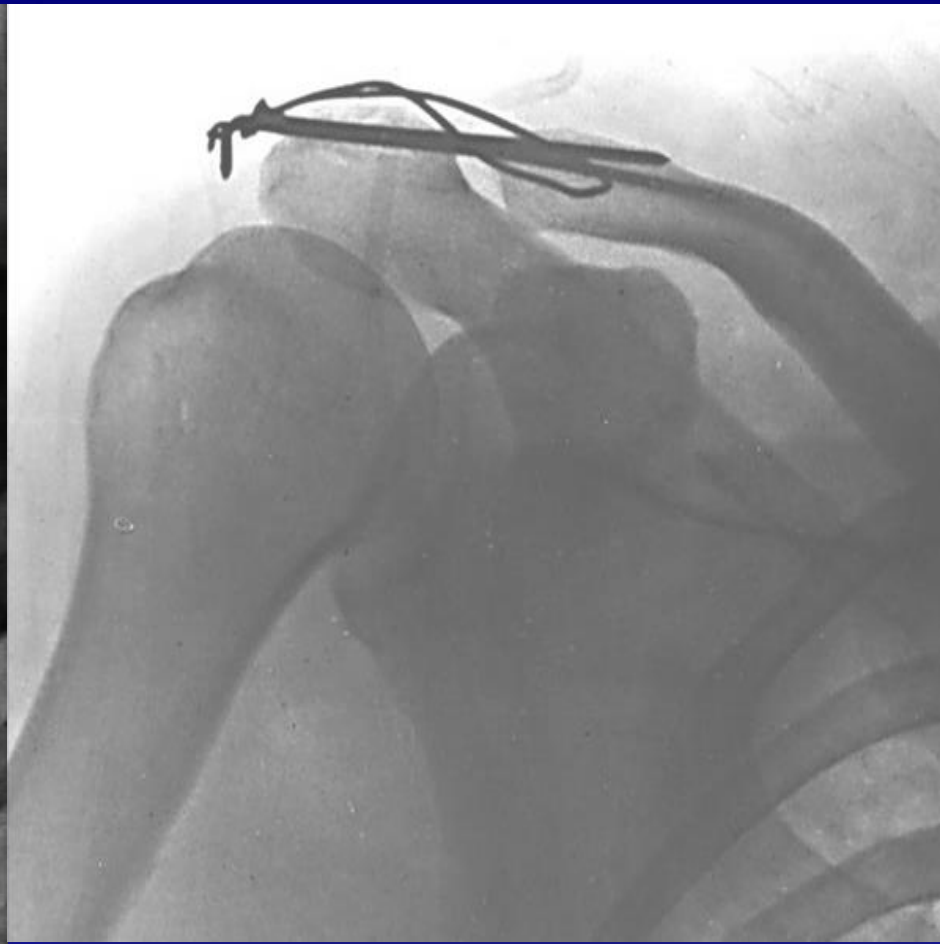

AC kloub





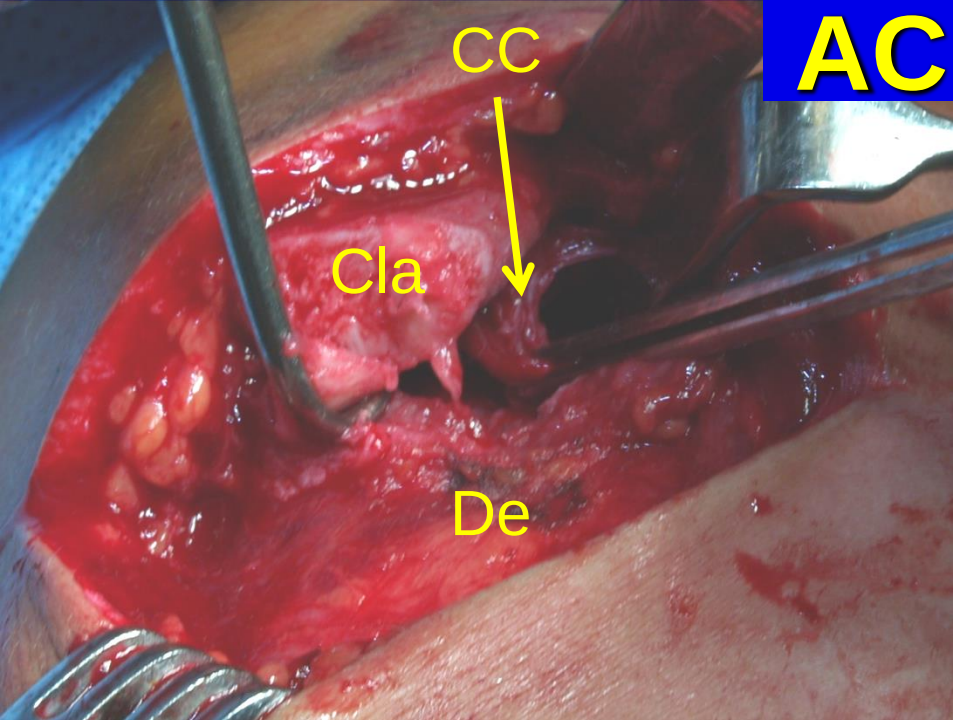

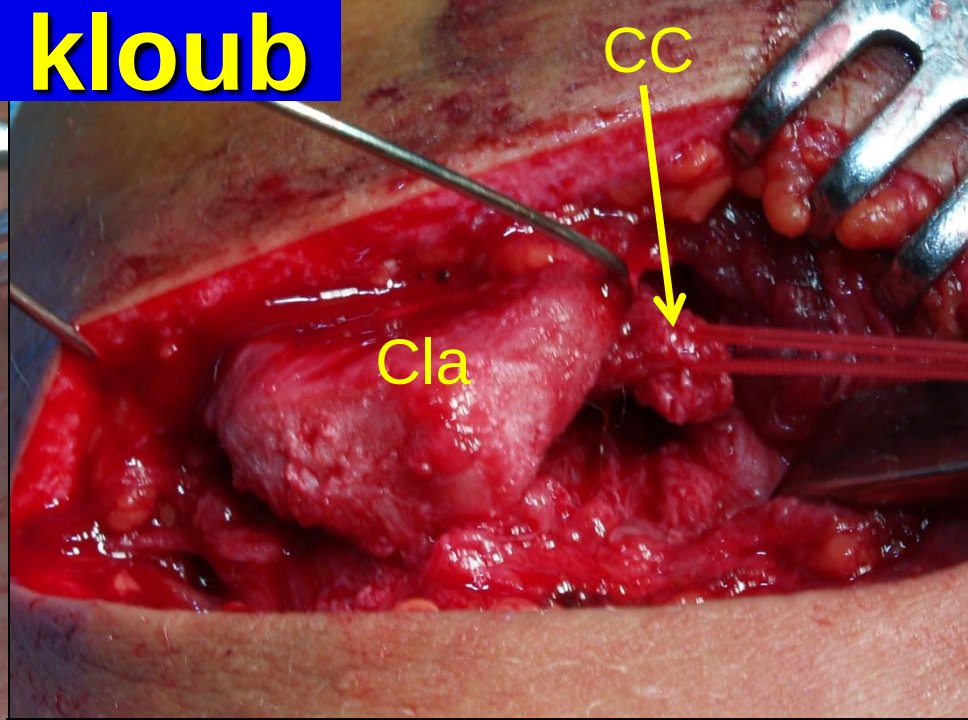

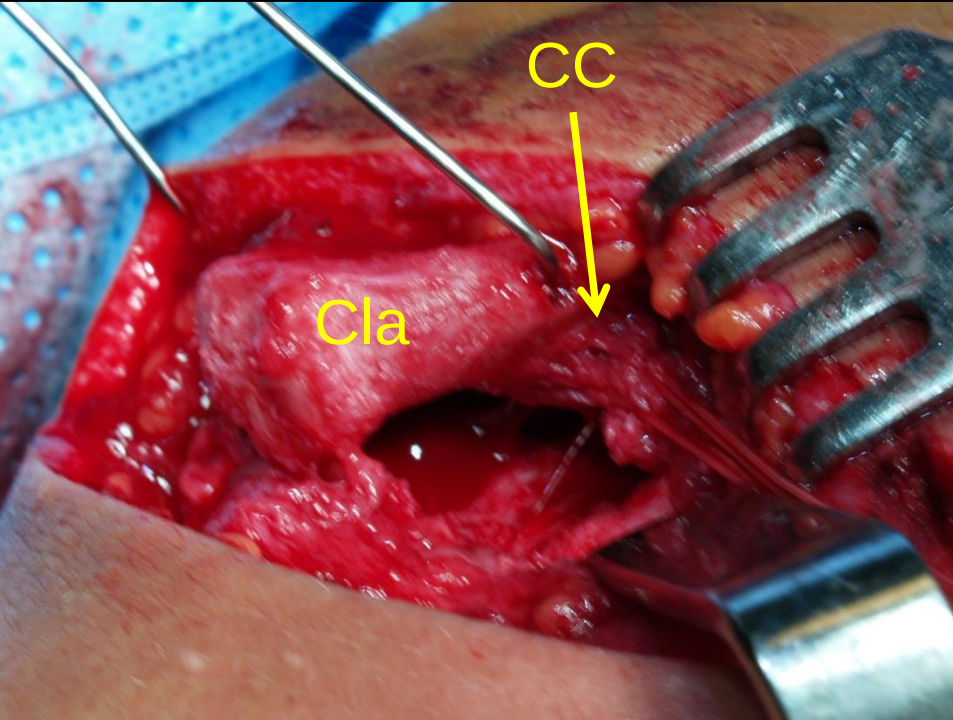

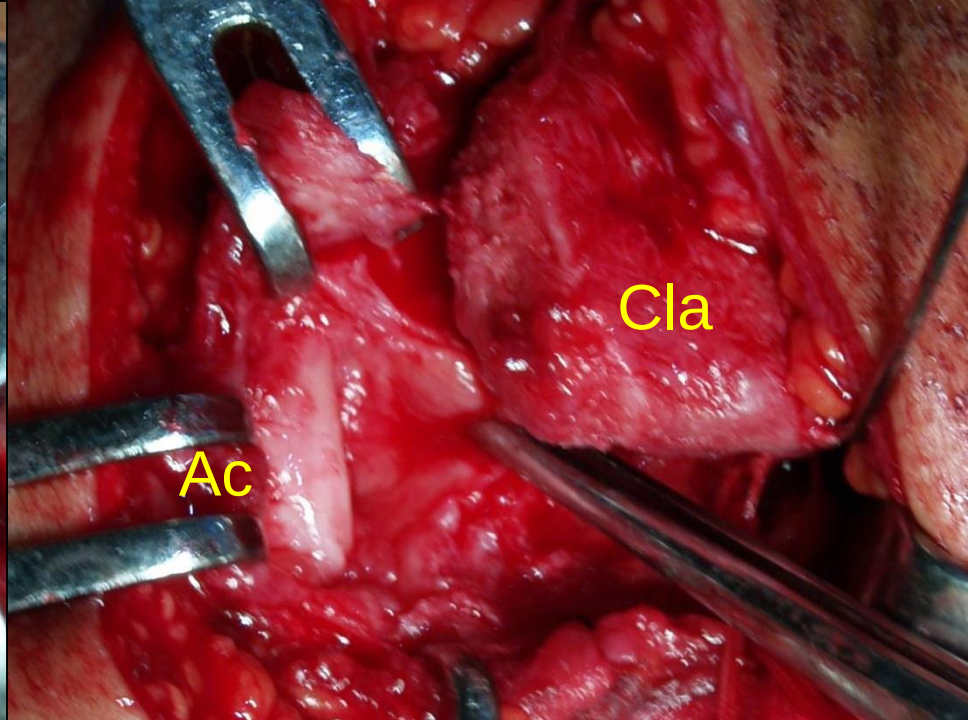

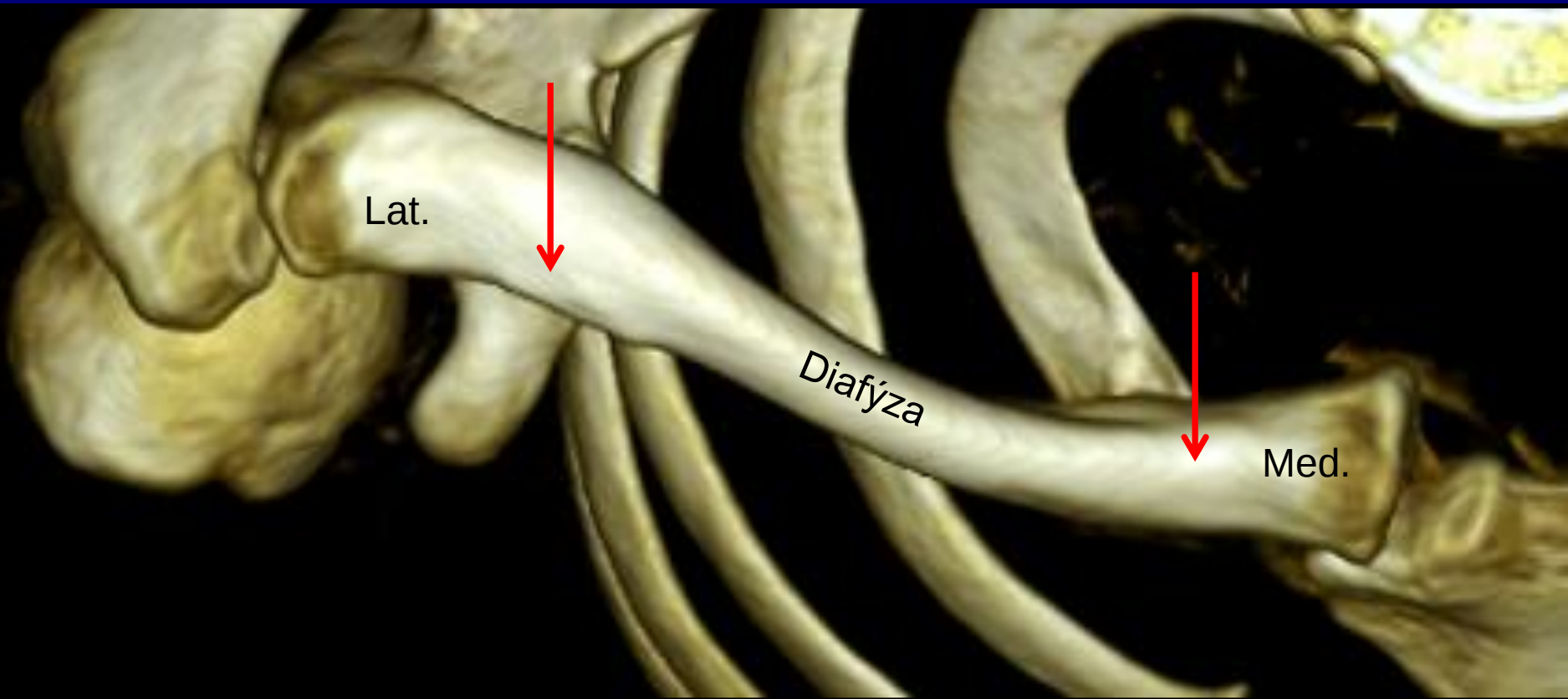

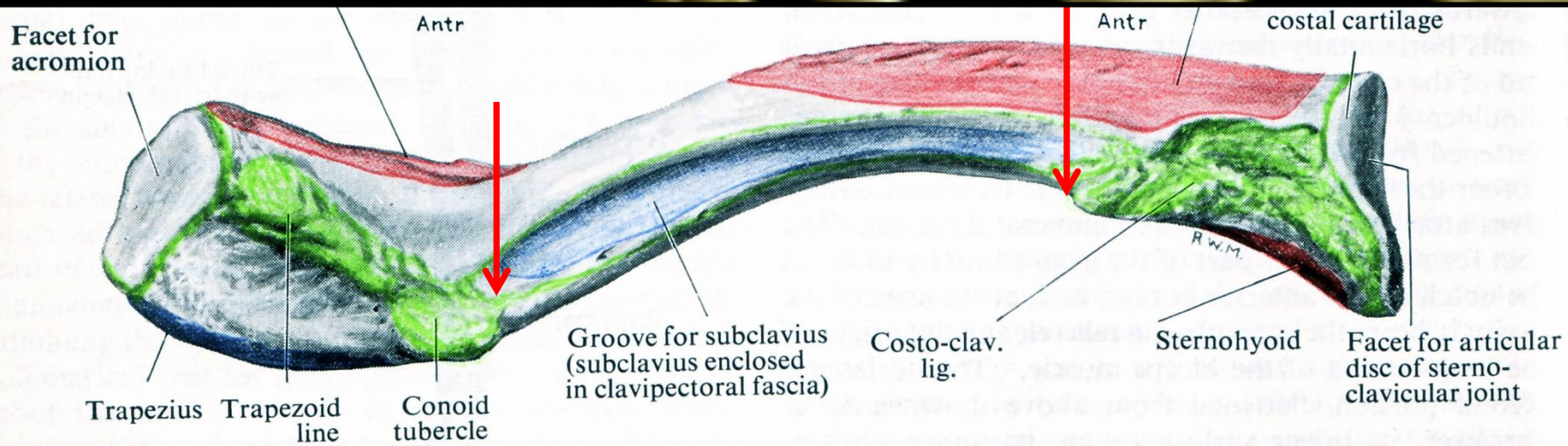

Glenohumerální kloub



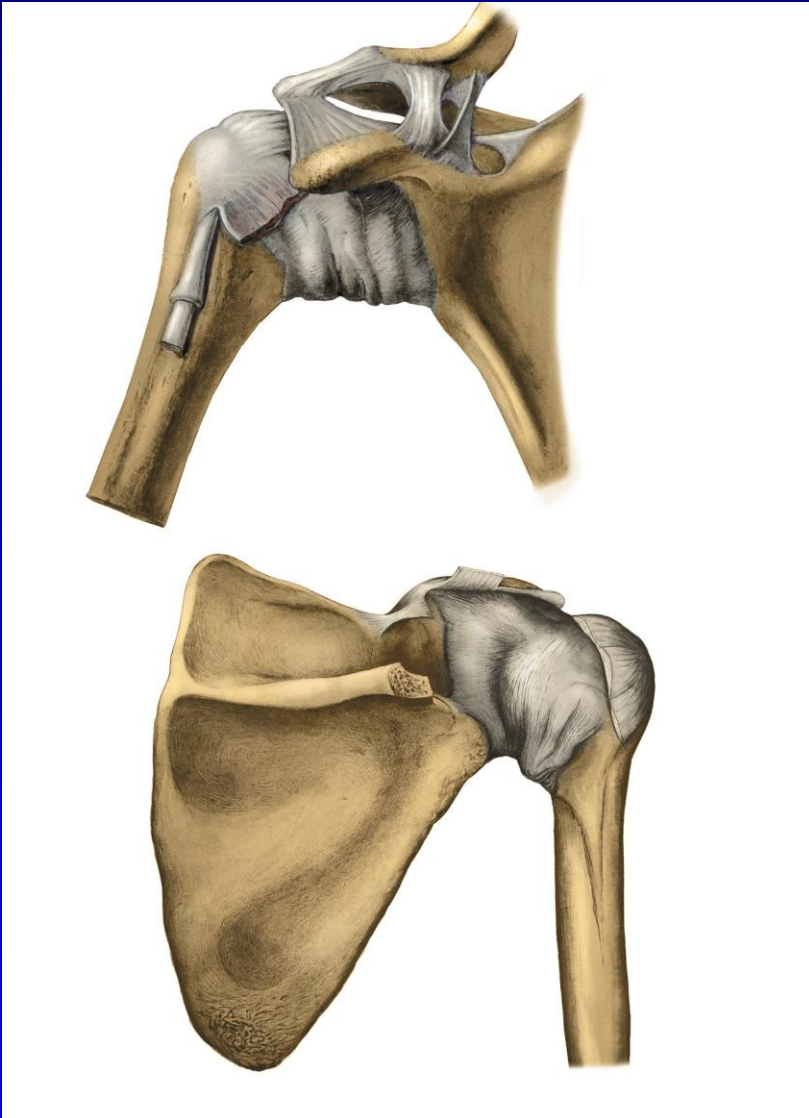

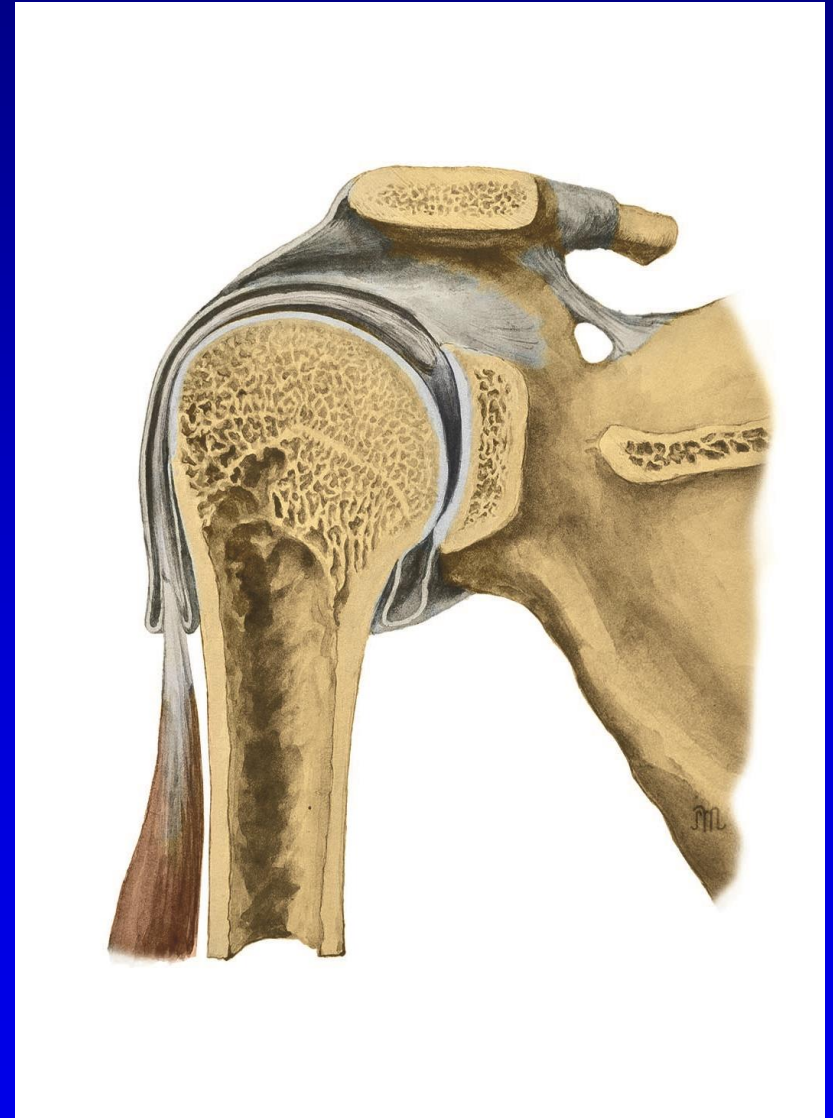

Scapula

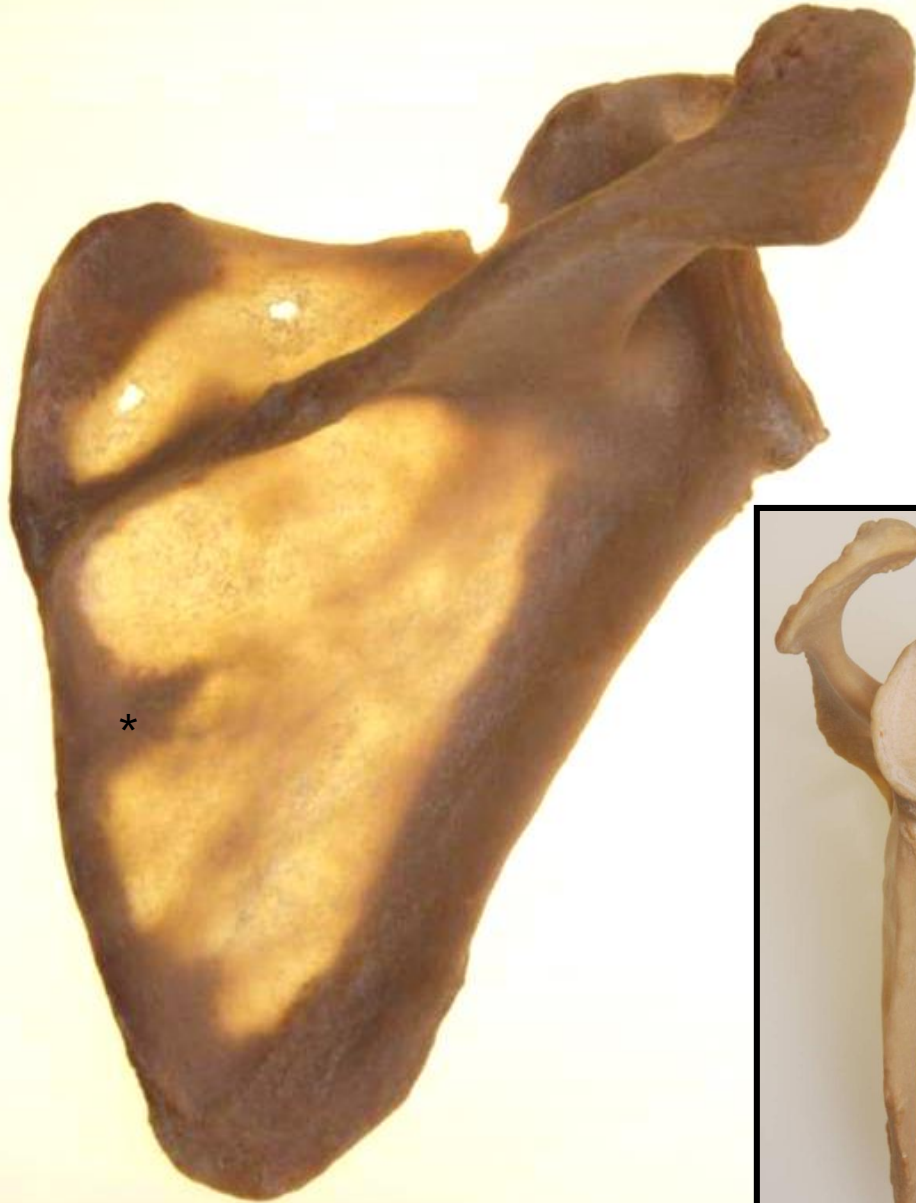

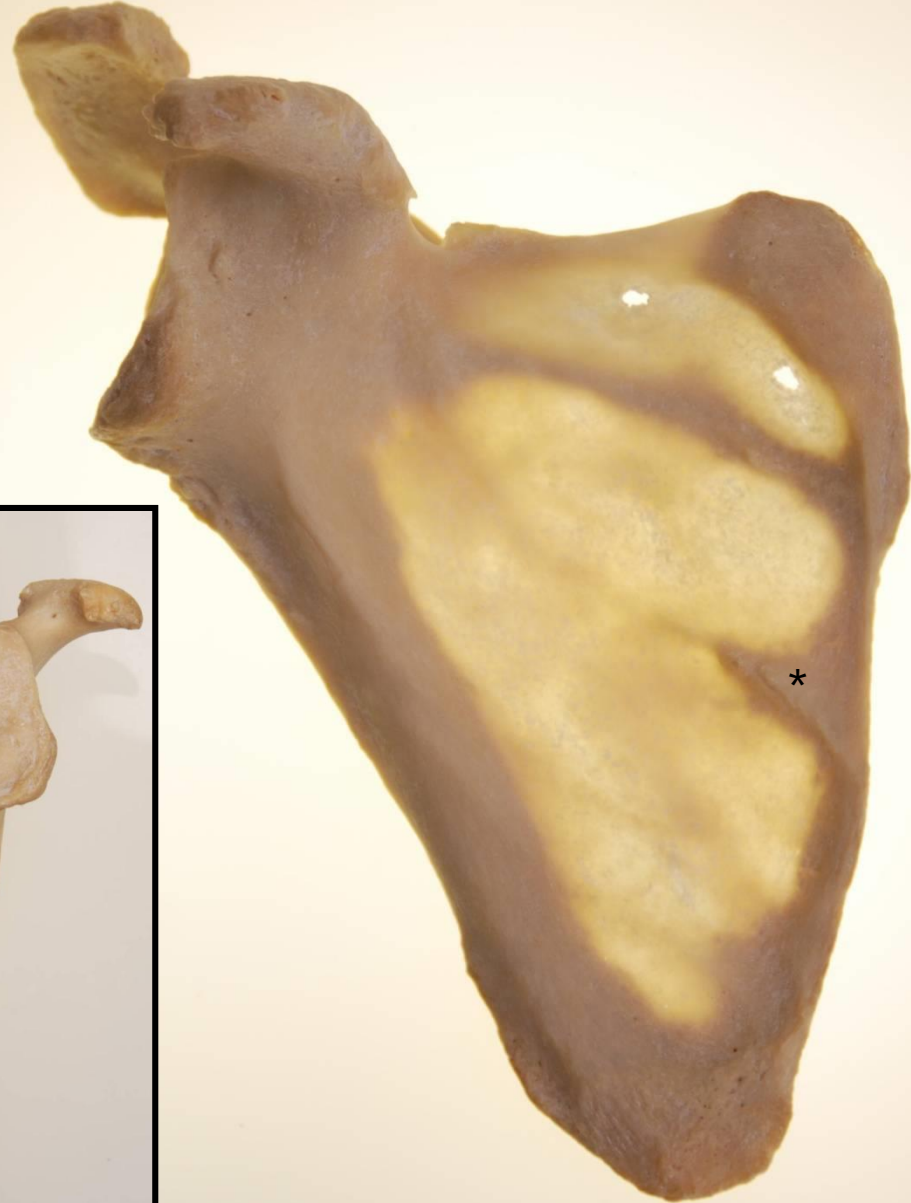

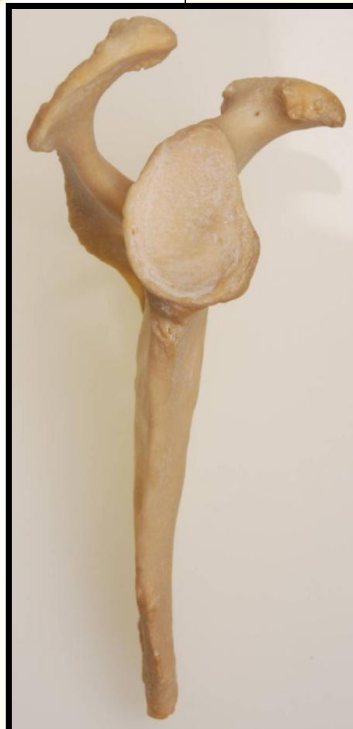

Humerus

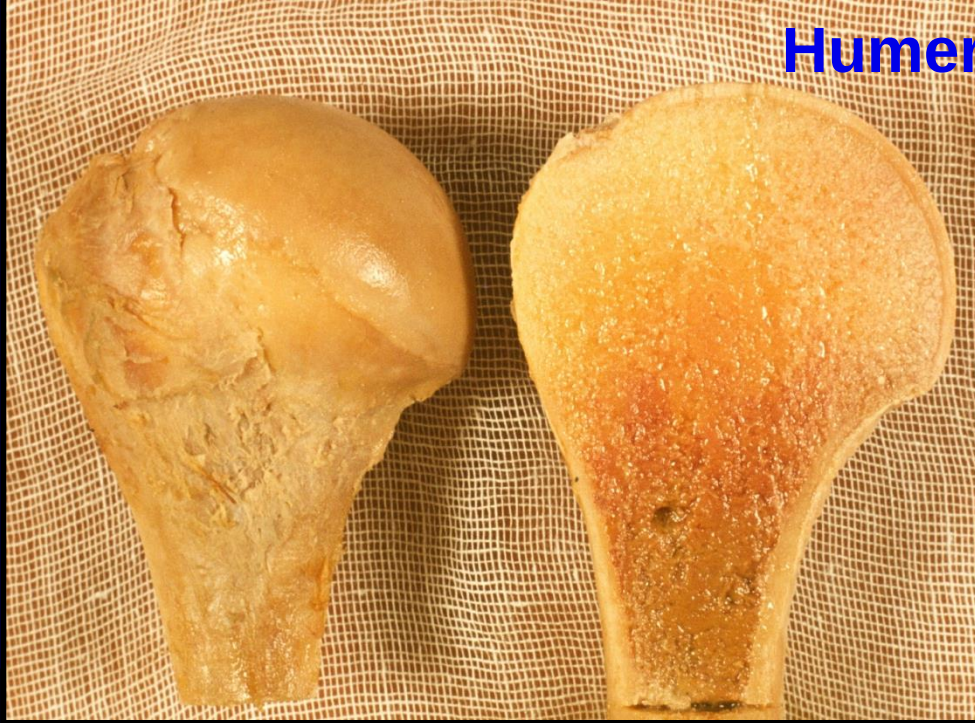

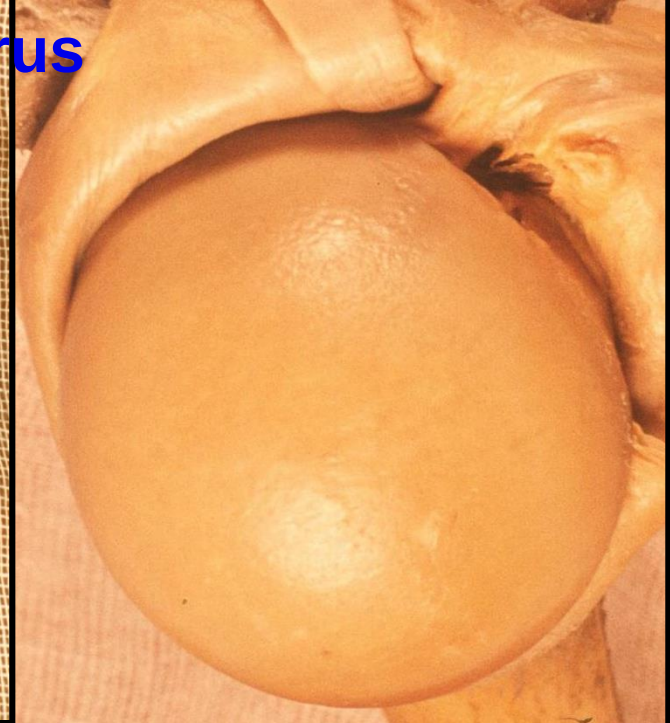

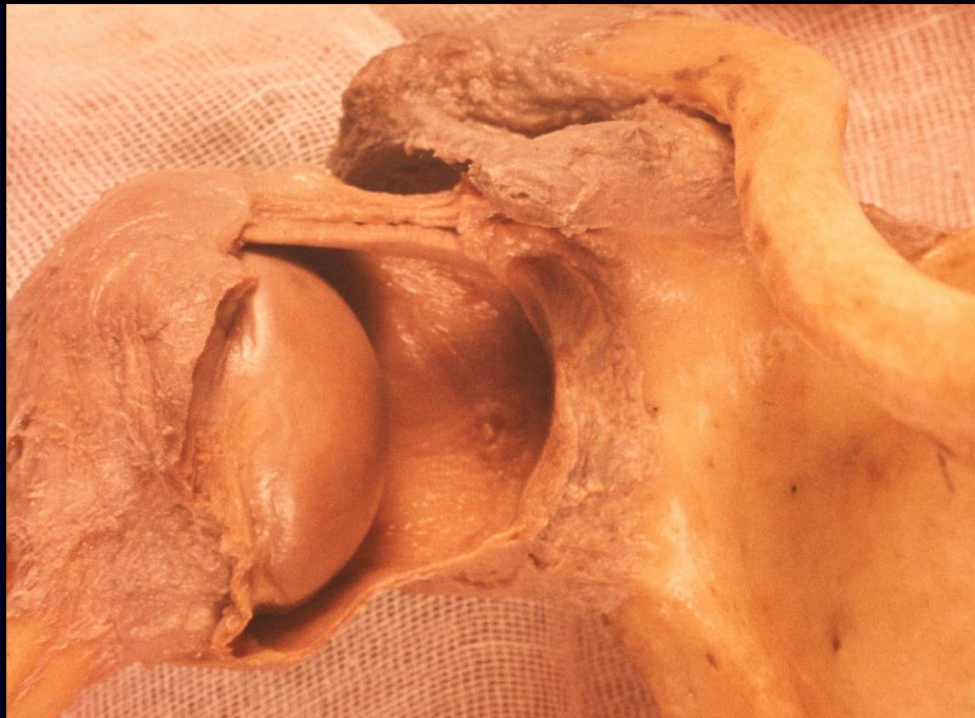

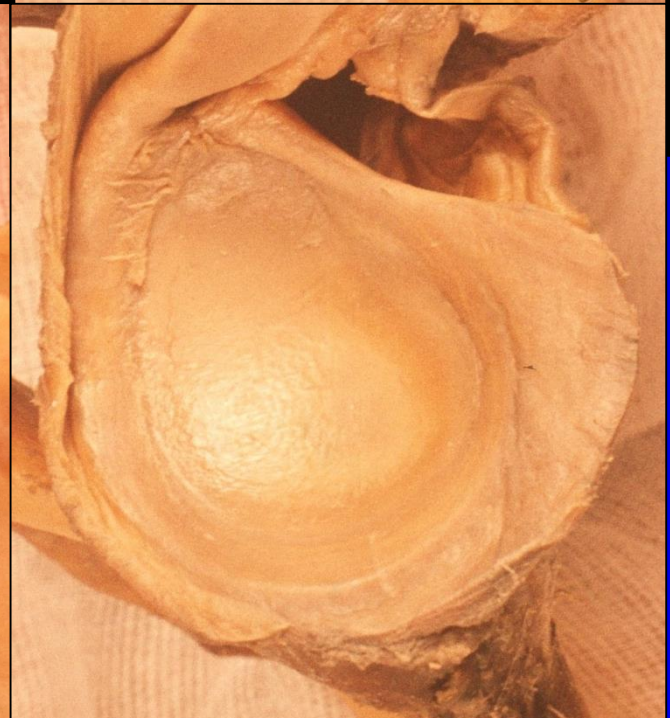

Labrum gleniodale



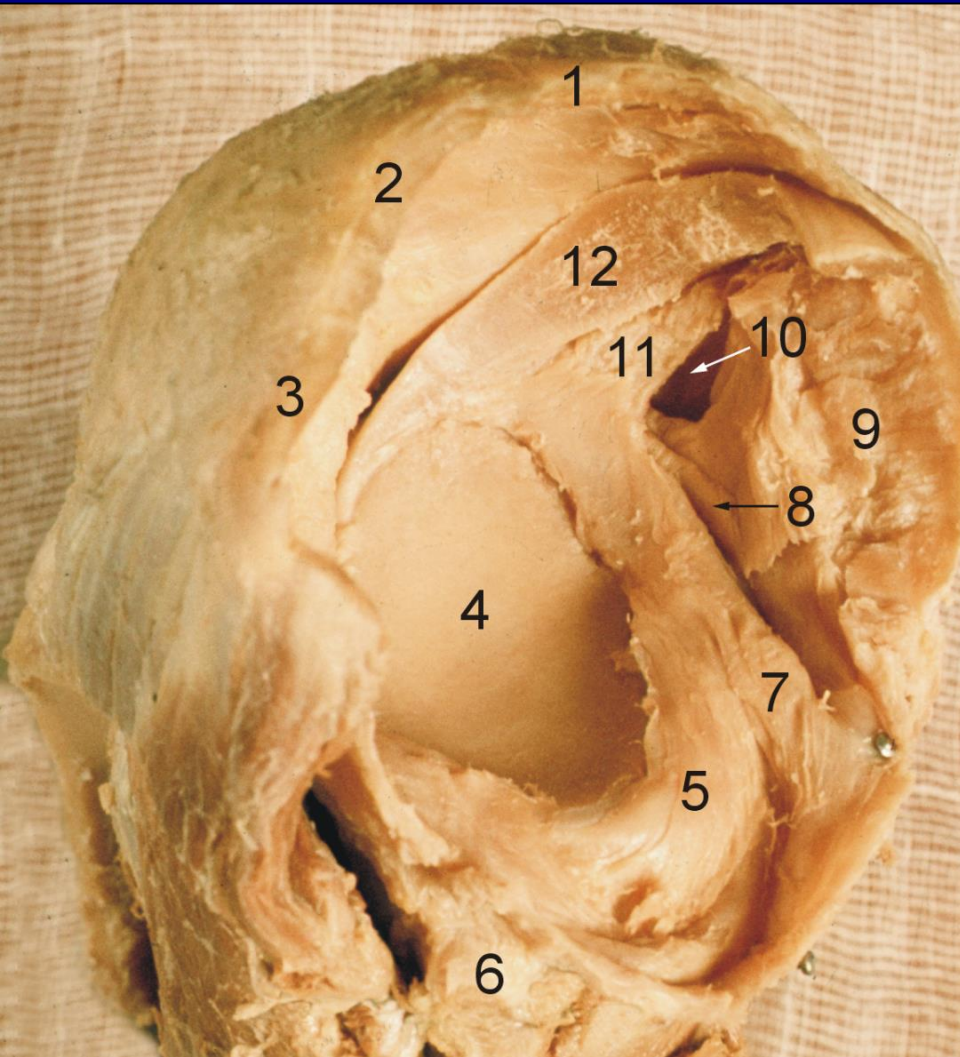

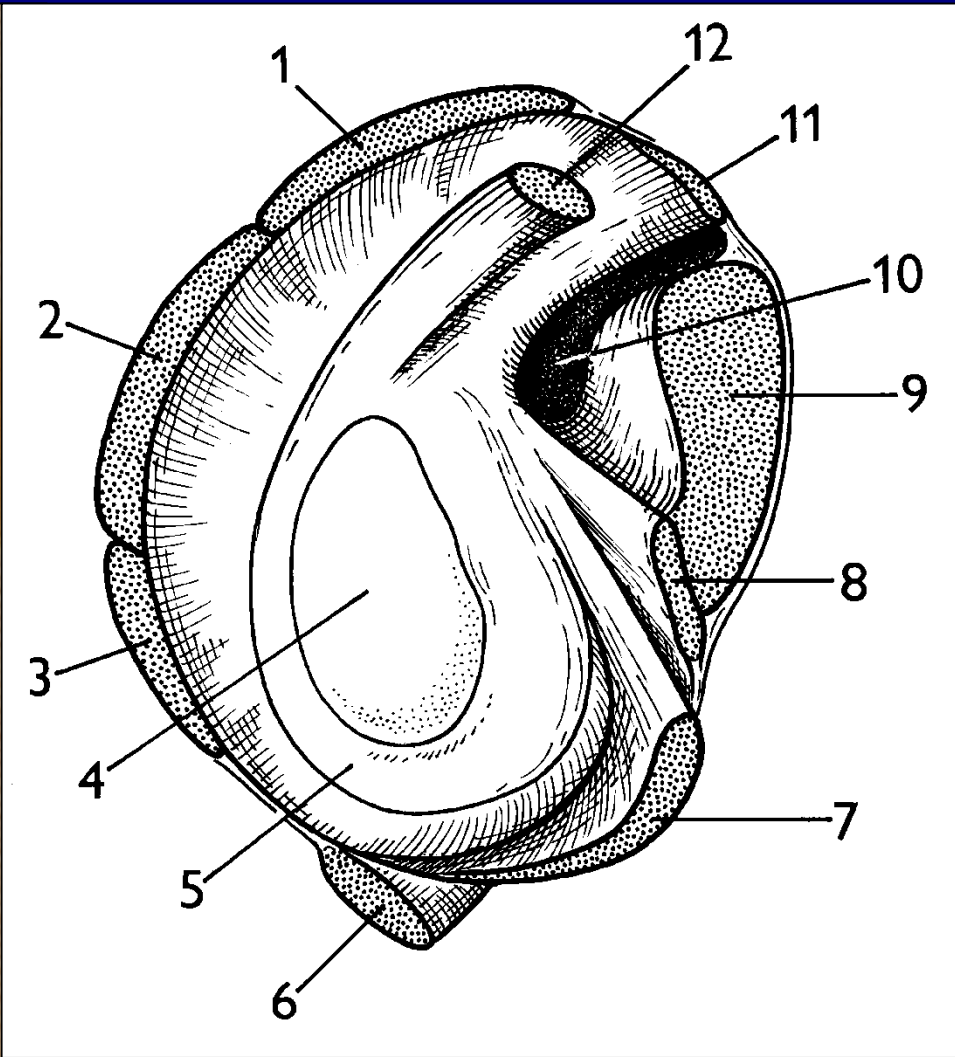

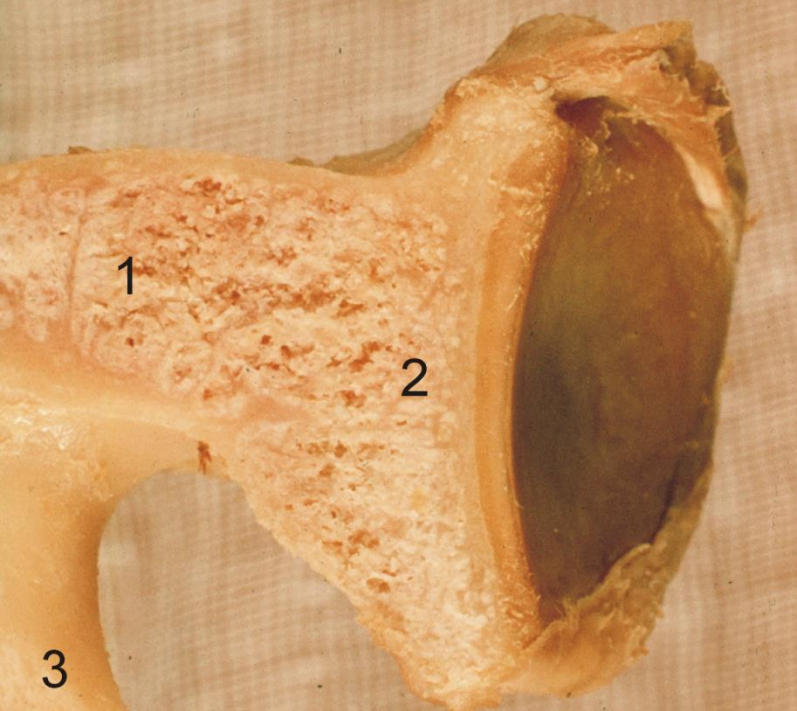

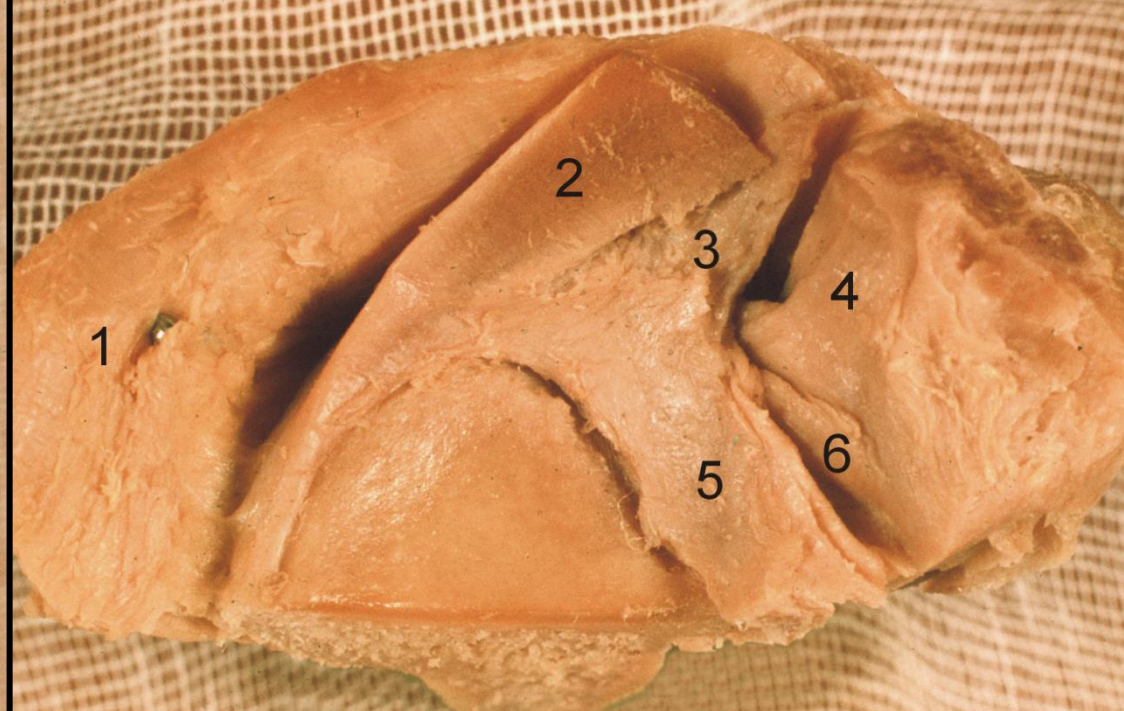

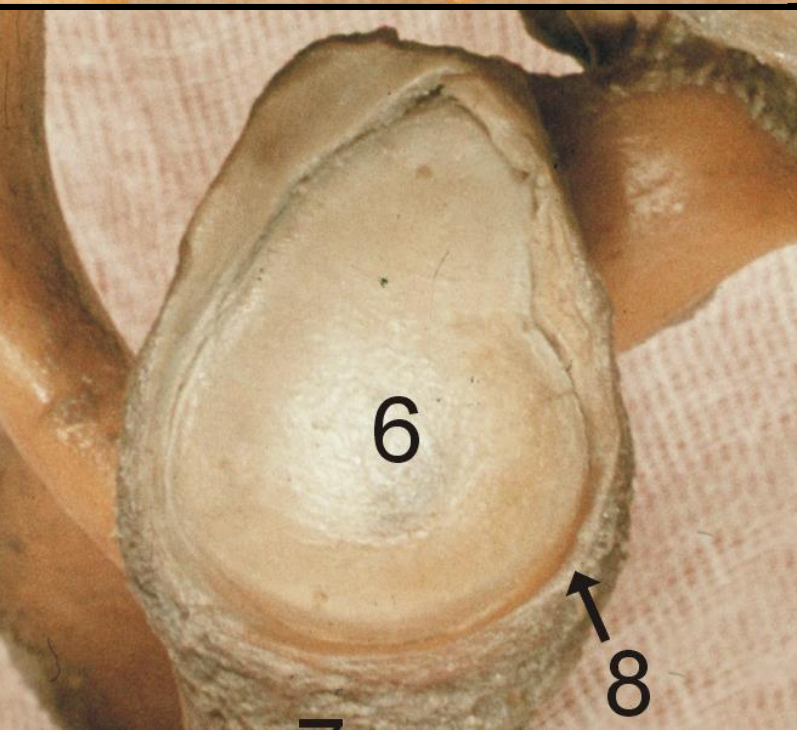

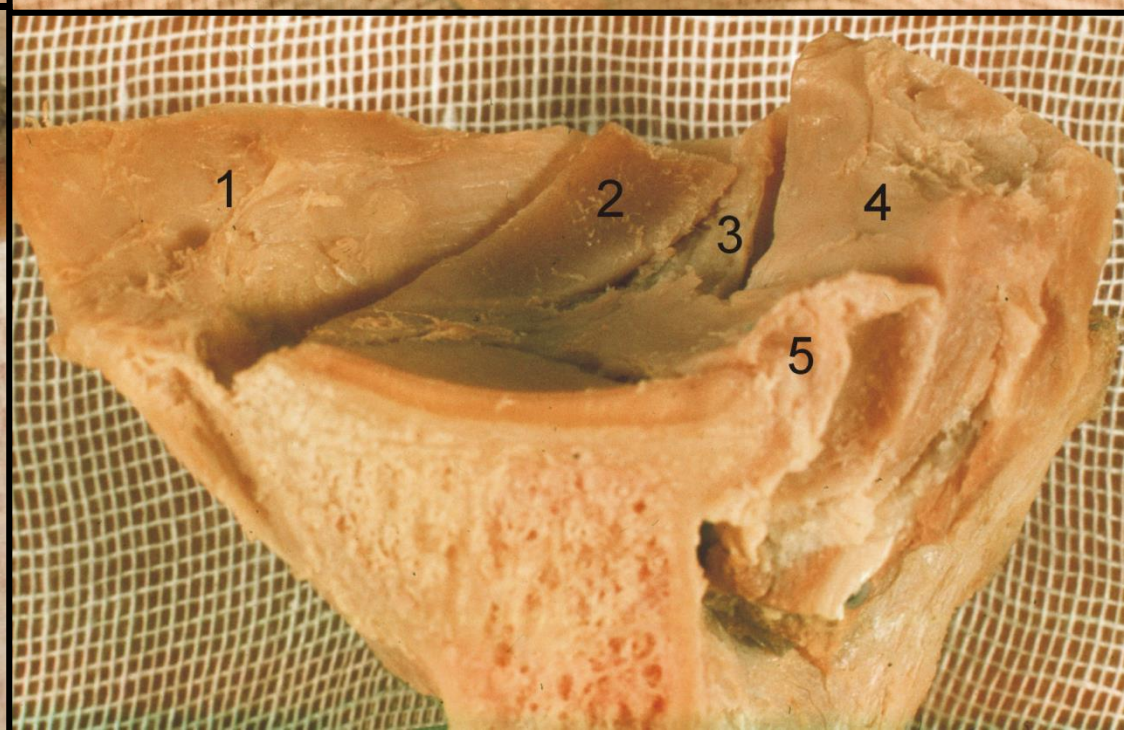

Kloubní pouzdro

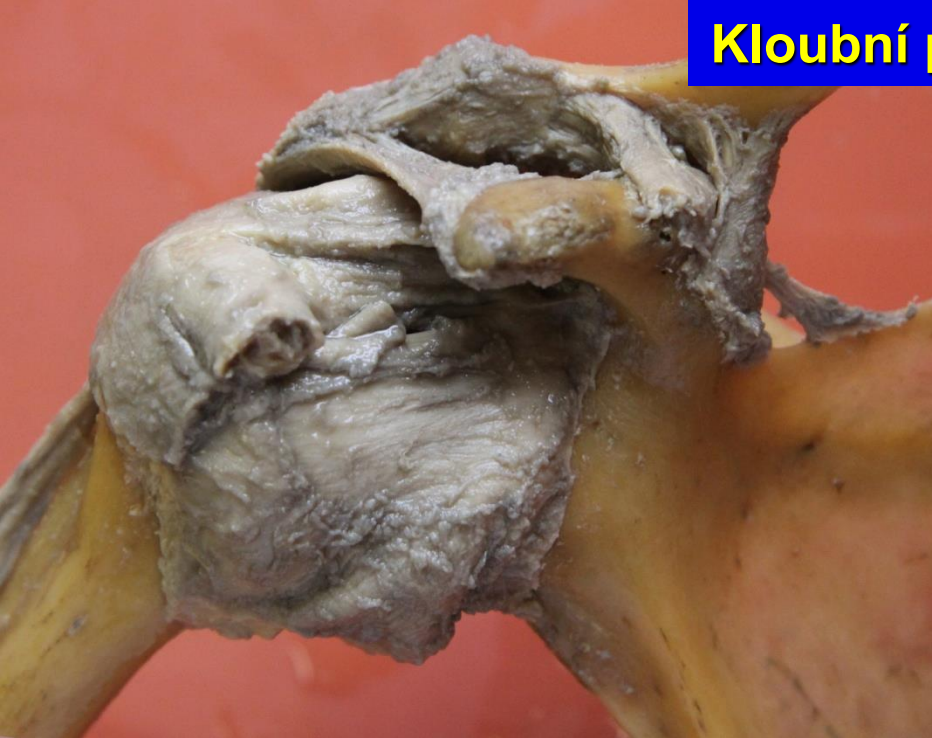

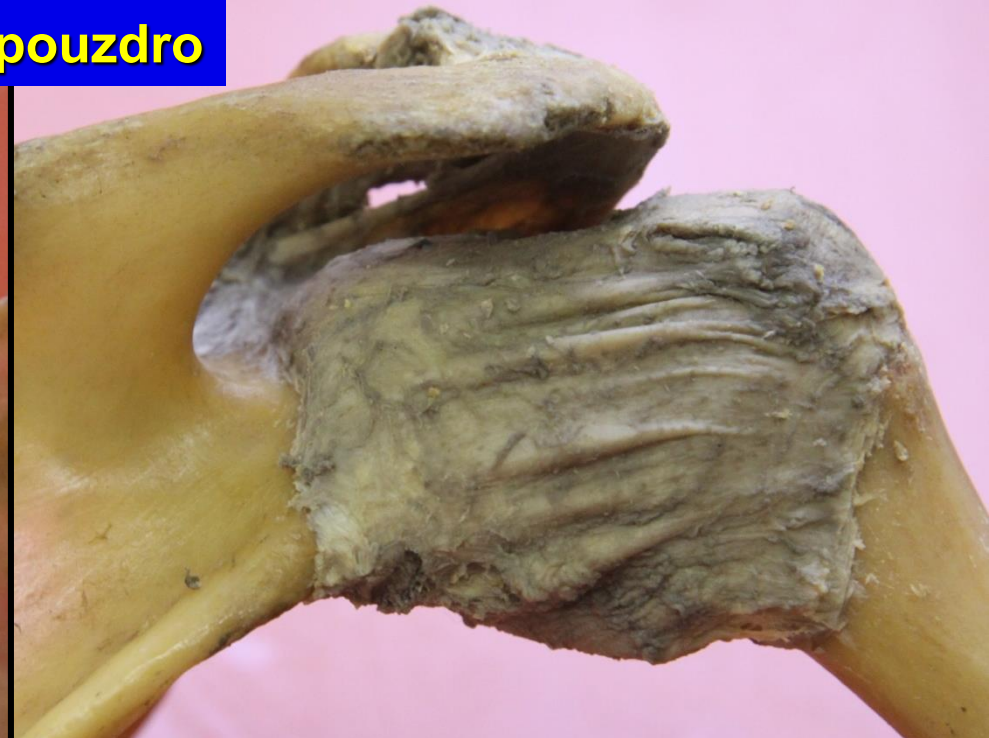

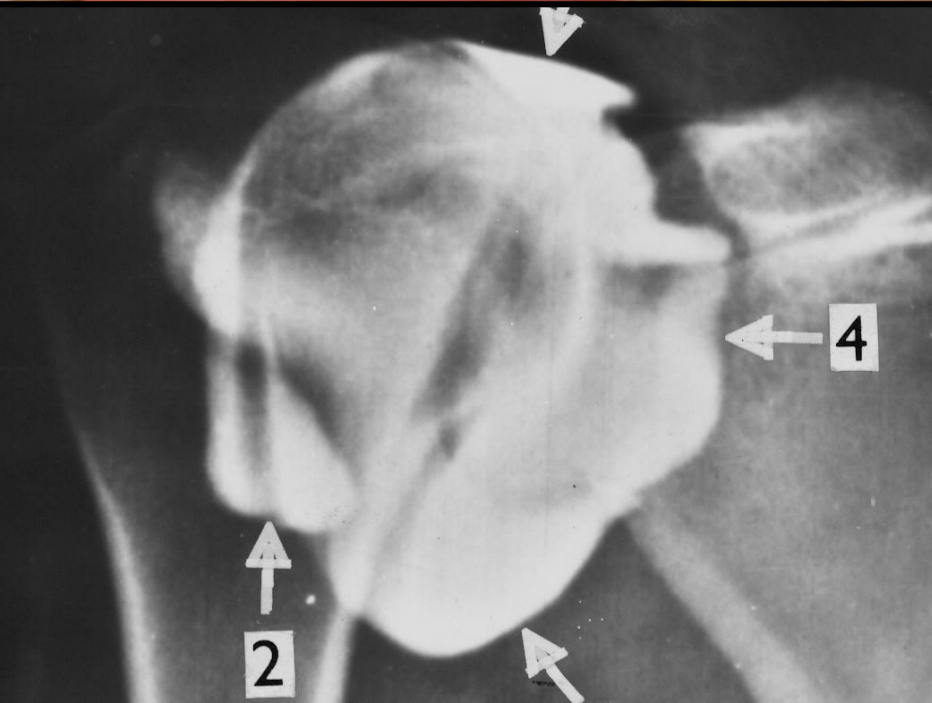

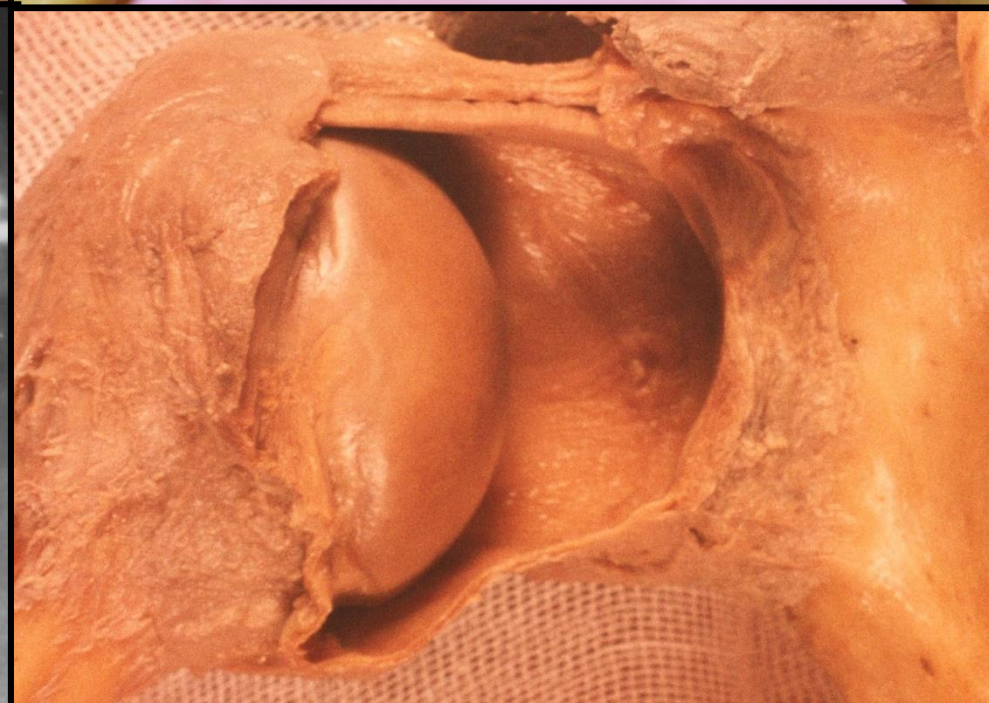

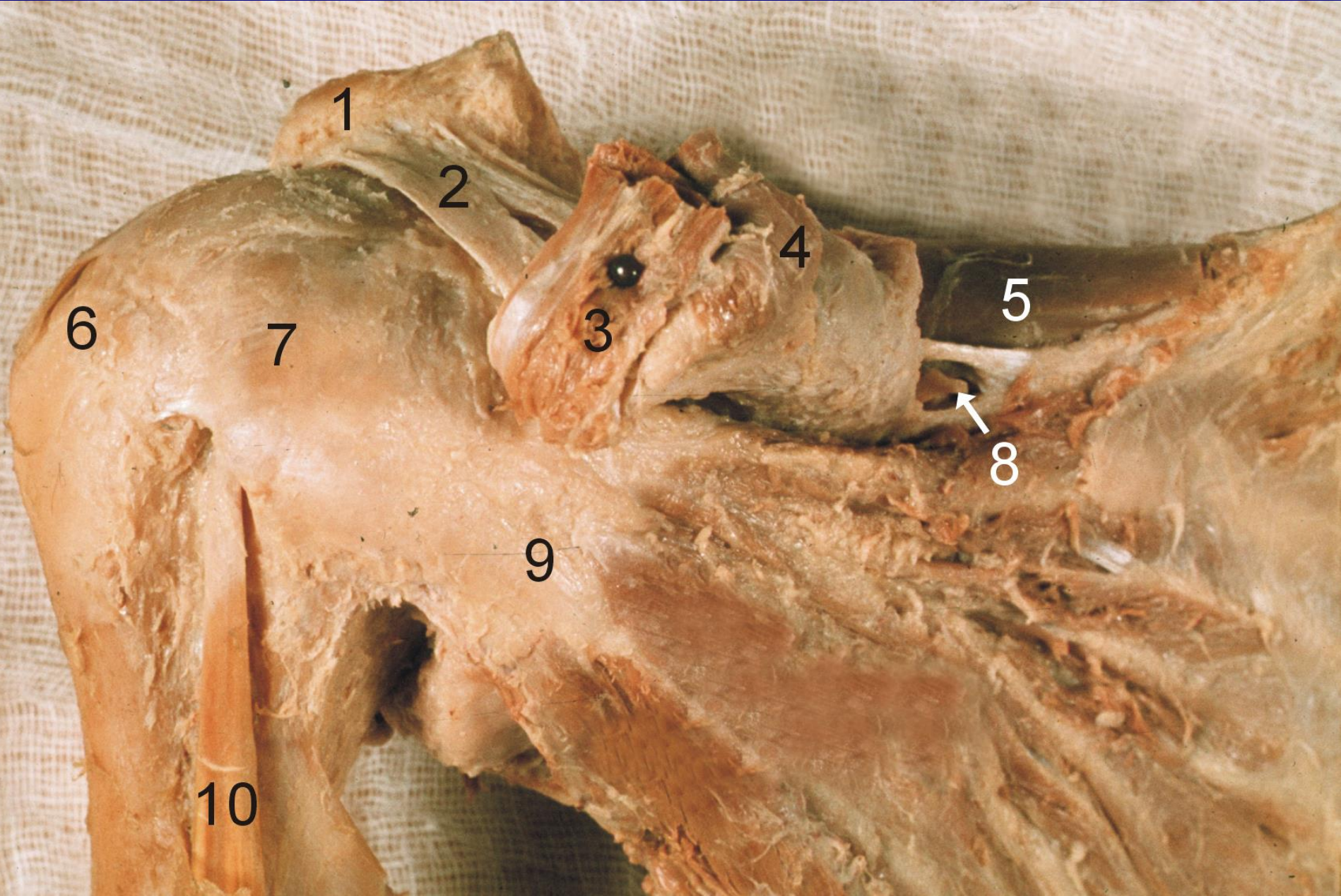

Rotátorová manžeta

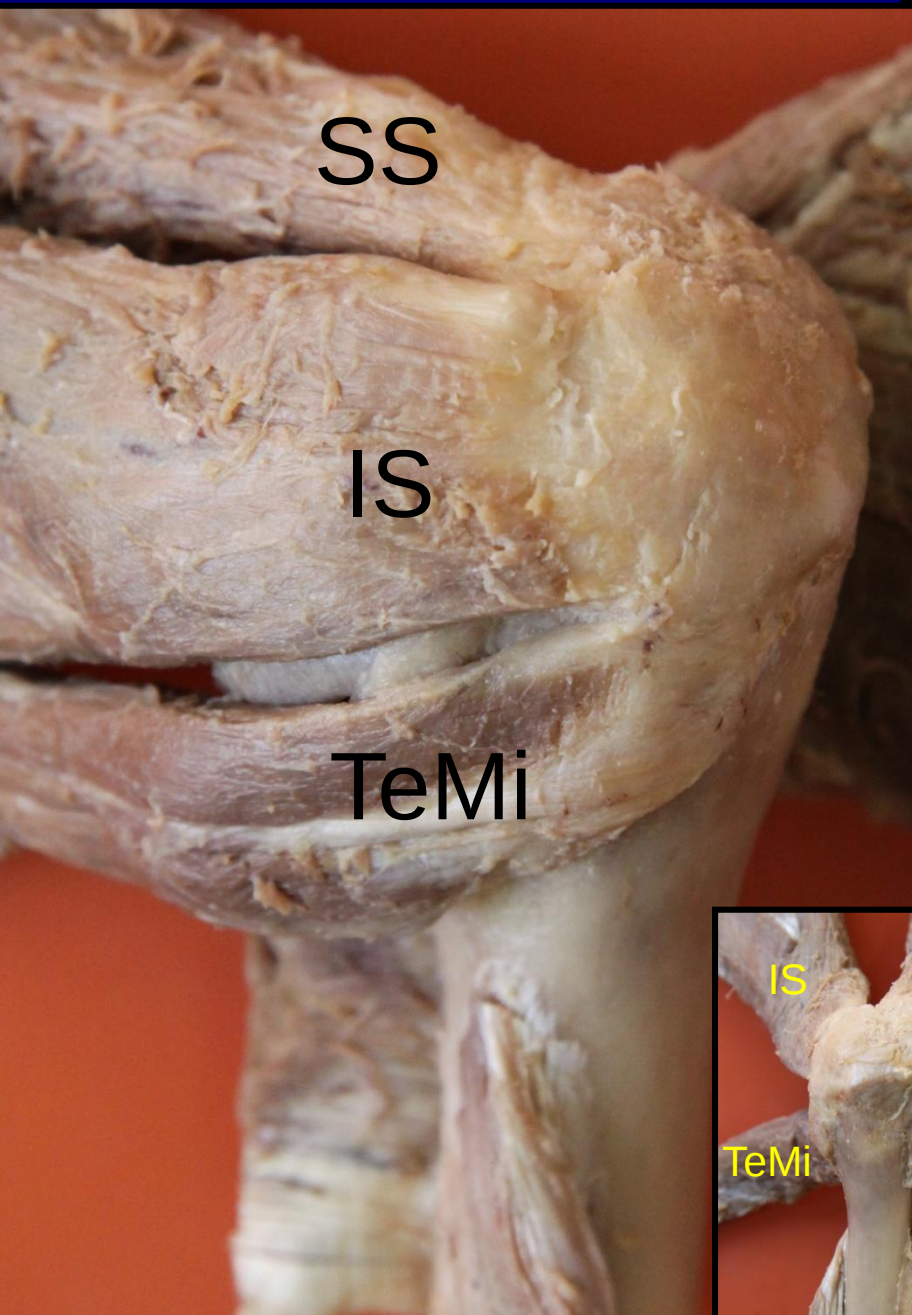

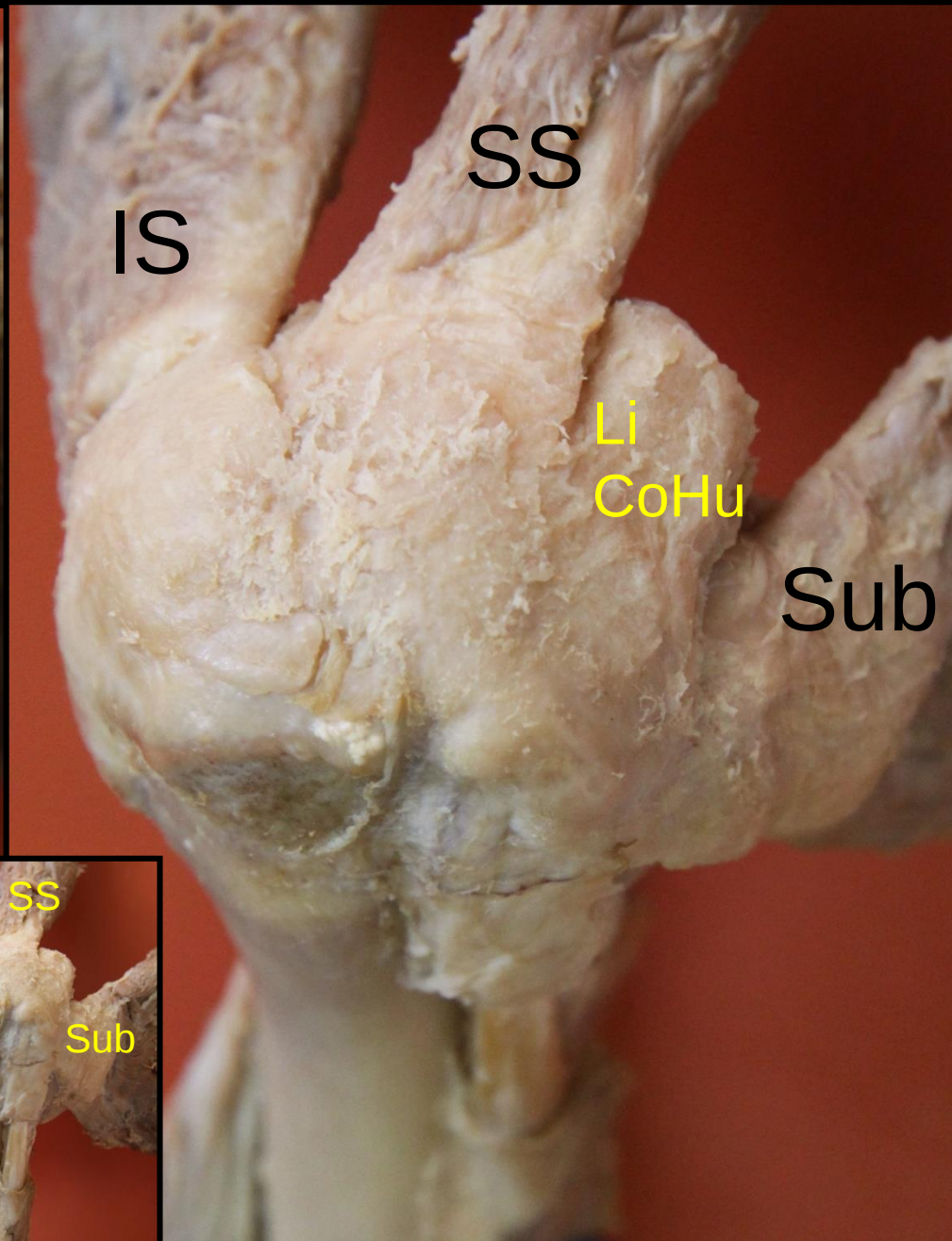

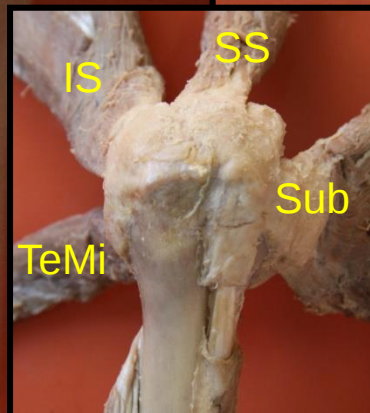

Rotátorová manžeta

Rotátorová manžeta

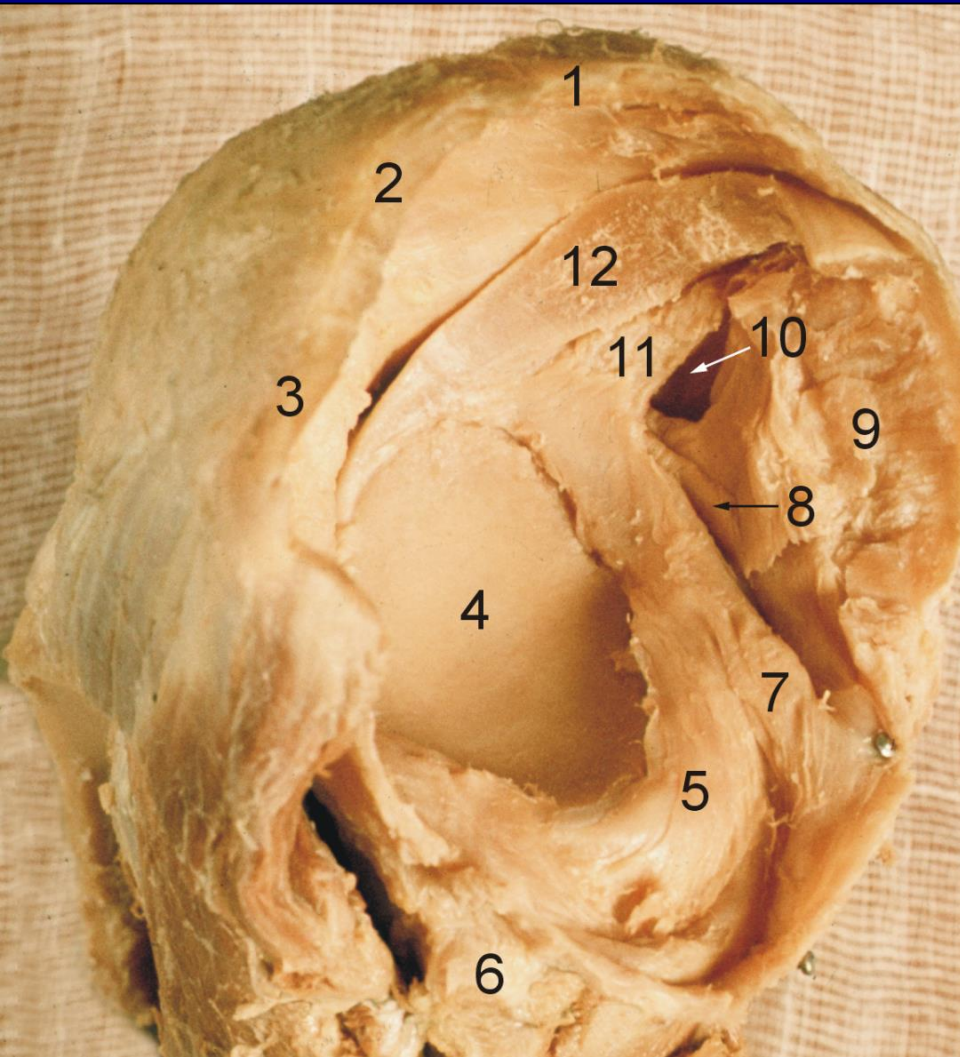

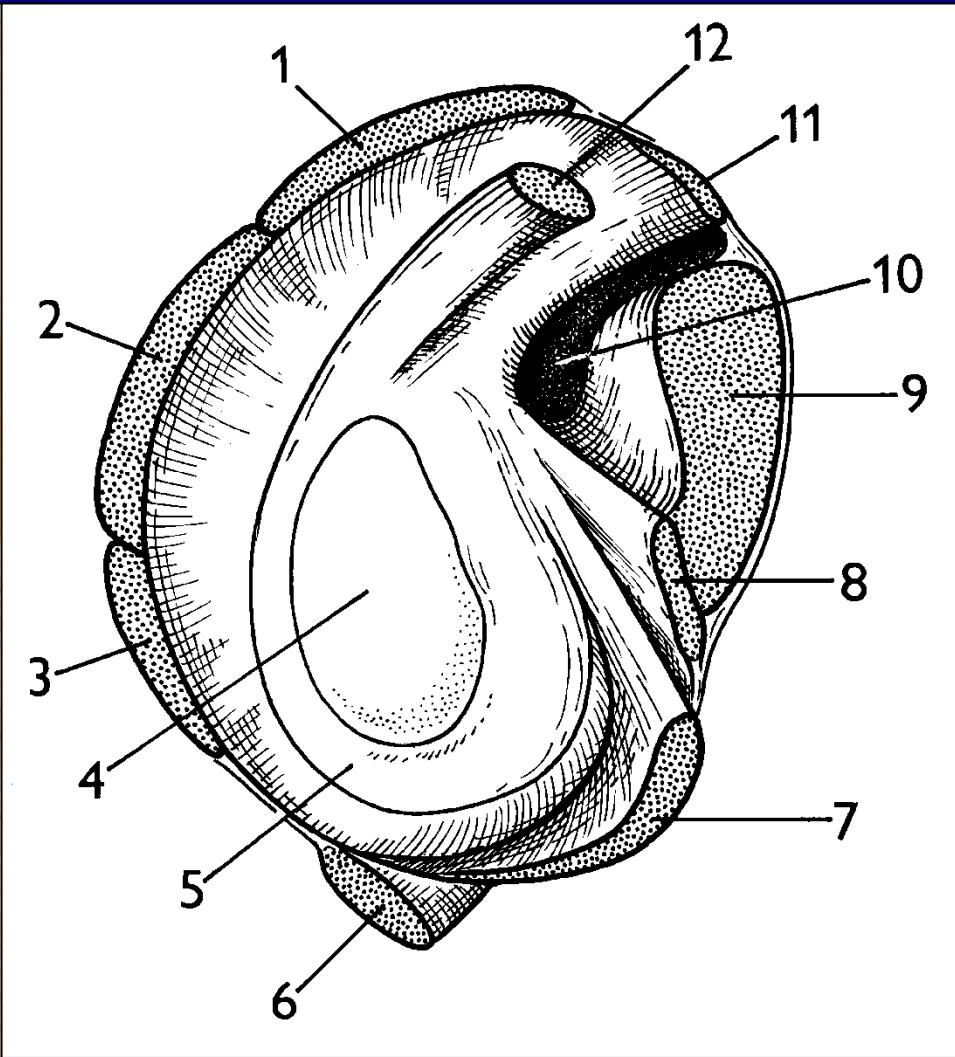

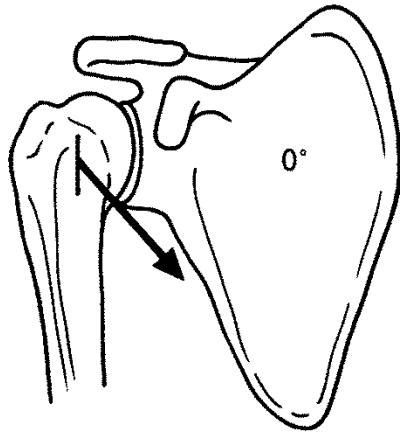

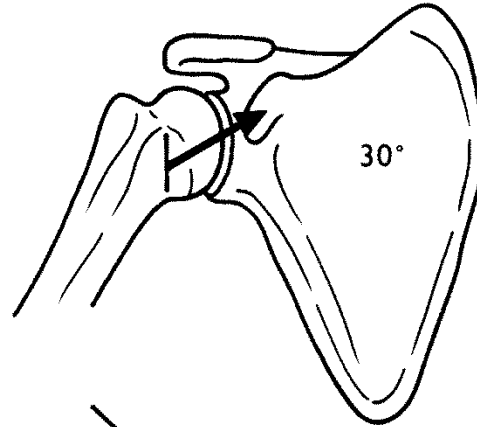

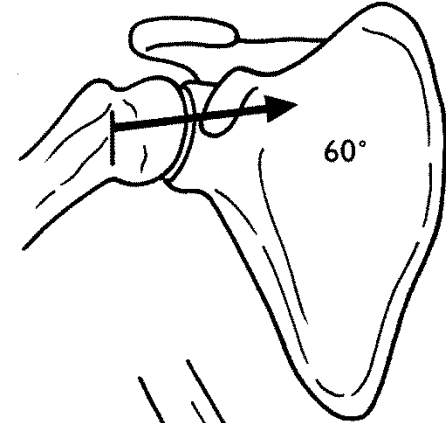

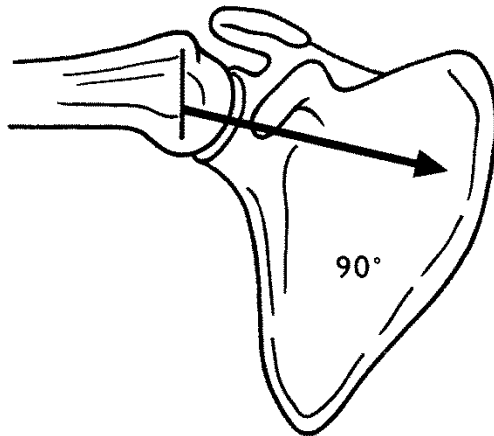

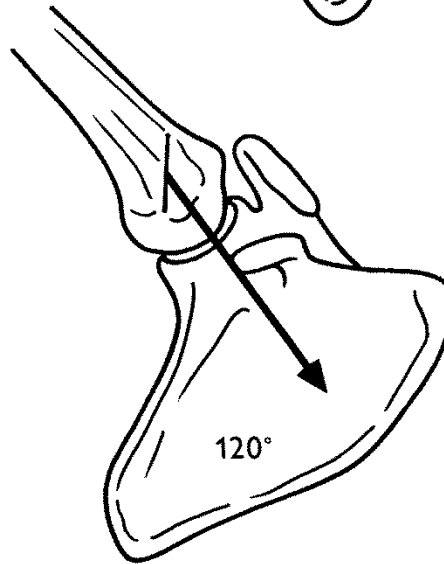

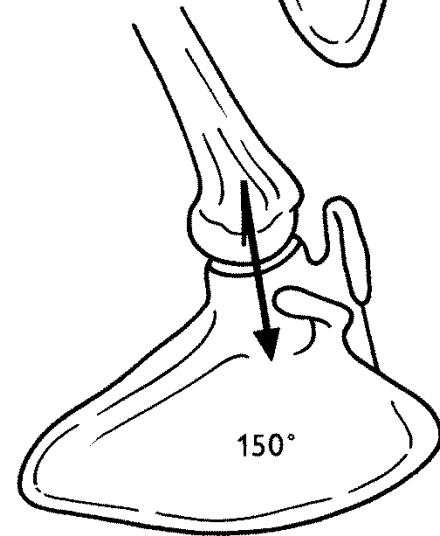

Loketní kloub

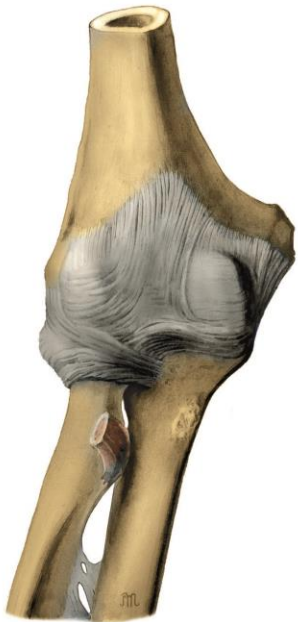

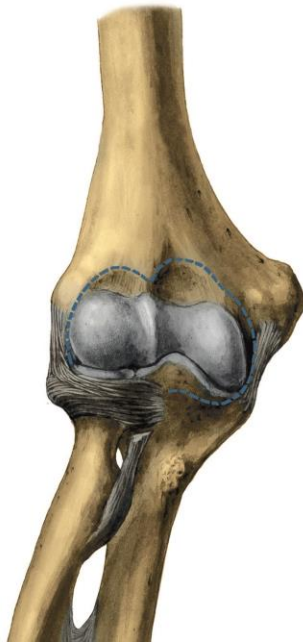

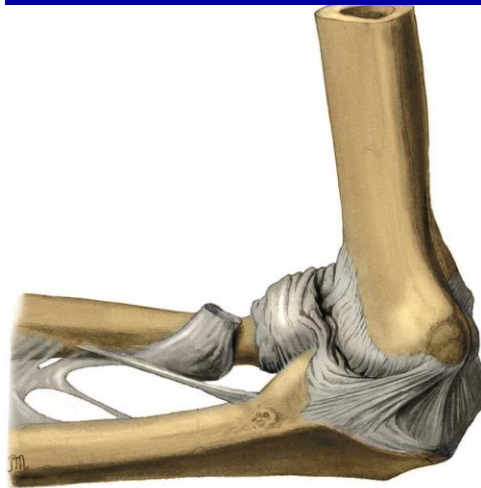

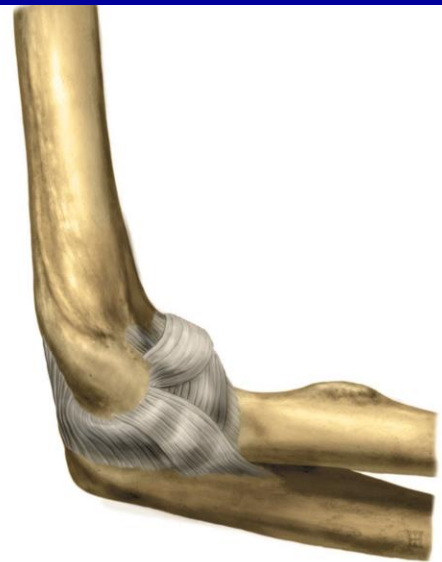

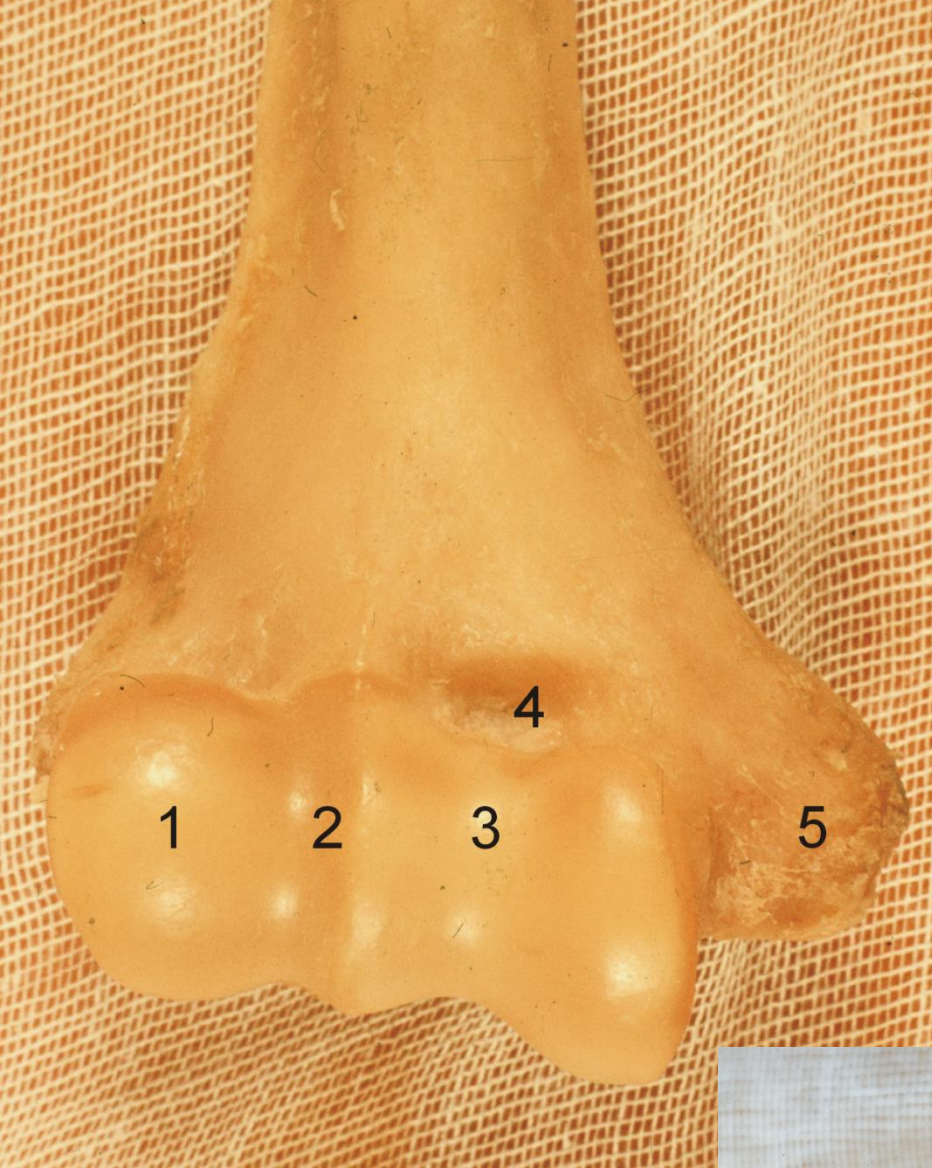

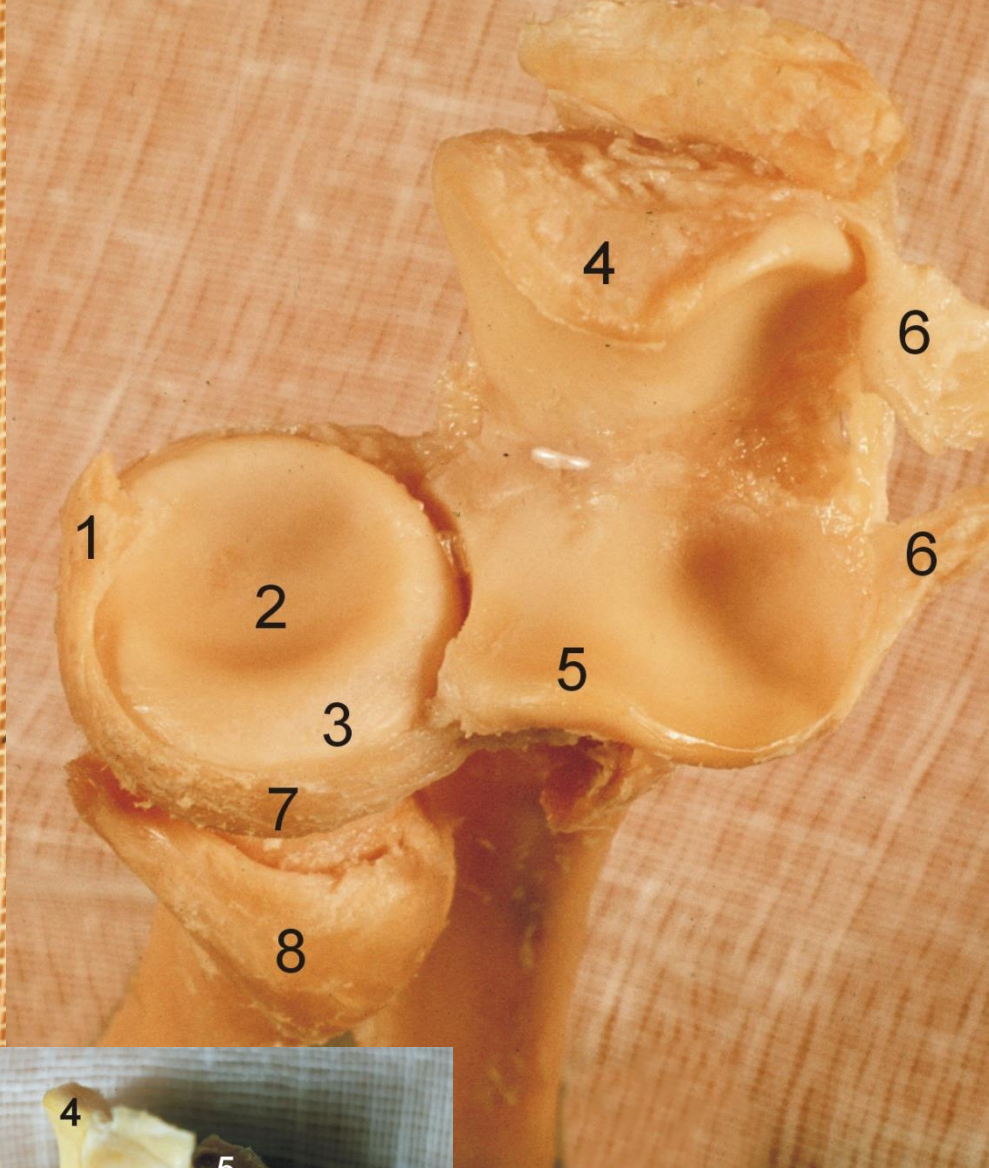

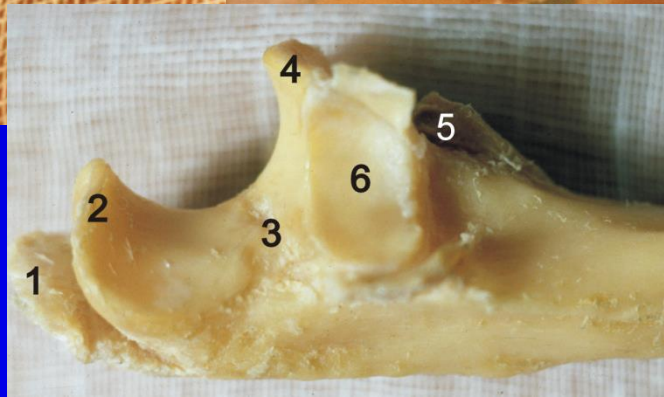

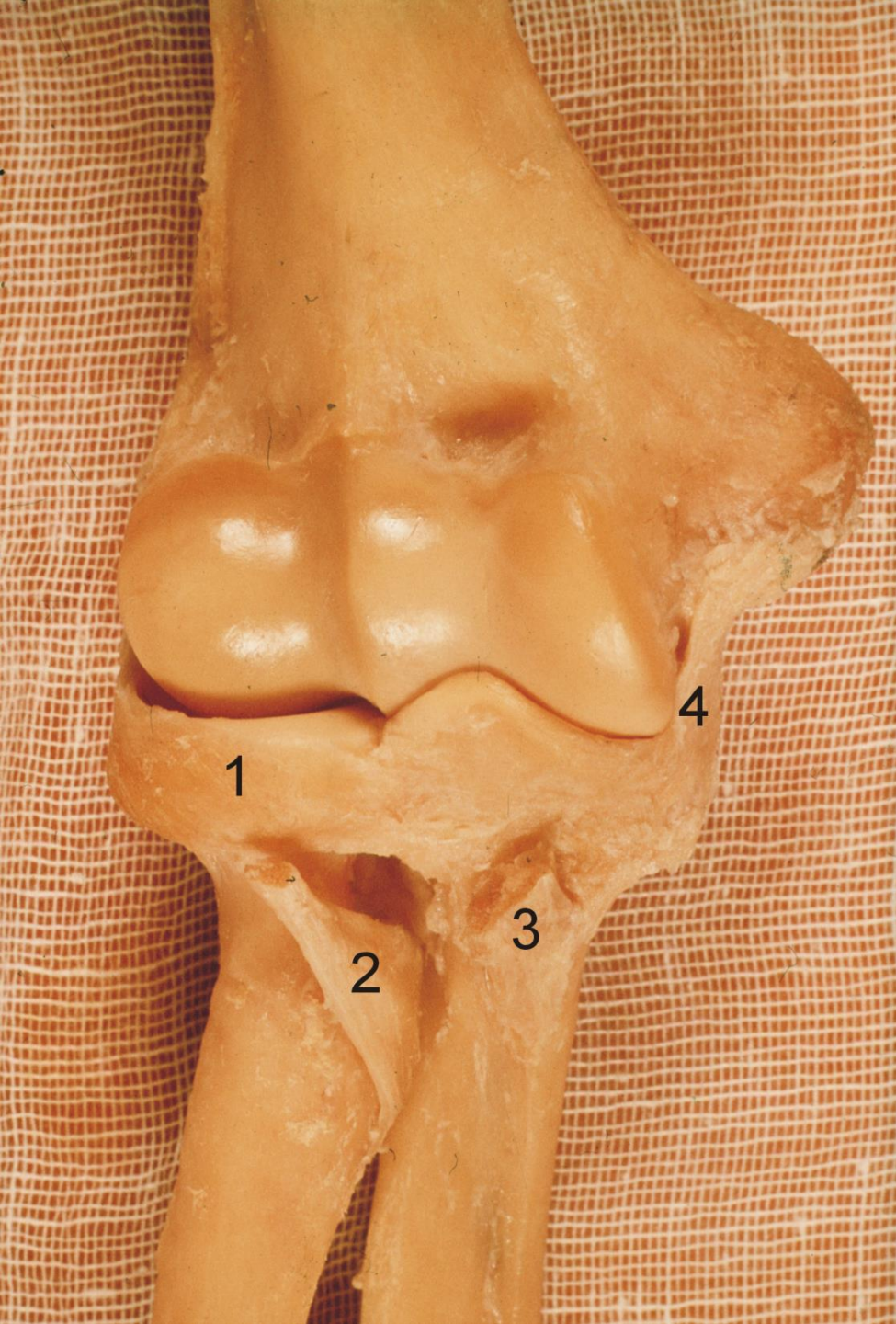

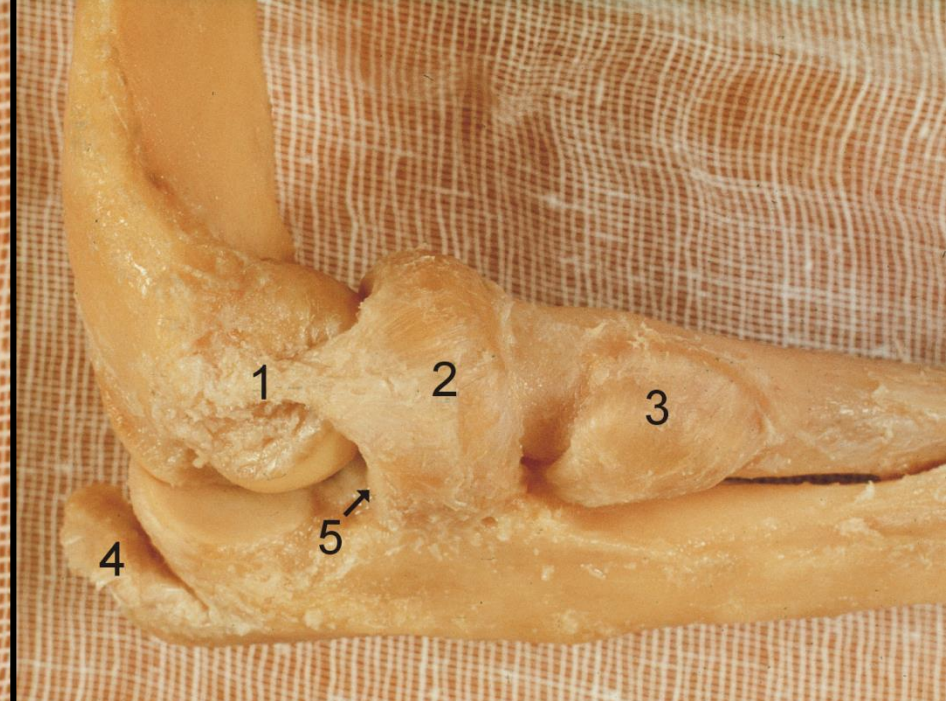

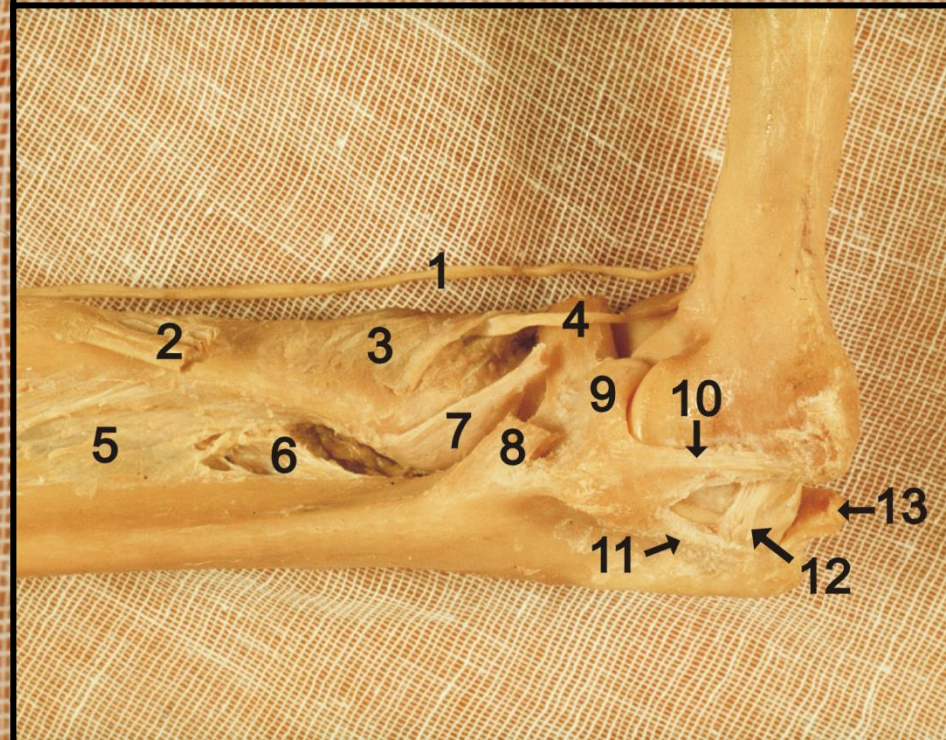

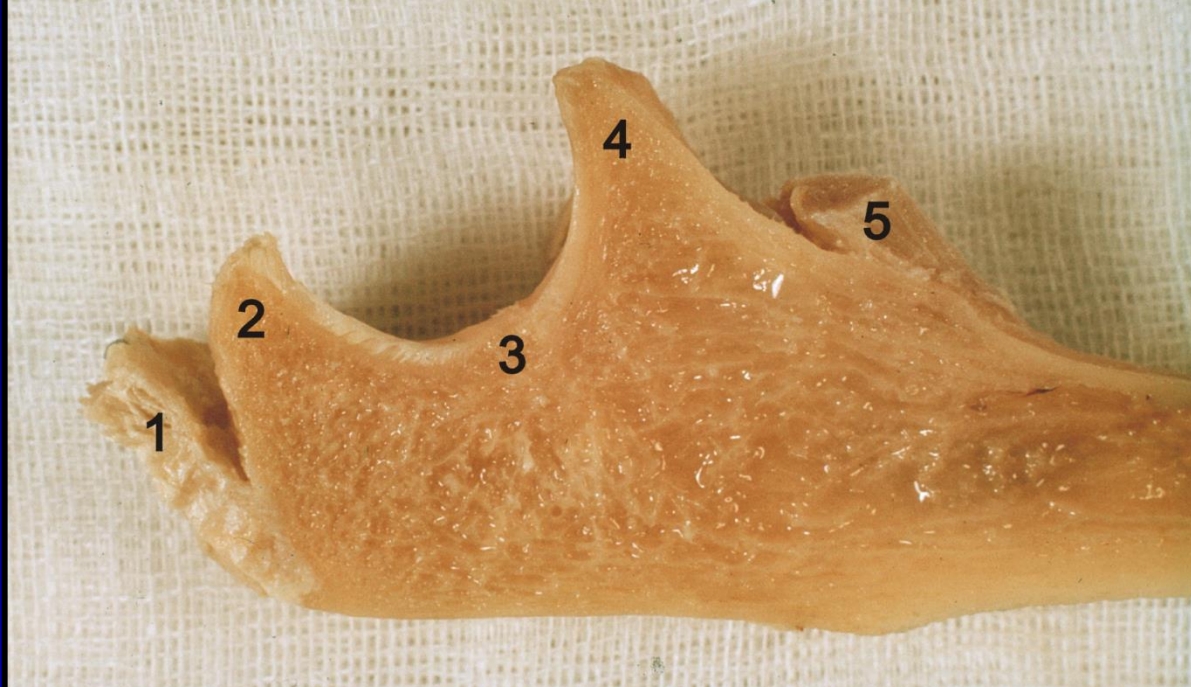

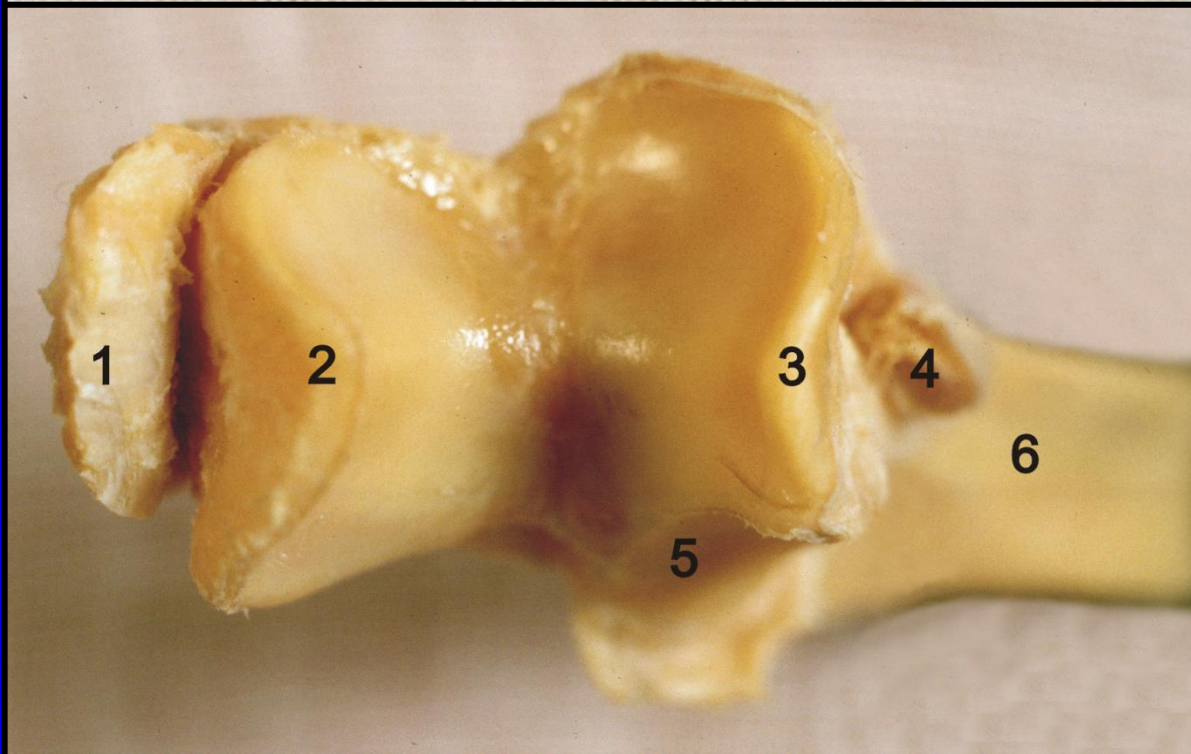

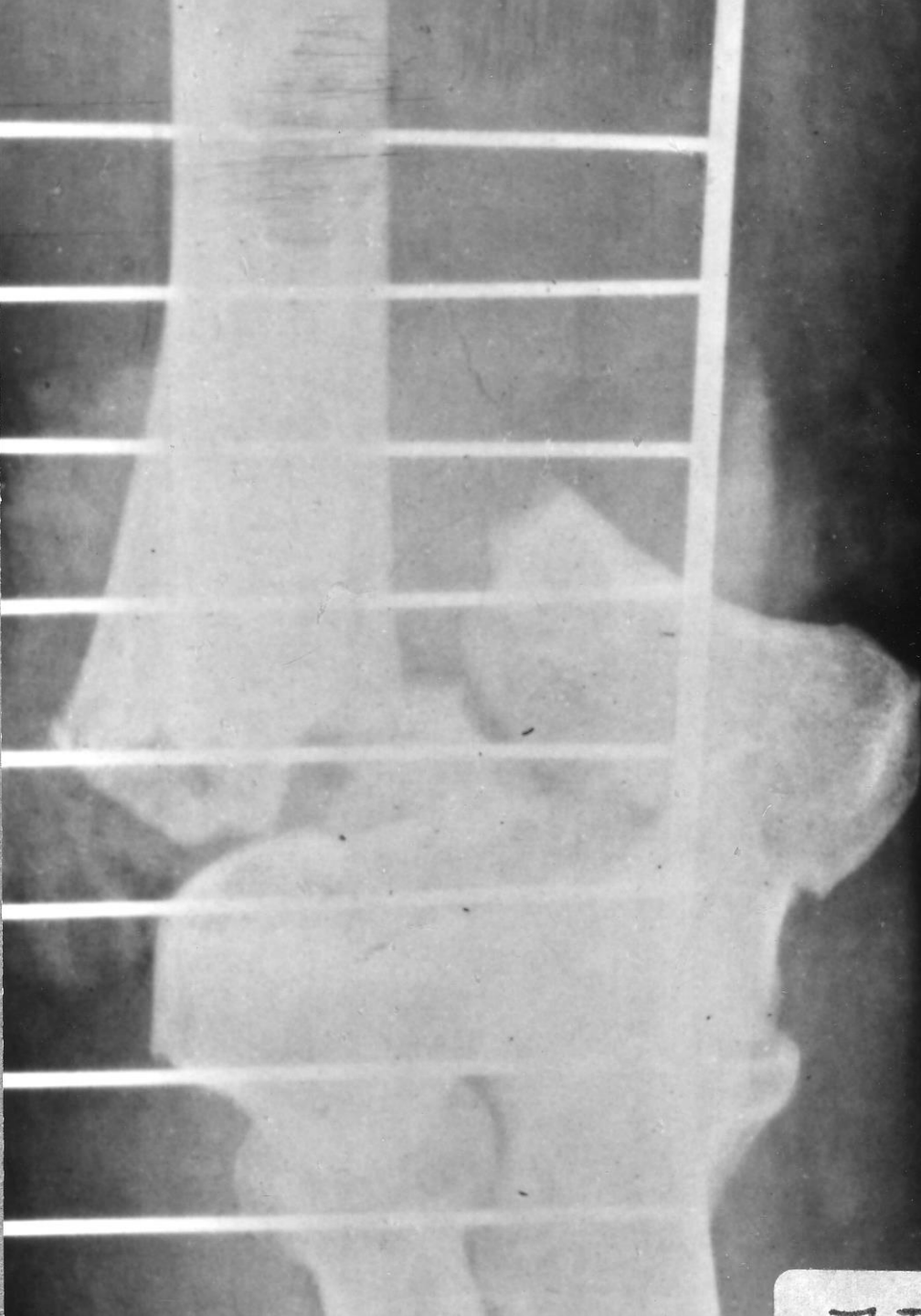

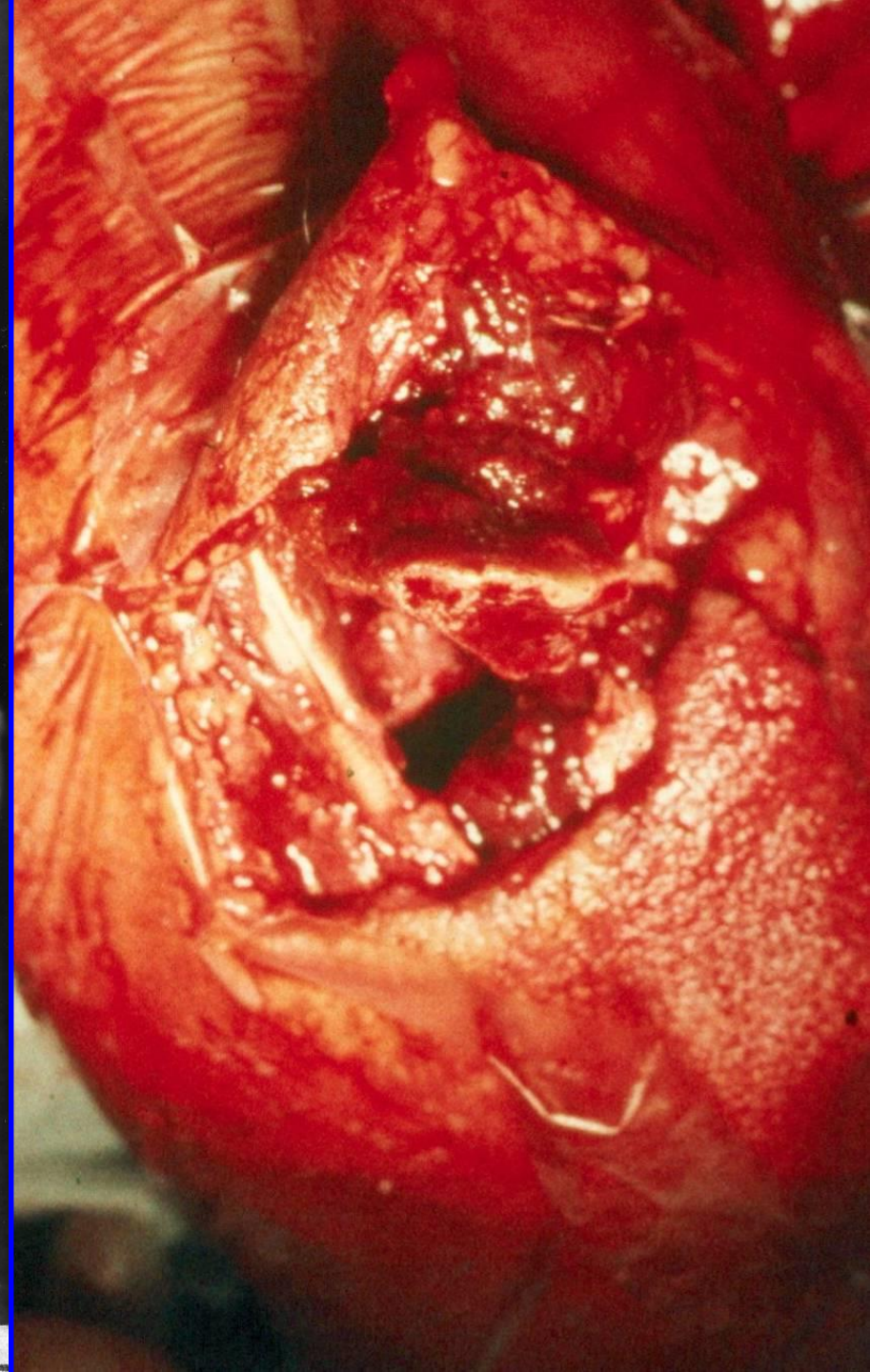

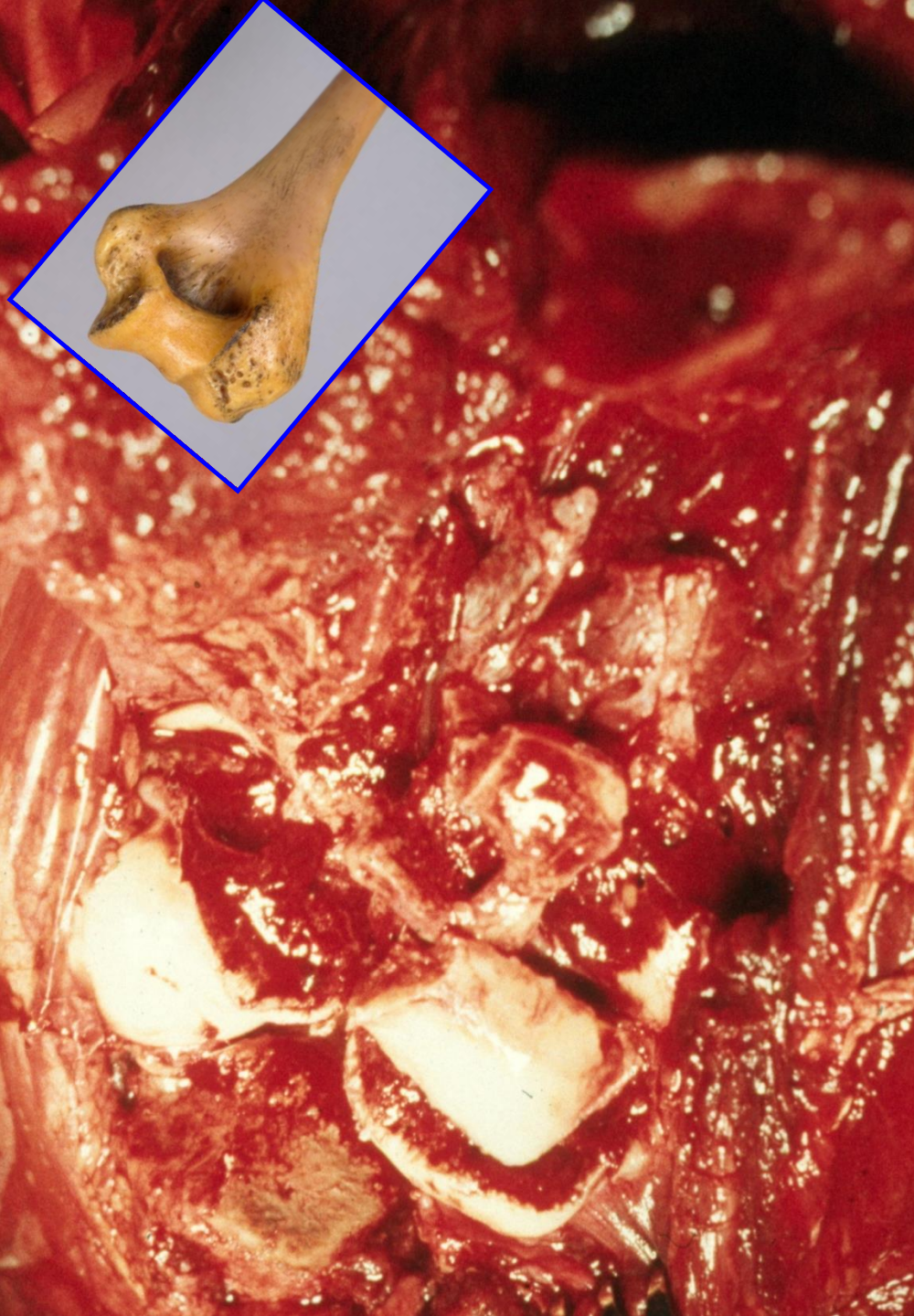

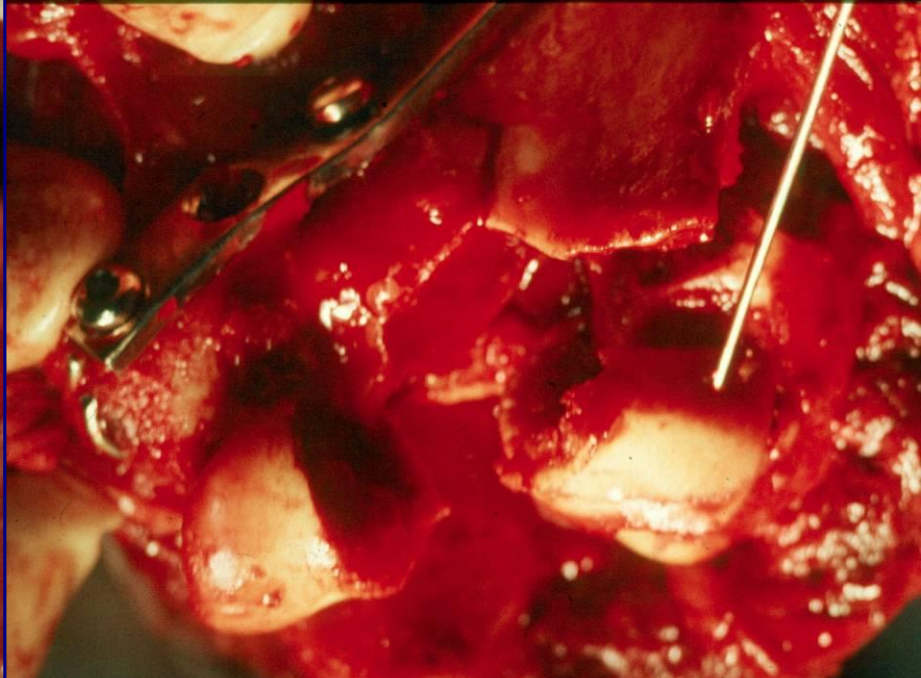

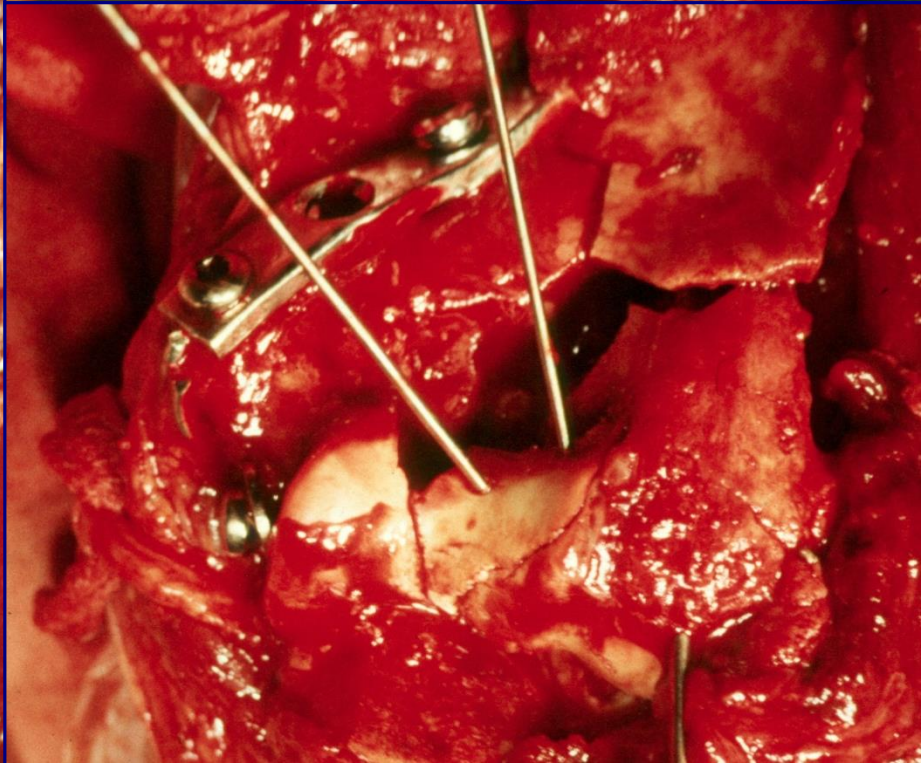

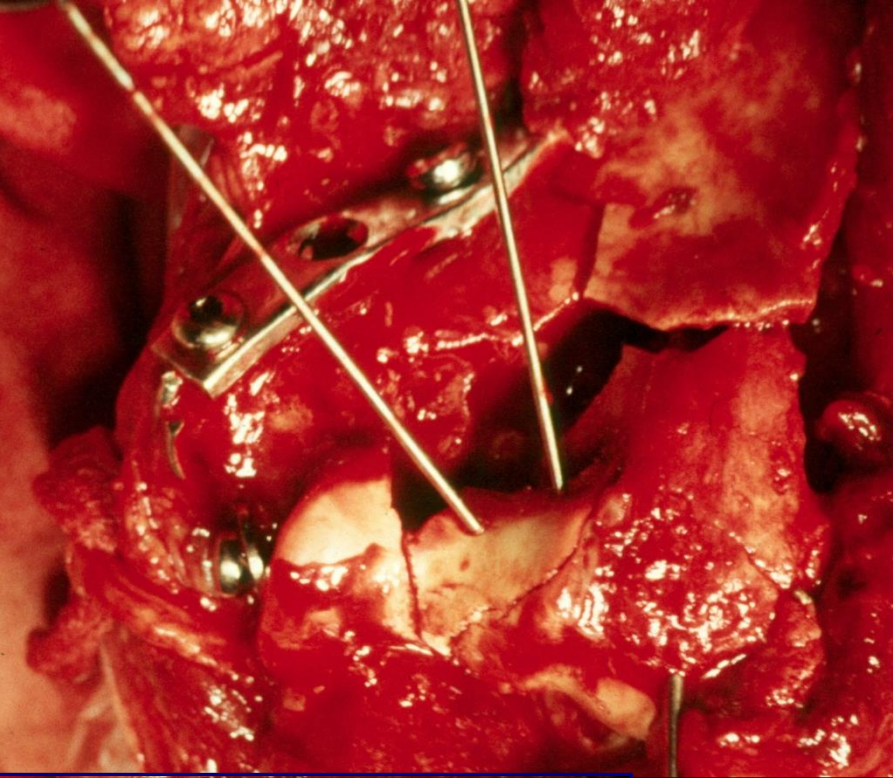

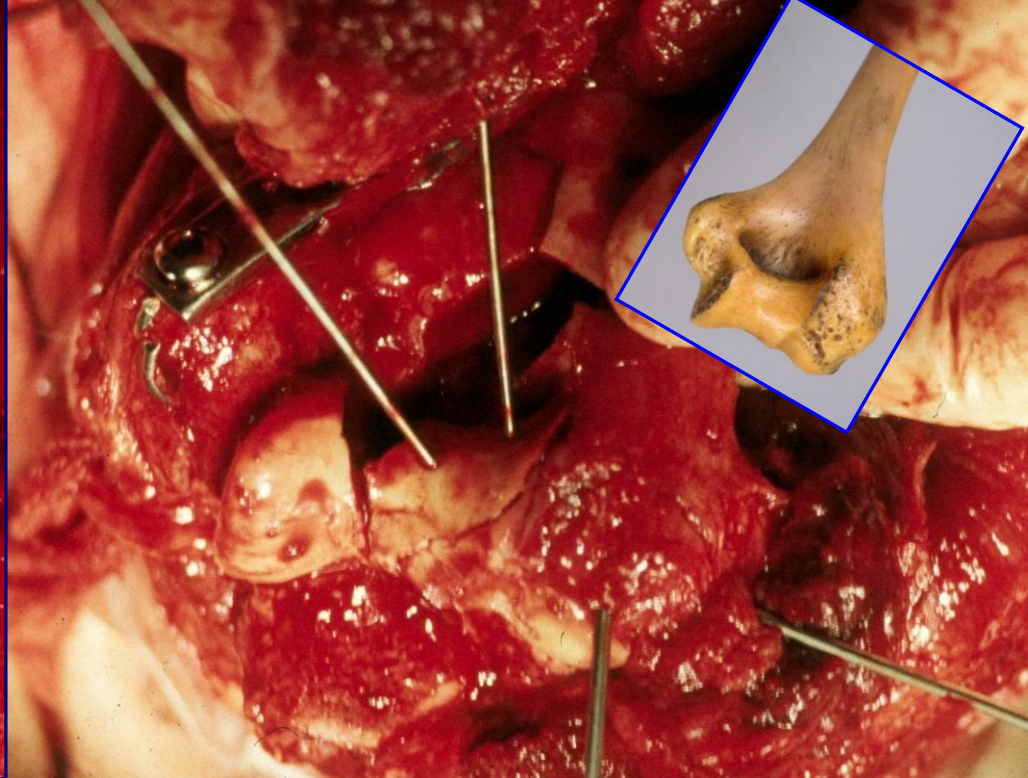

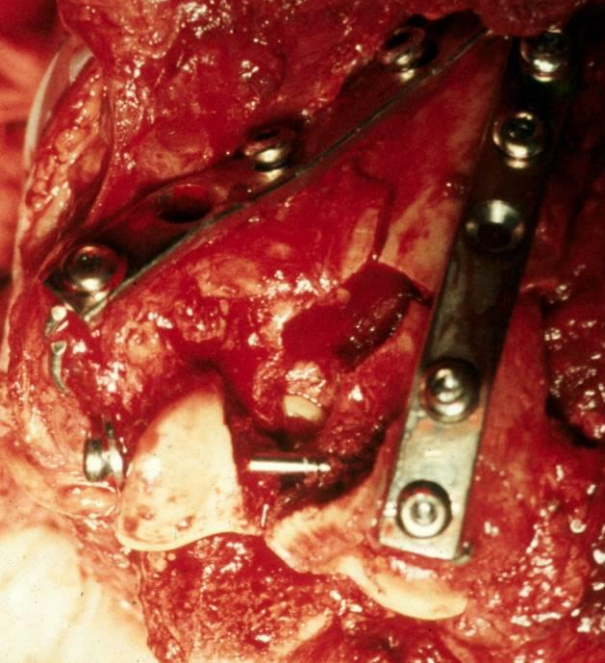

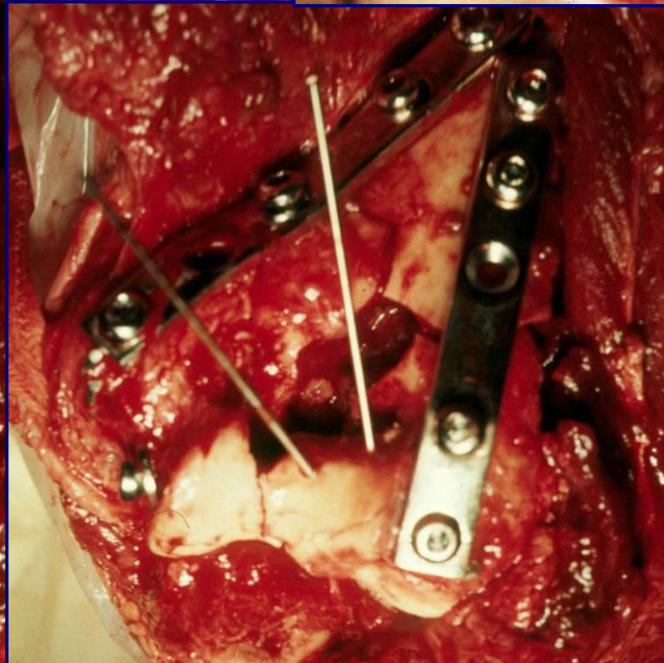

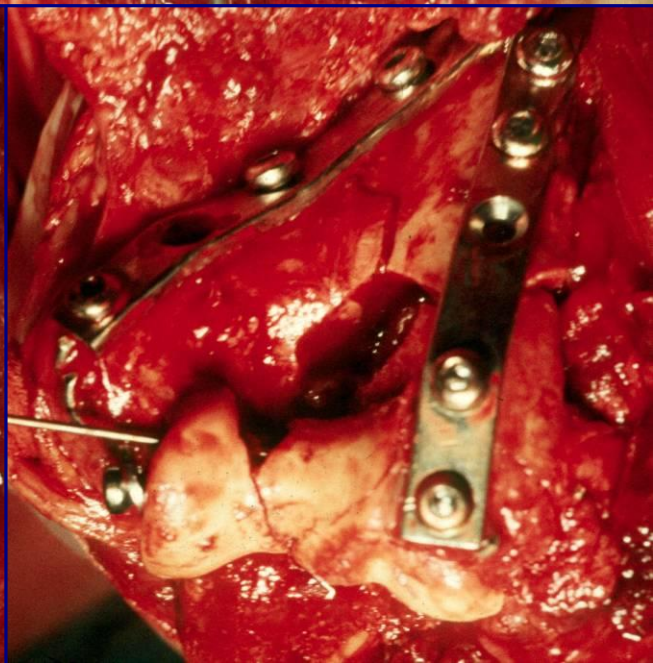

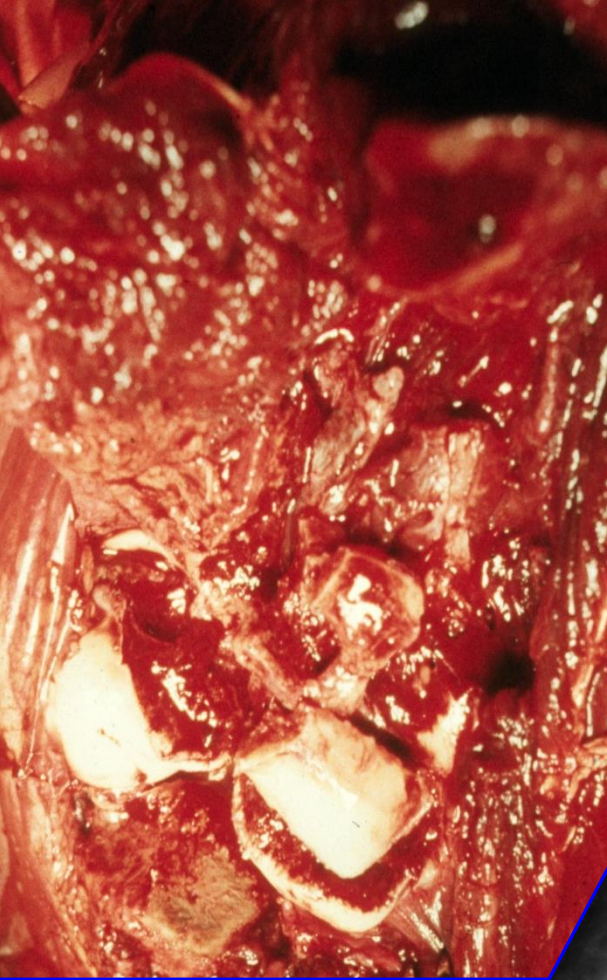

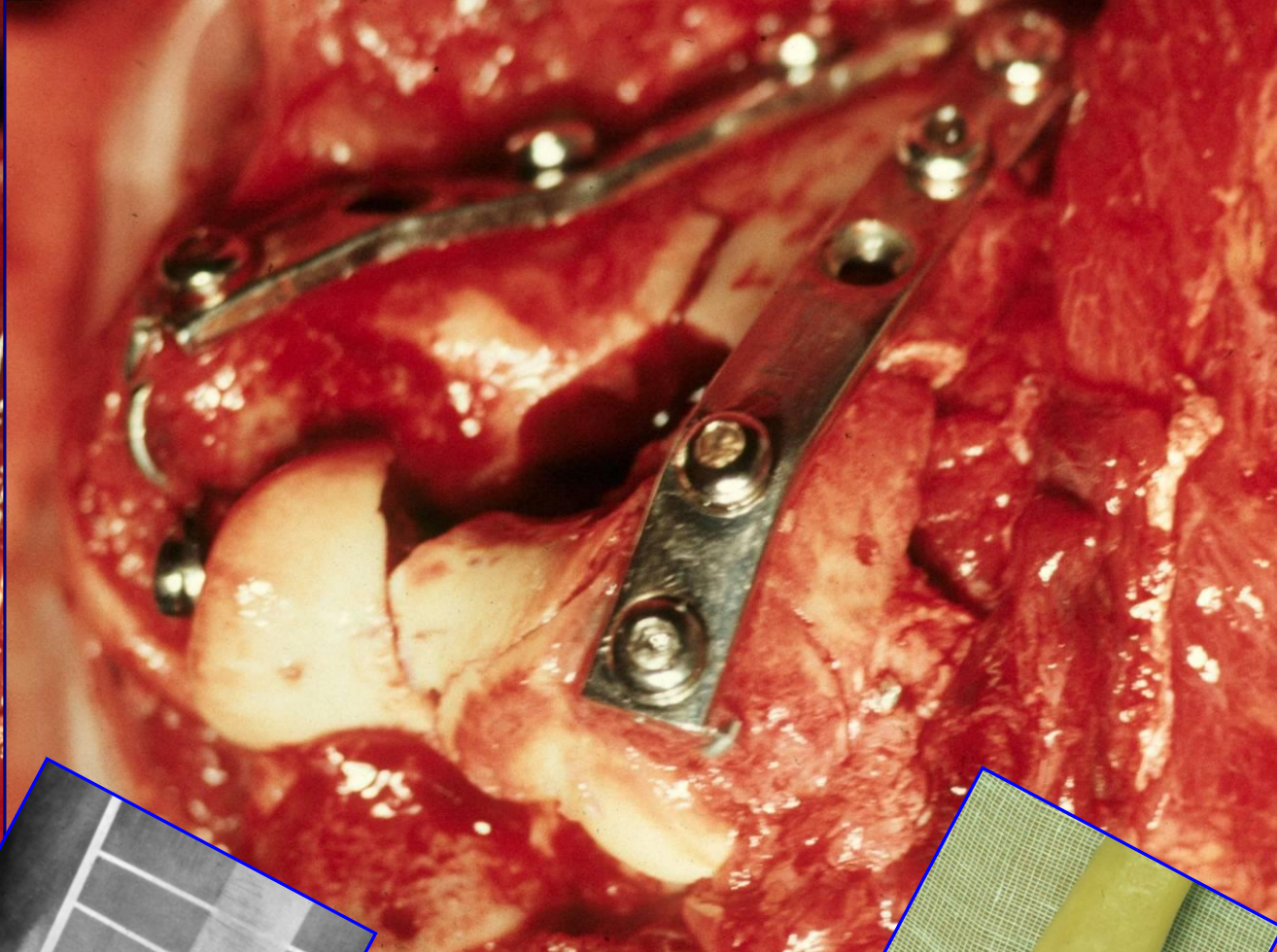

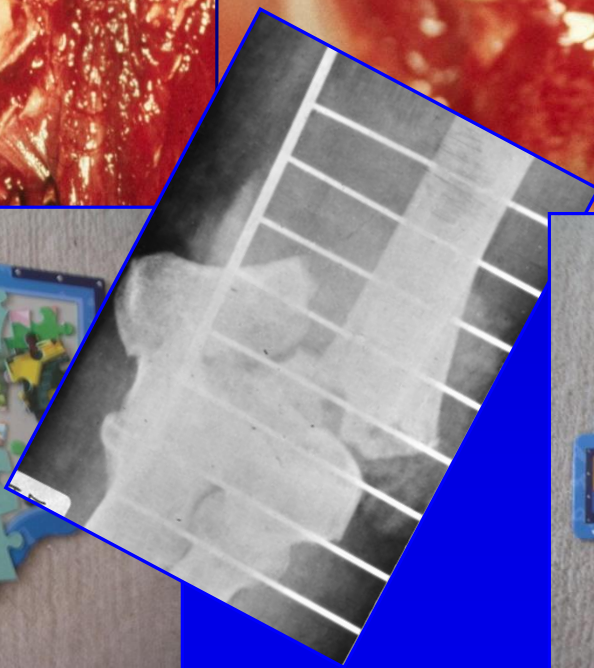

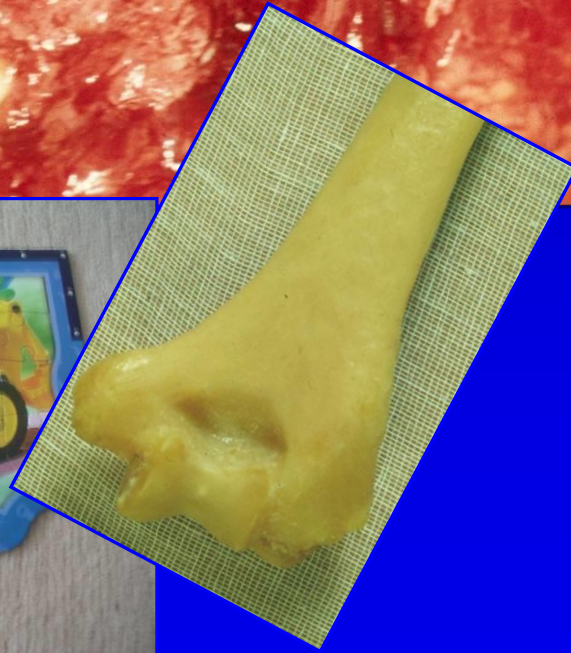

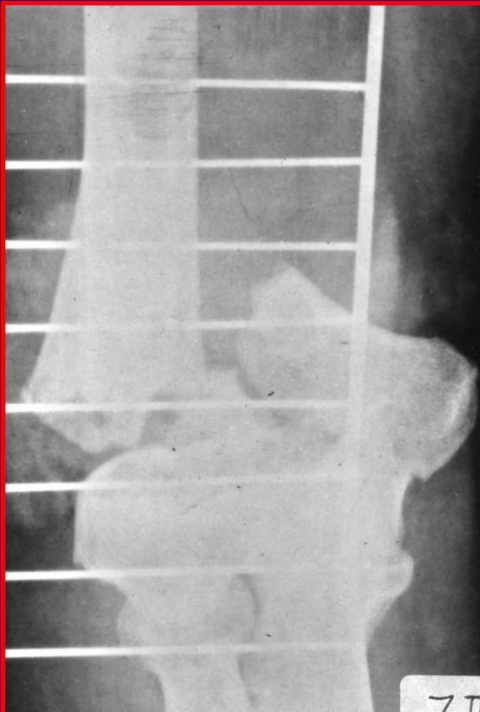

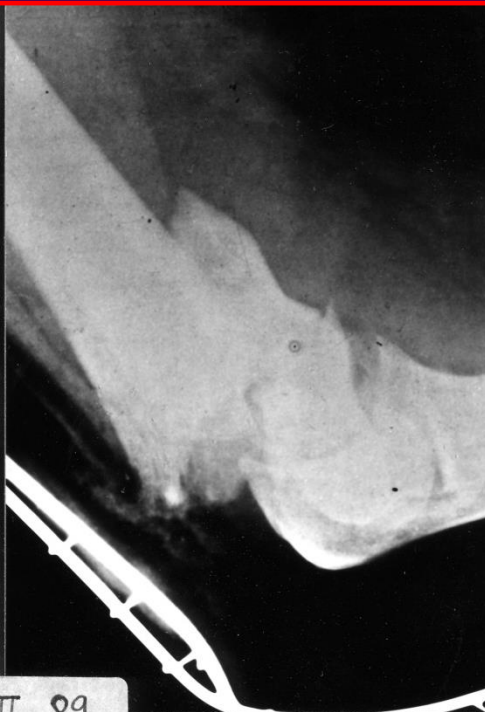

7.III.89



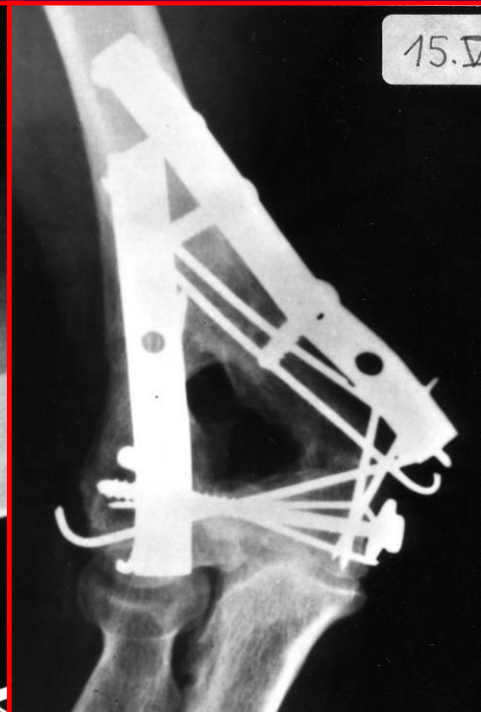

15.VI.90



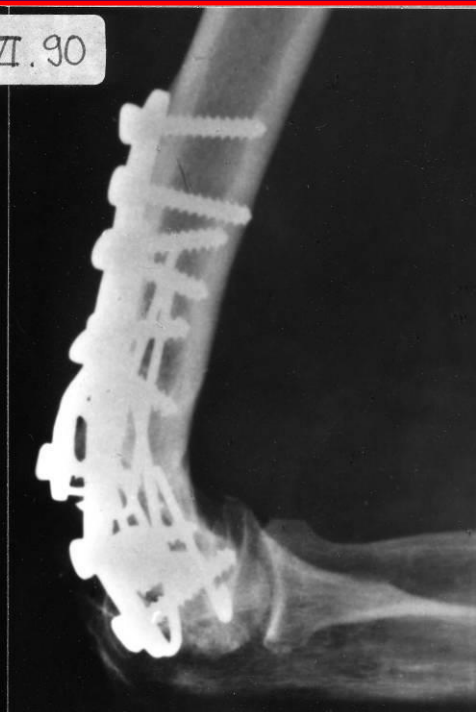

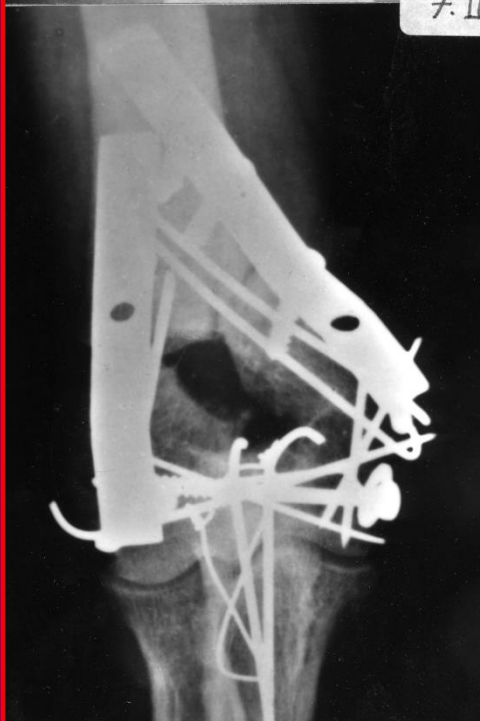

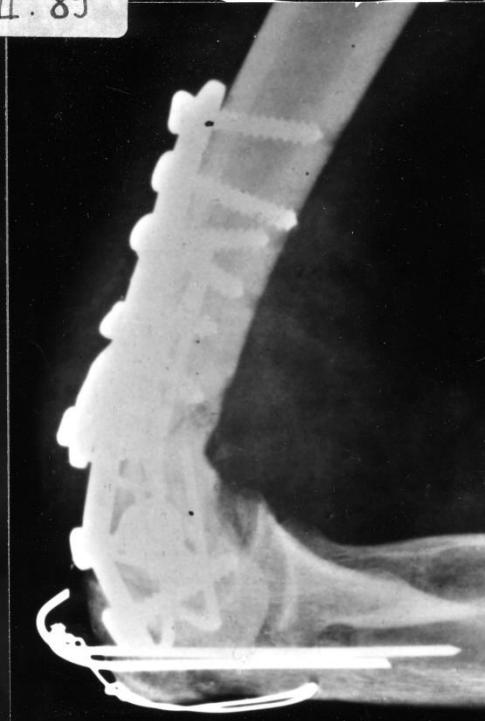

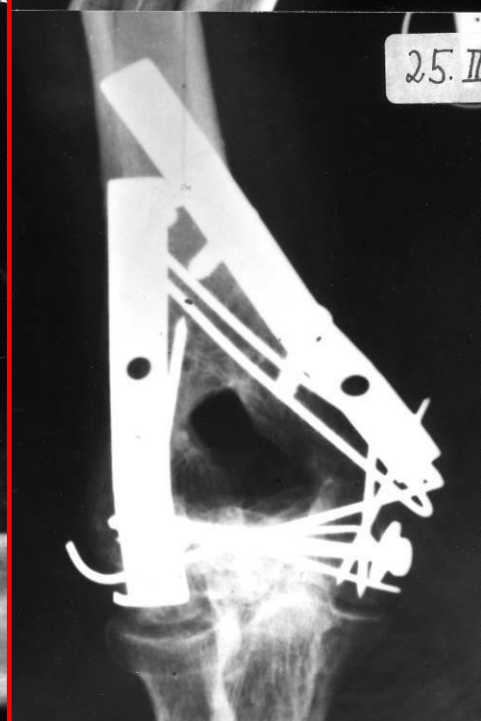

25.III.91





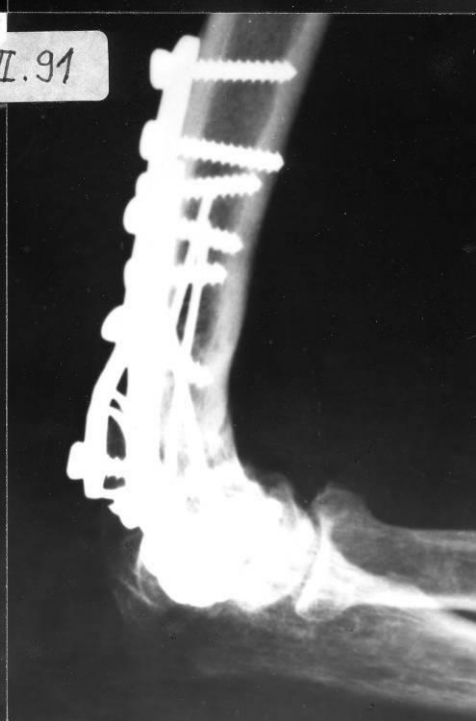

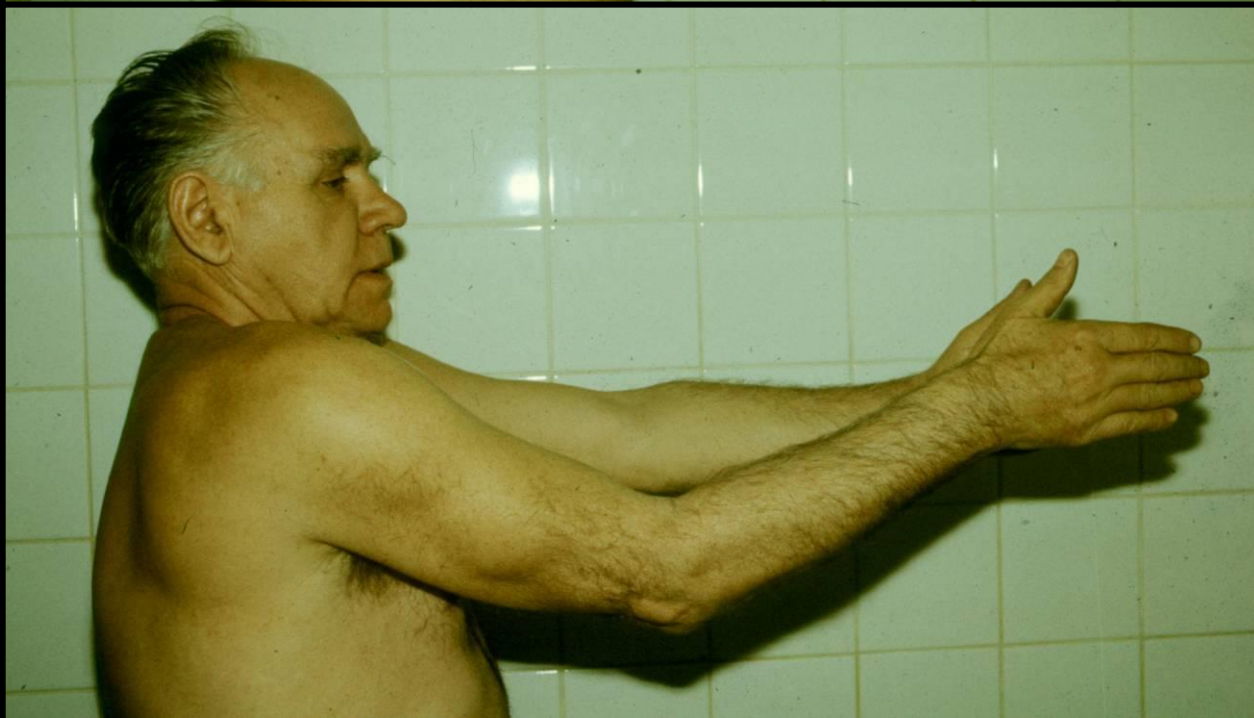

Klouby zápěstí

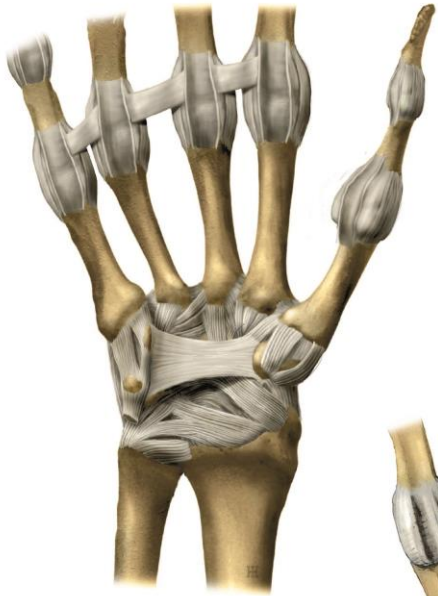

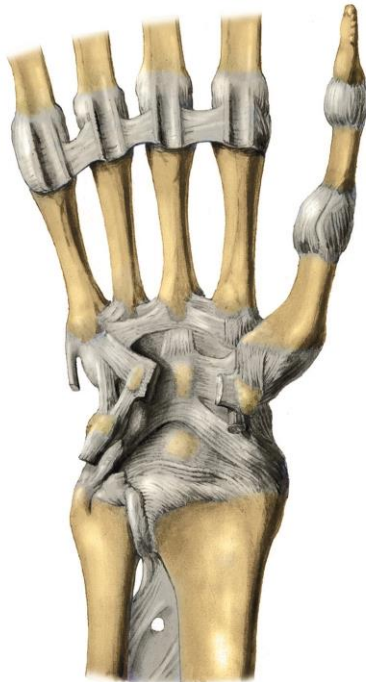

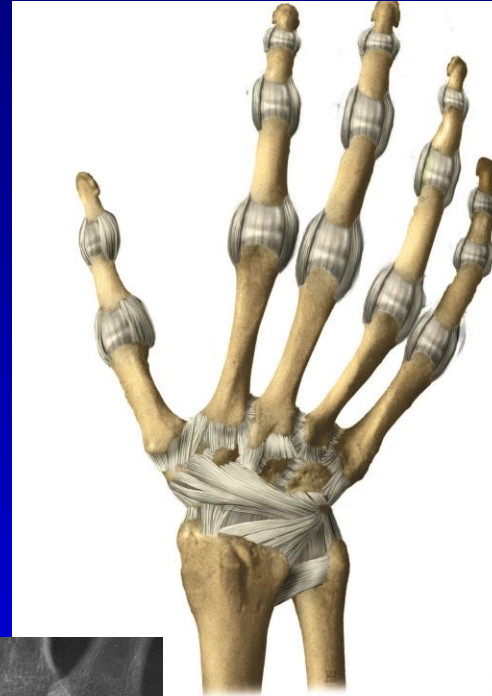

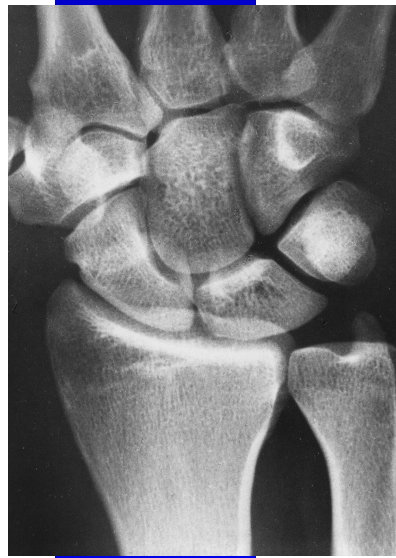

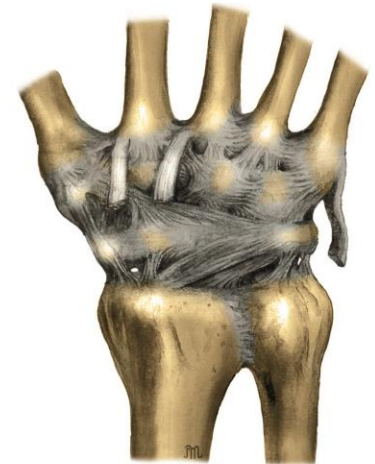

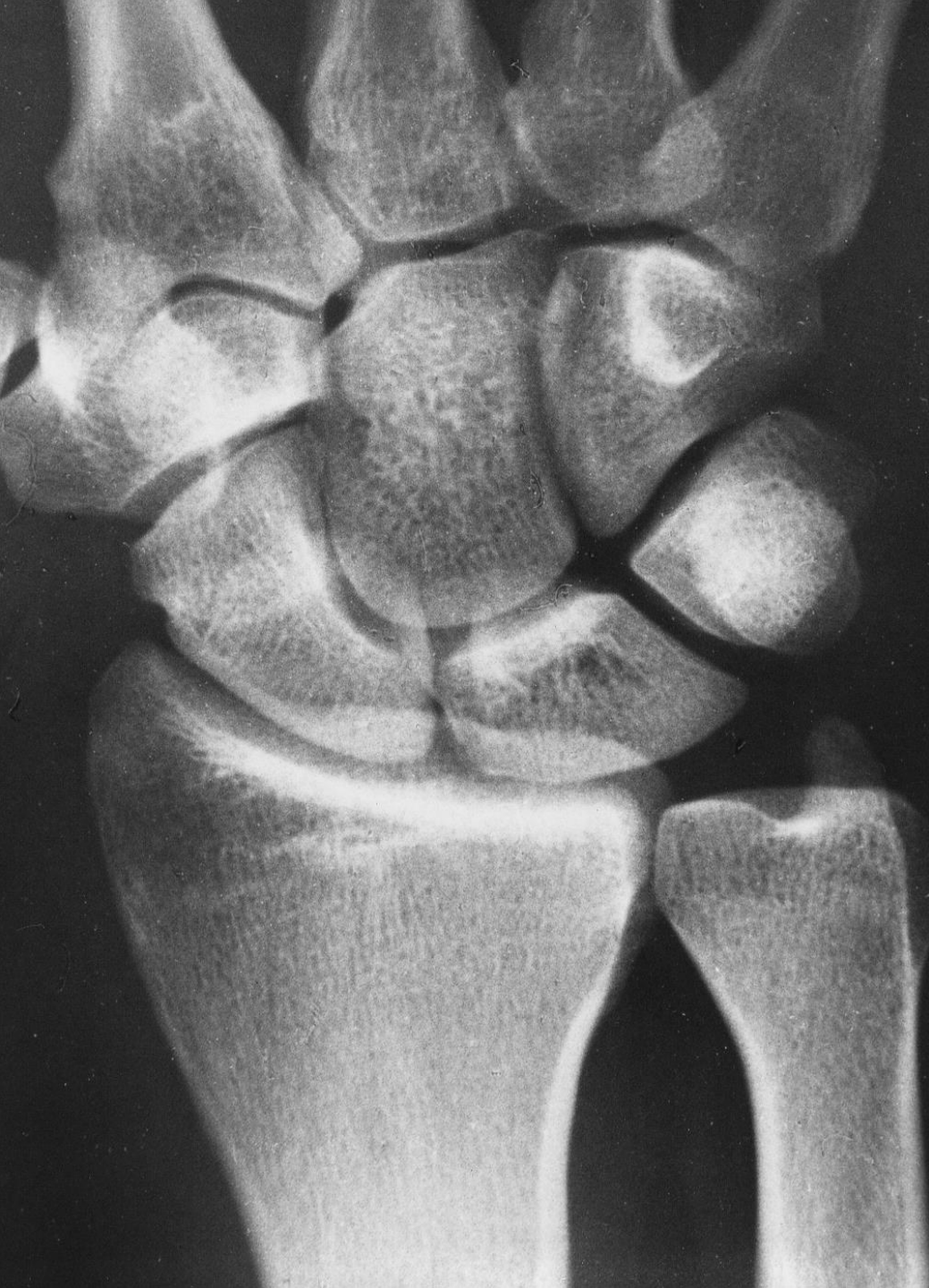

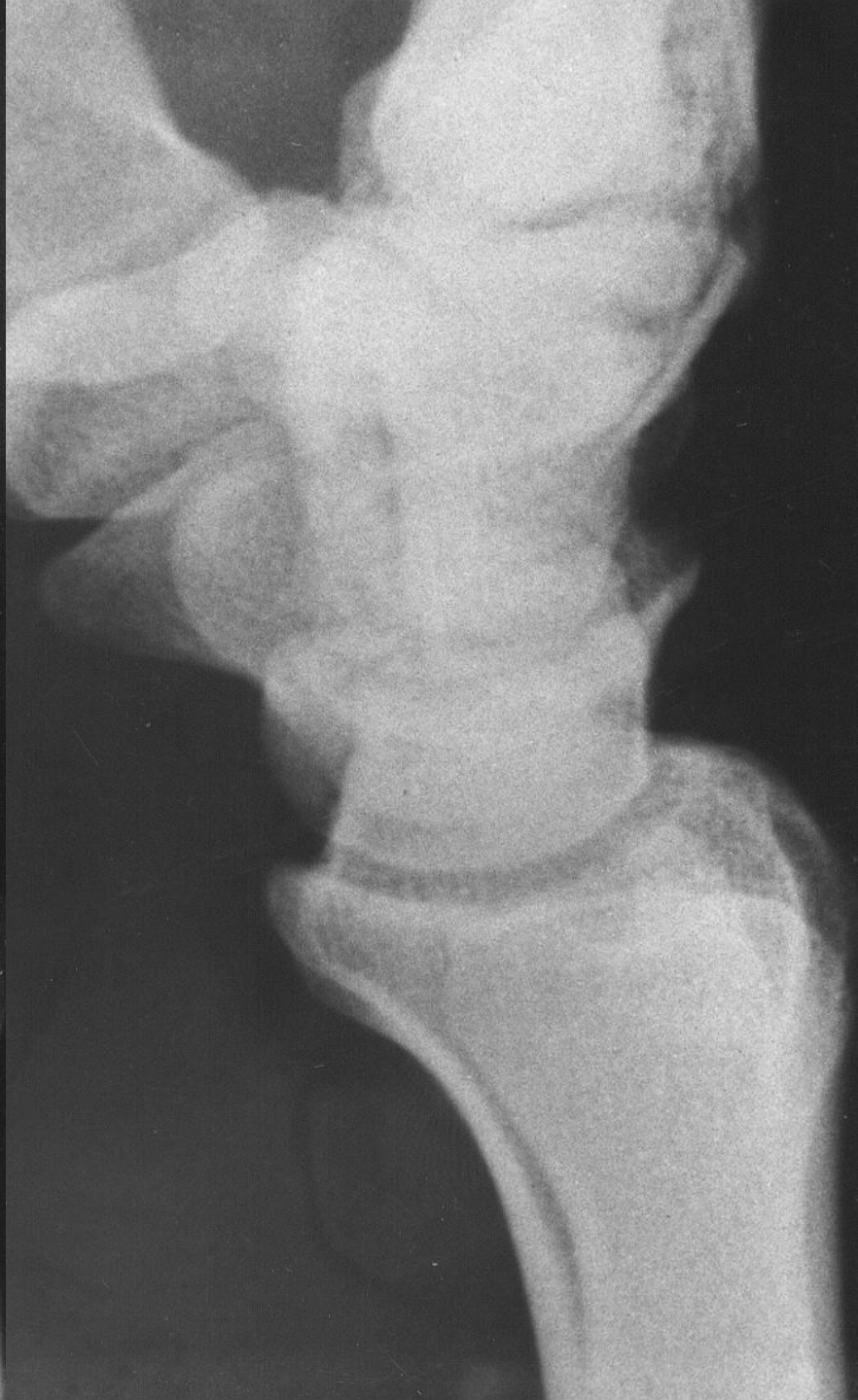

Klouby karpu

- **Distální R-U kloub**
- **Radio-karpální kloub**
- **Medio-karpální kloub**
- **Karpo-metakarpální kloub**

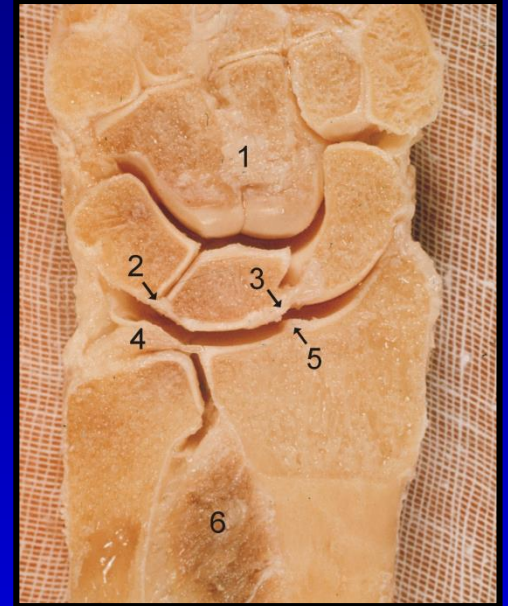

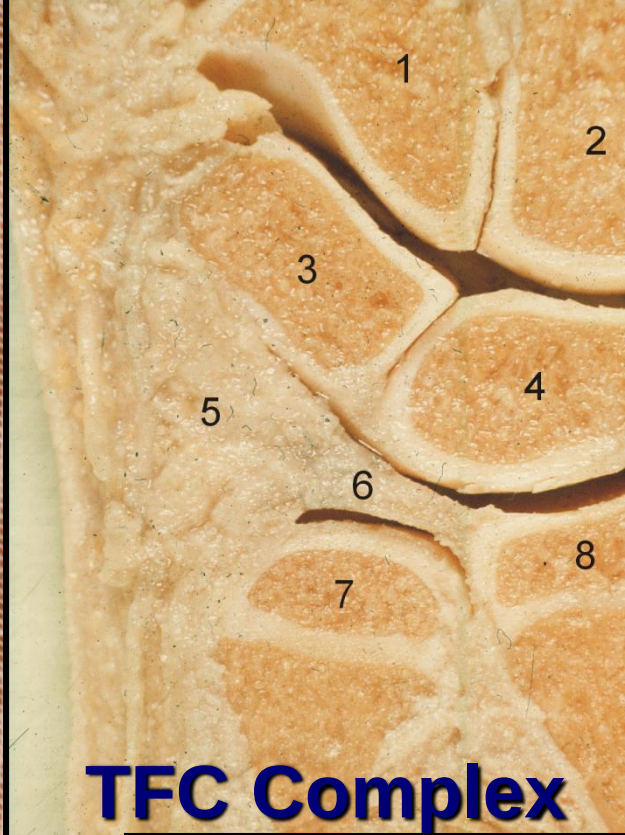

TFC Complex



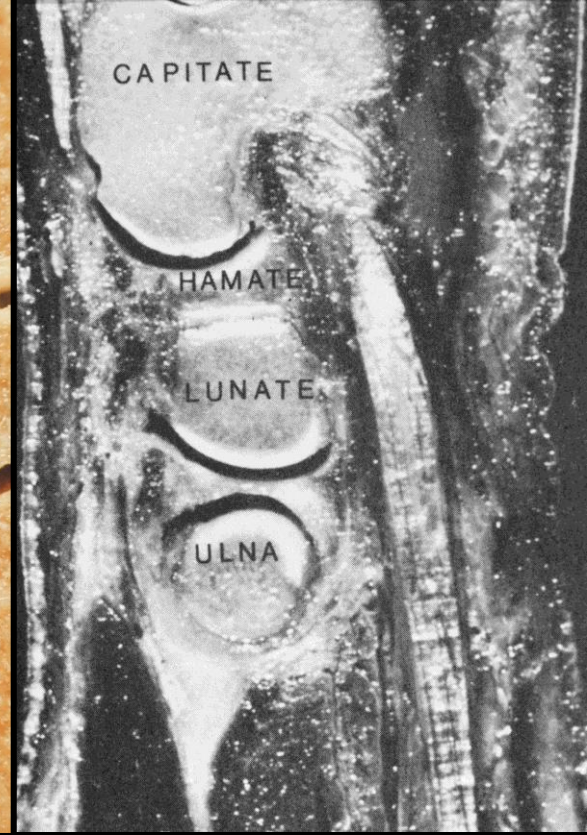

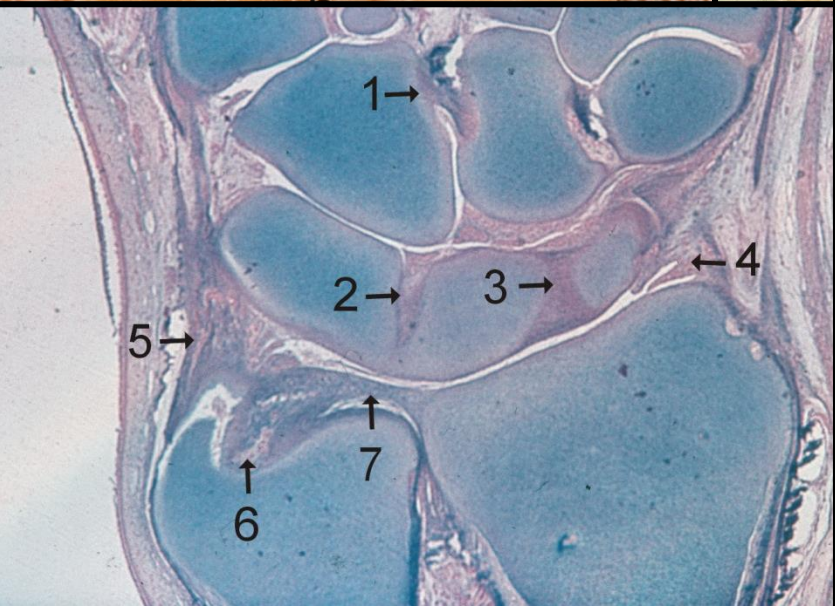

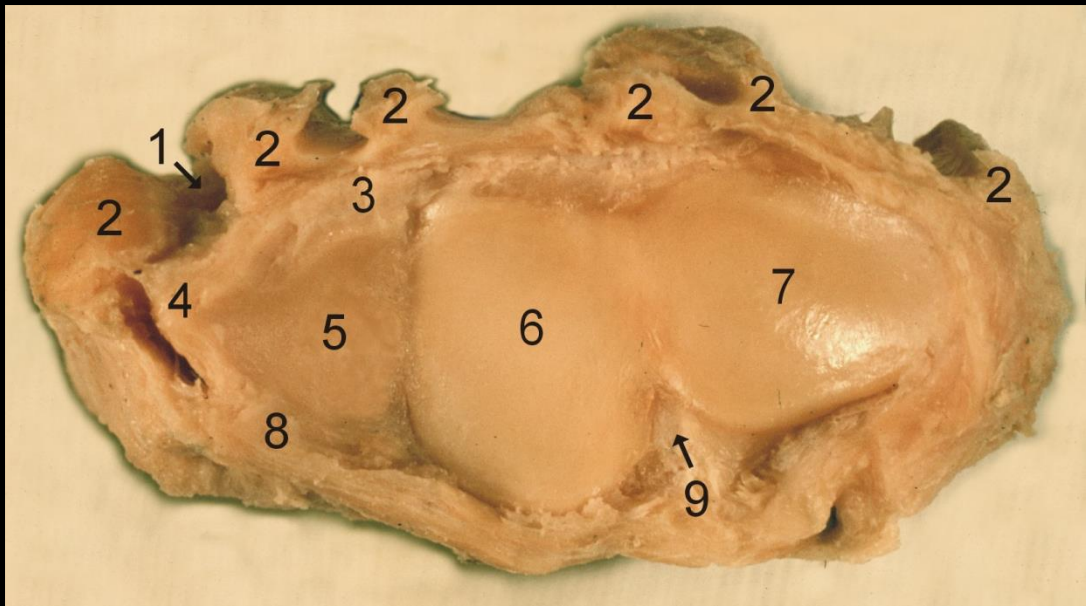

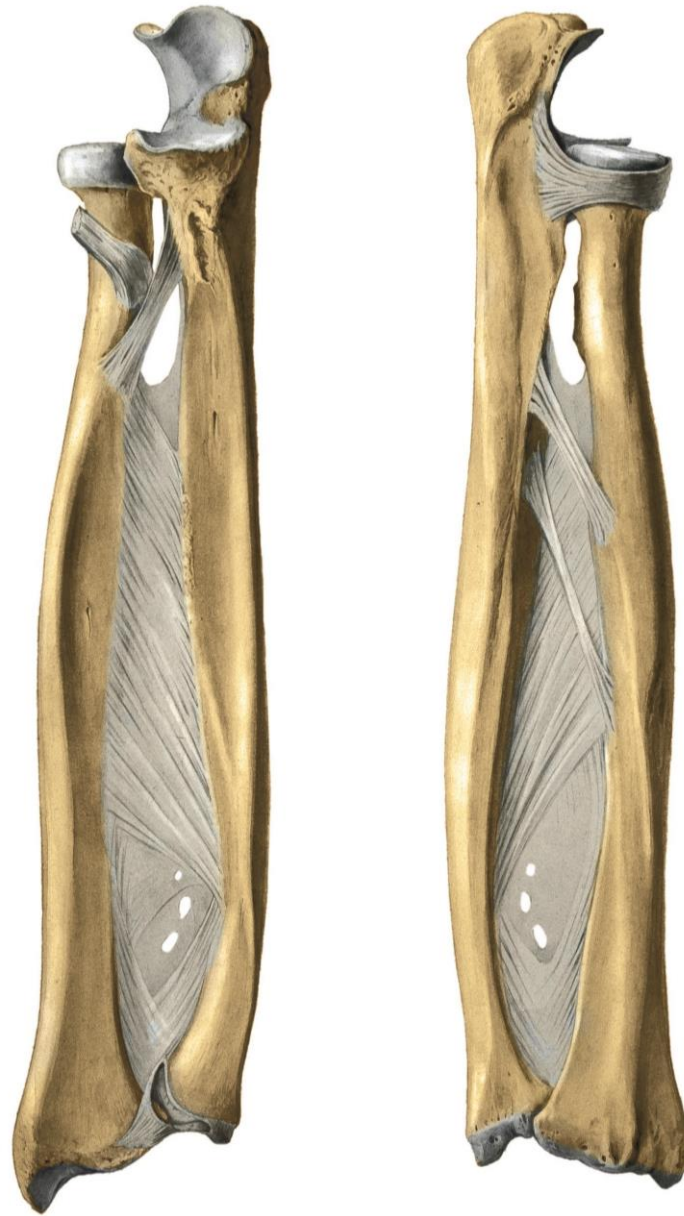

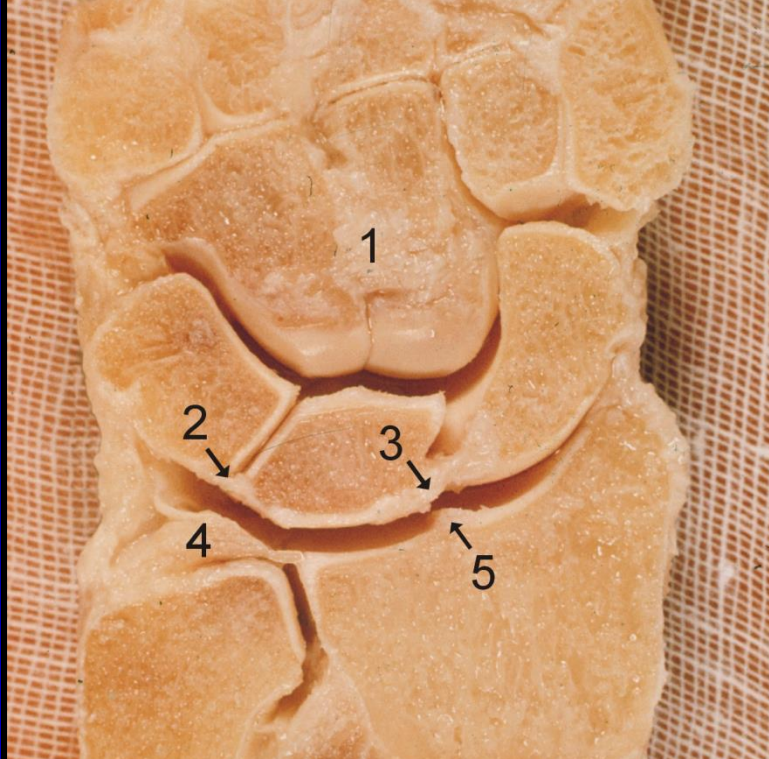

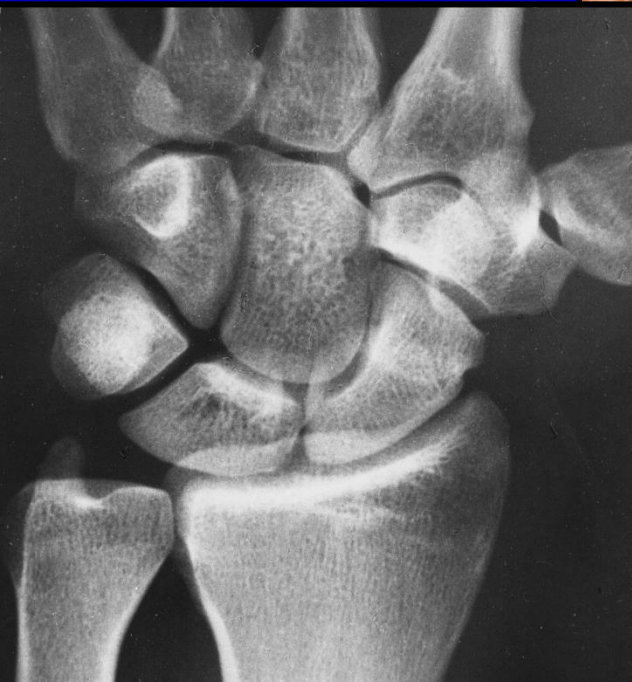

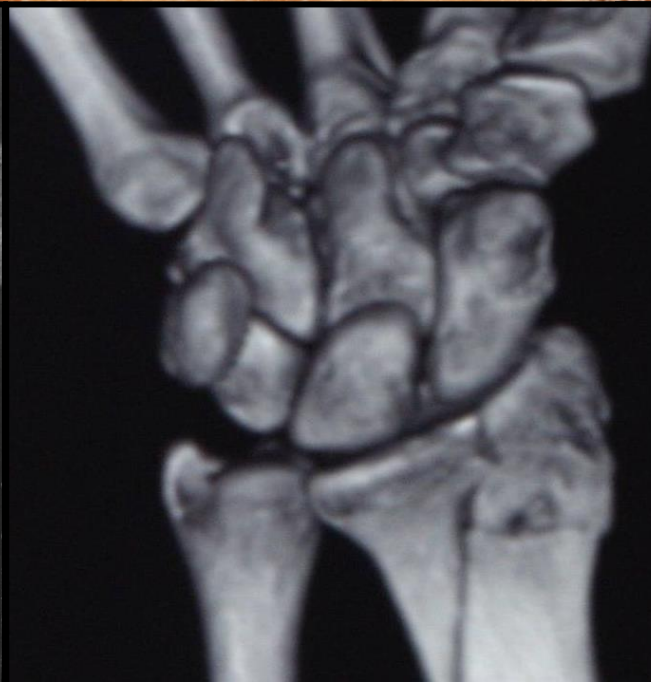

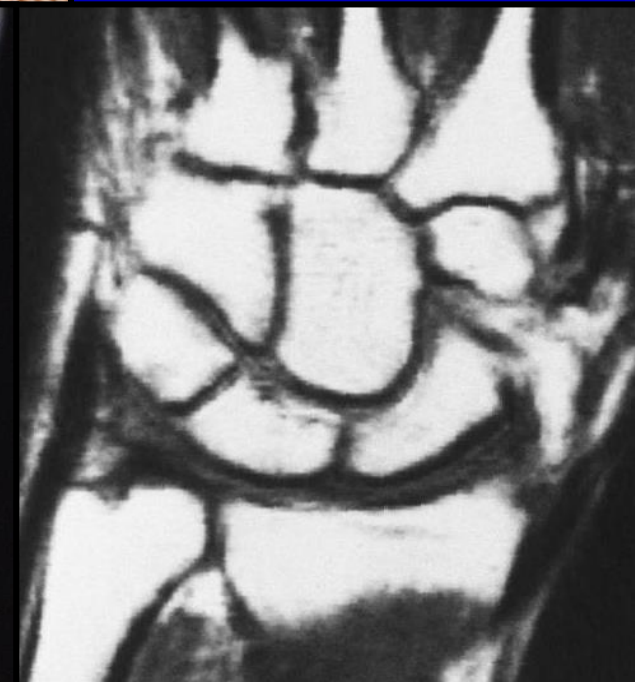

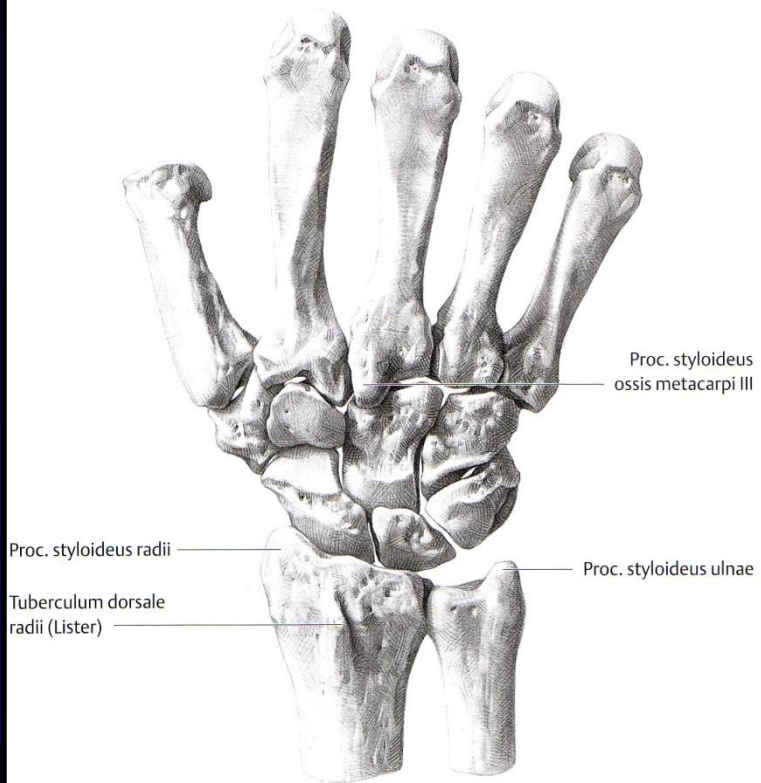

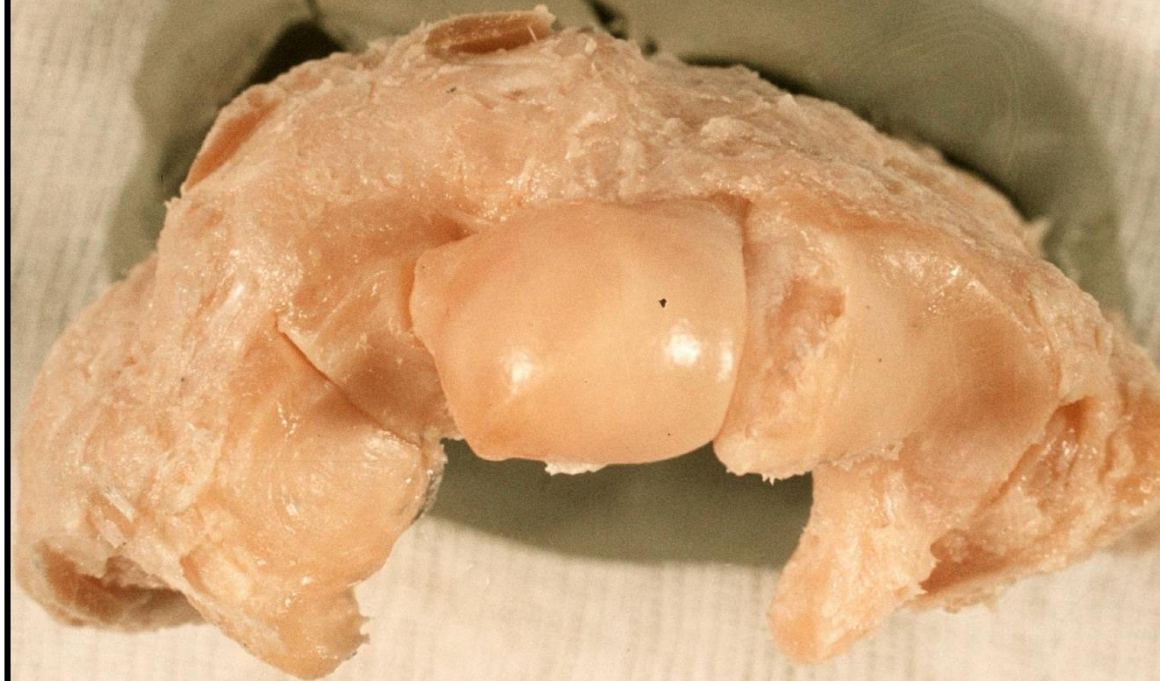

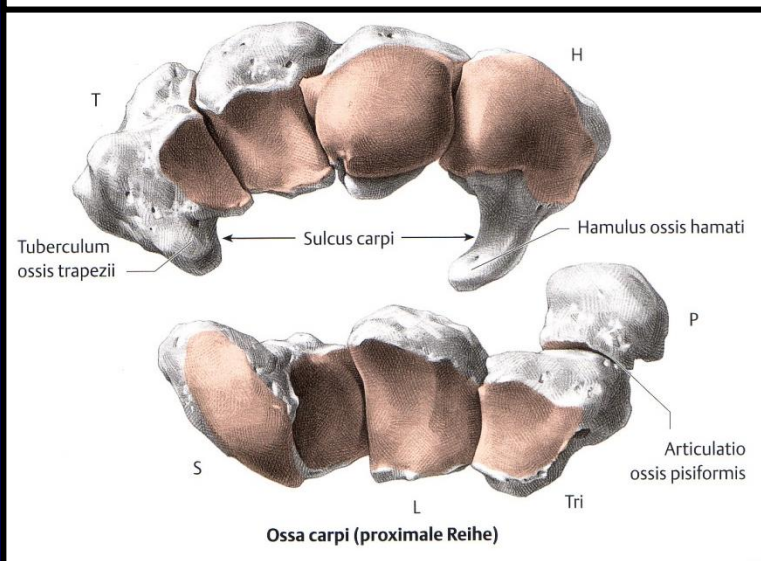

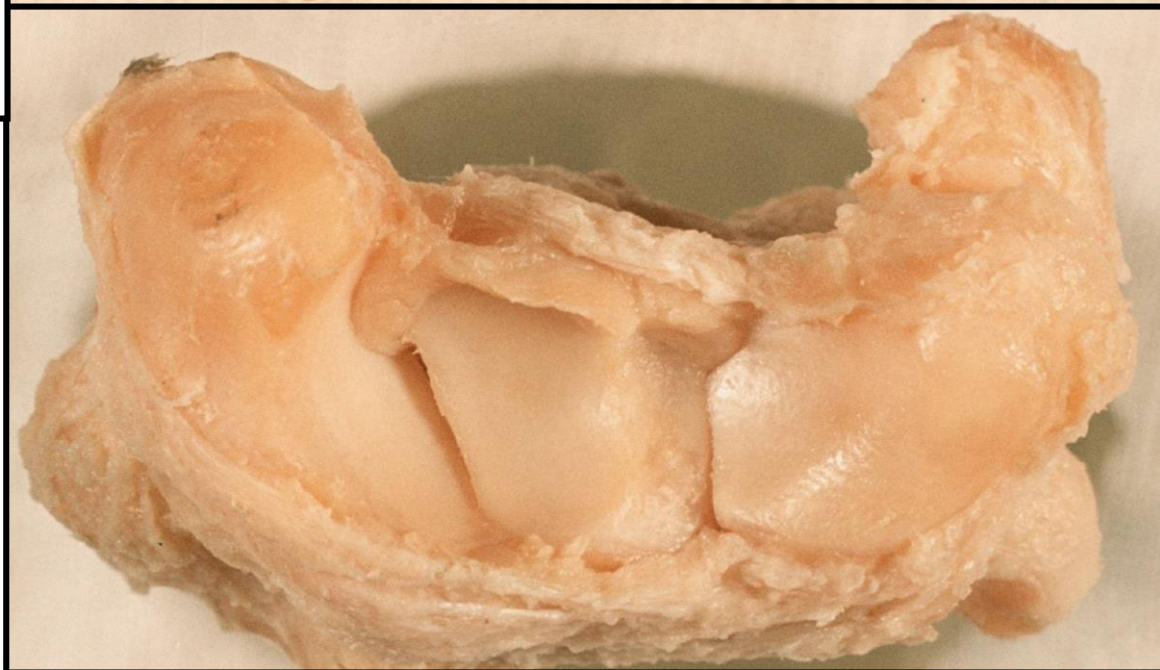

Vazy karpu

- Kapsulární
 - Volární
 - Dorzální
- Intraartikulární
 - S-L
 - T-L
 - C-H
- TFC komplex
 - Diskus
 - Radio- ulnární volární
 - Radio-ulnární dorzální







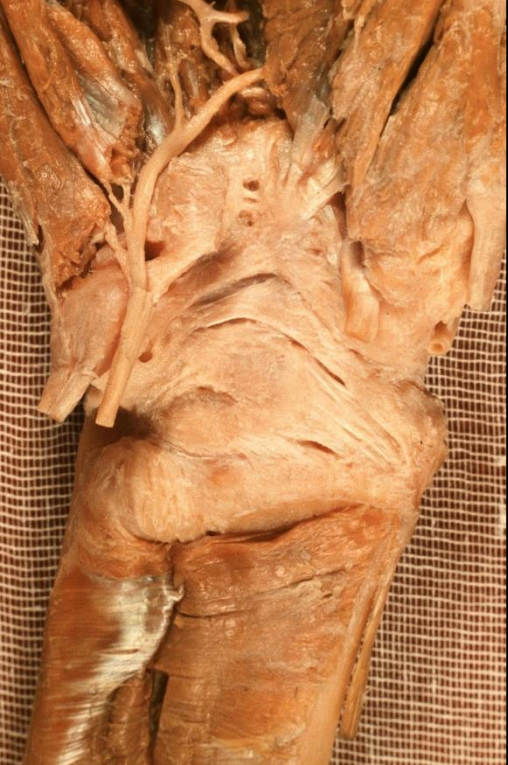

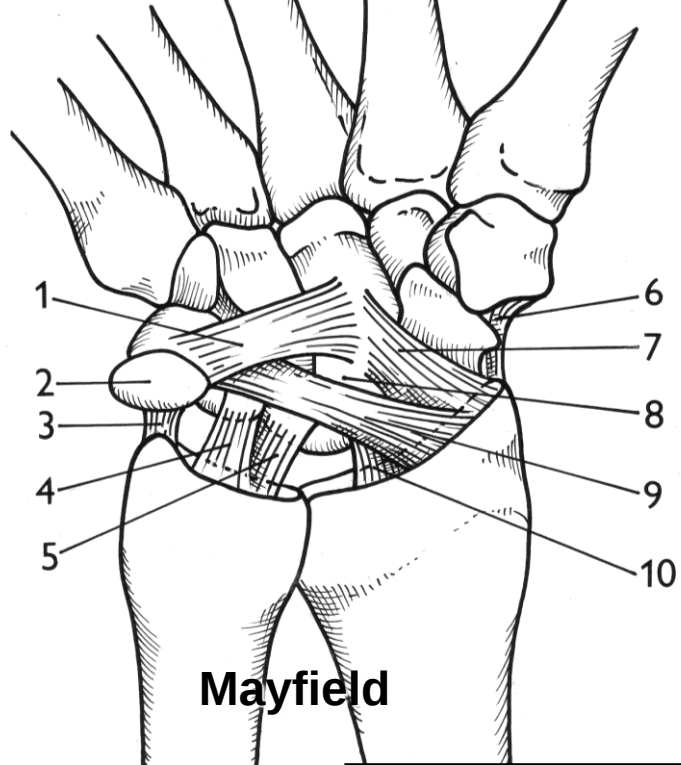

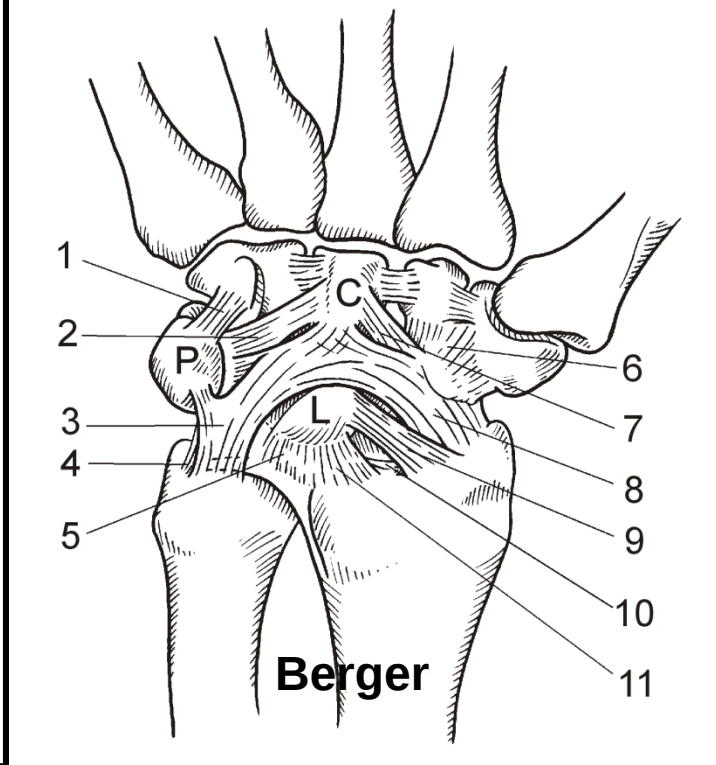

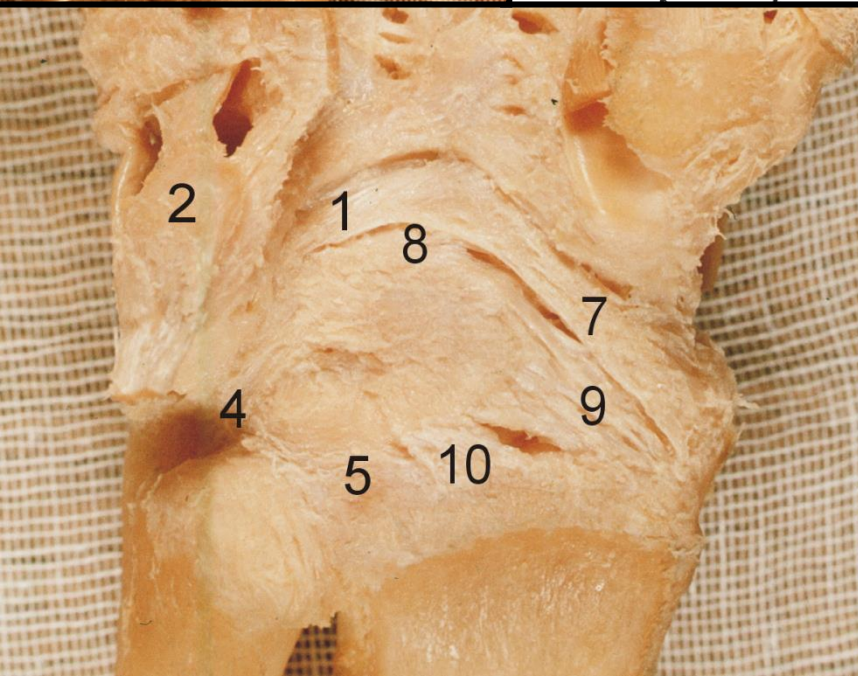

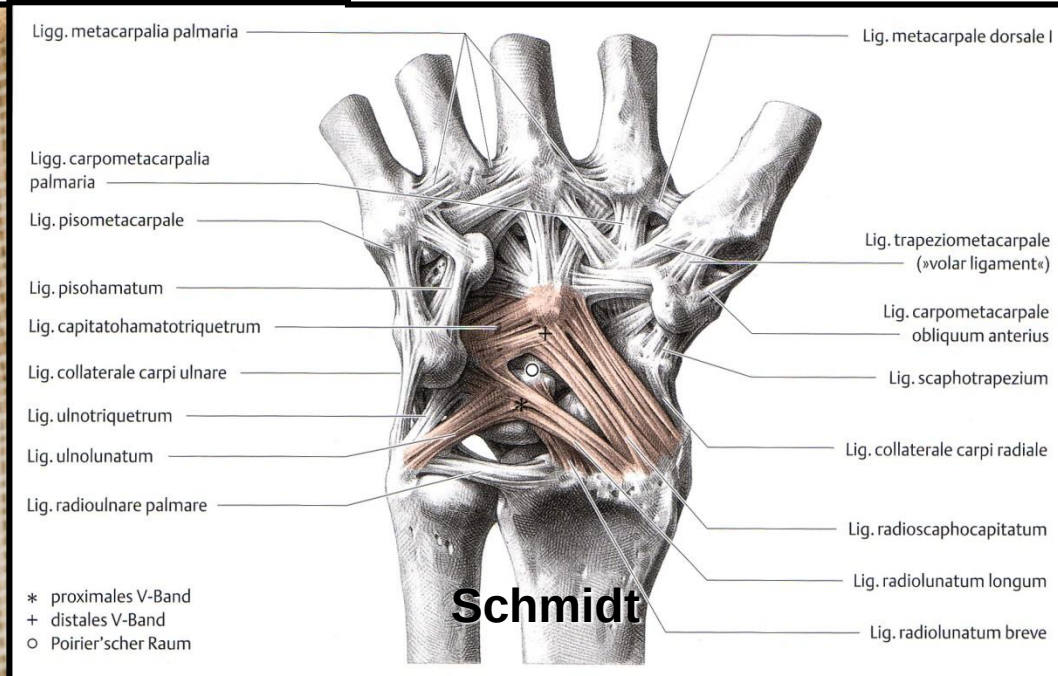

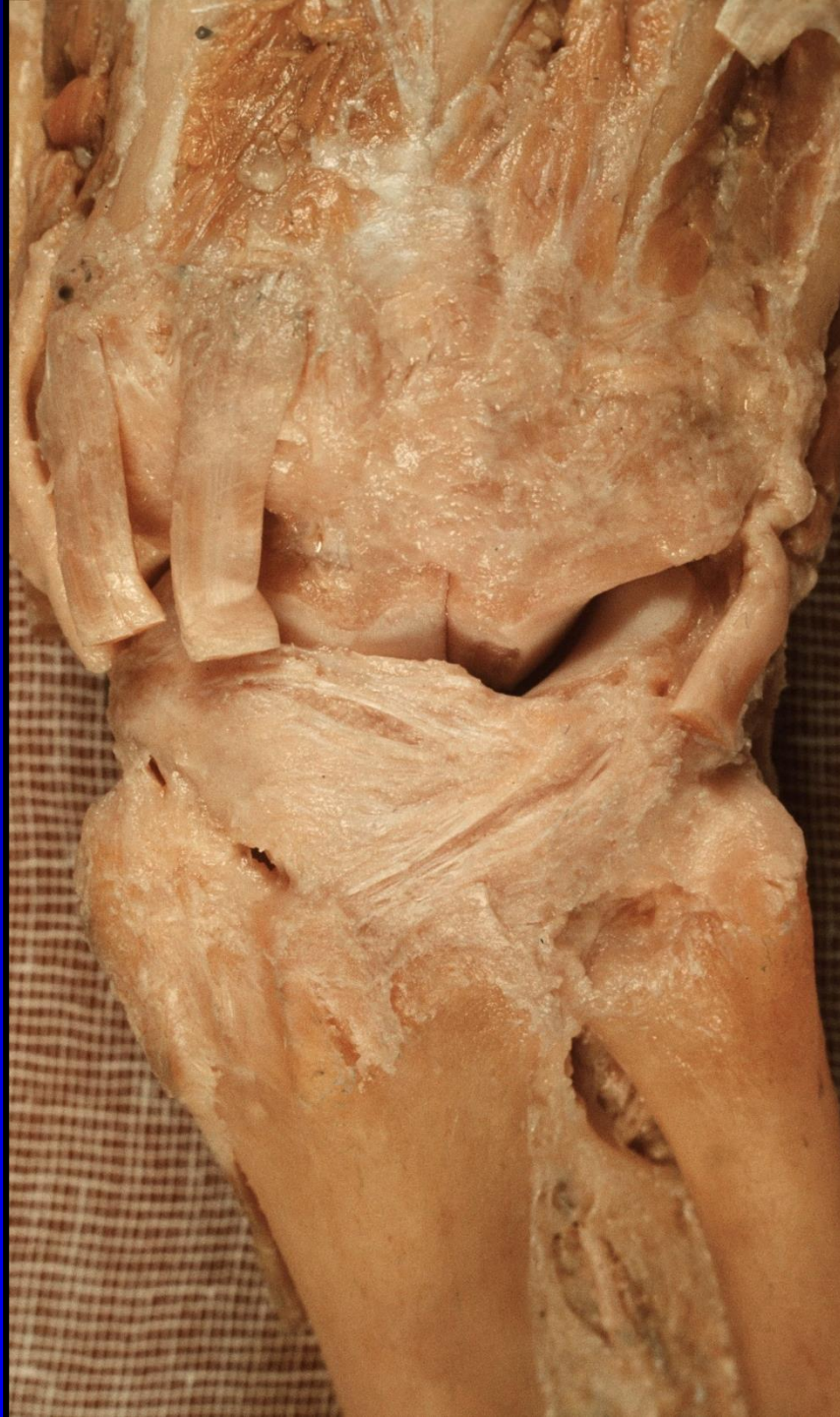

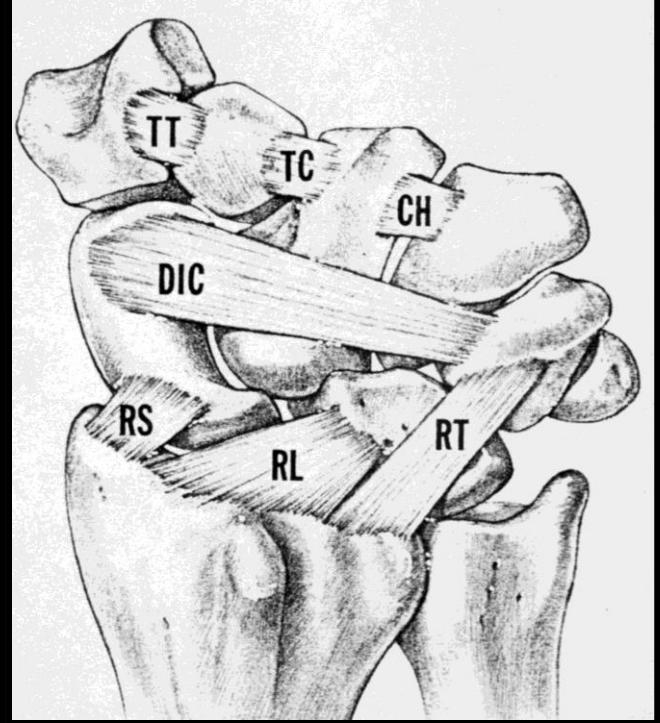

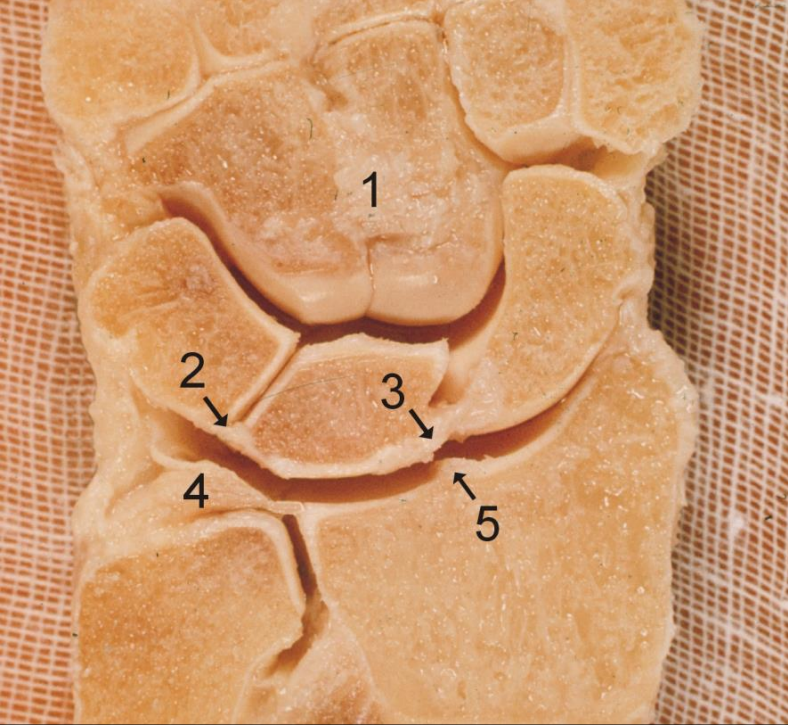

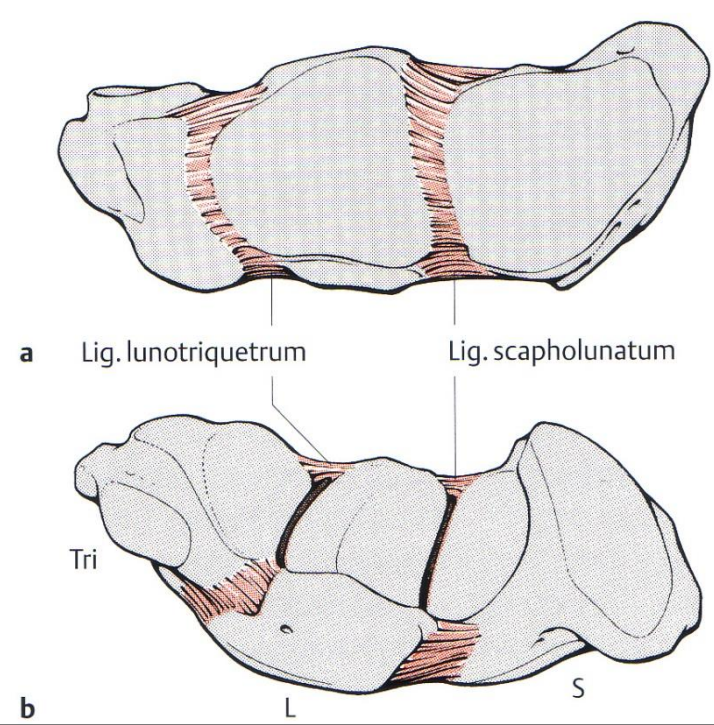

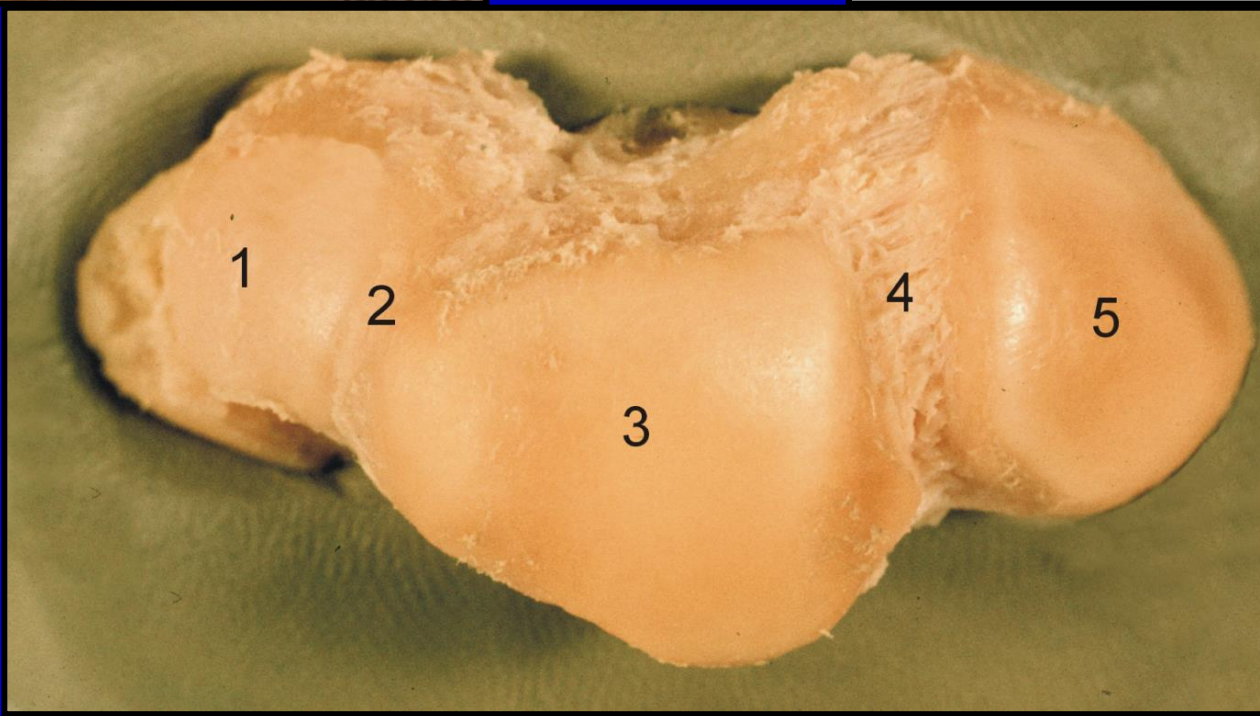

Biomechanika karpu



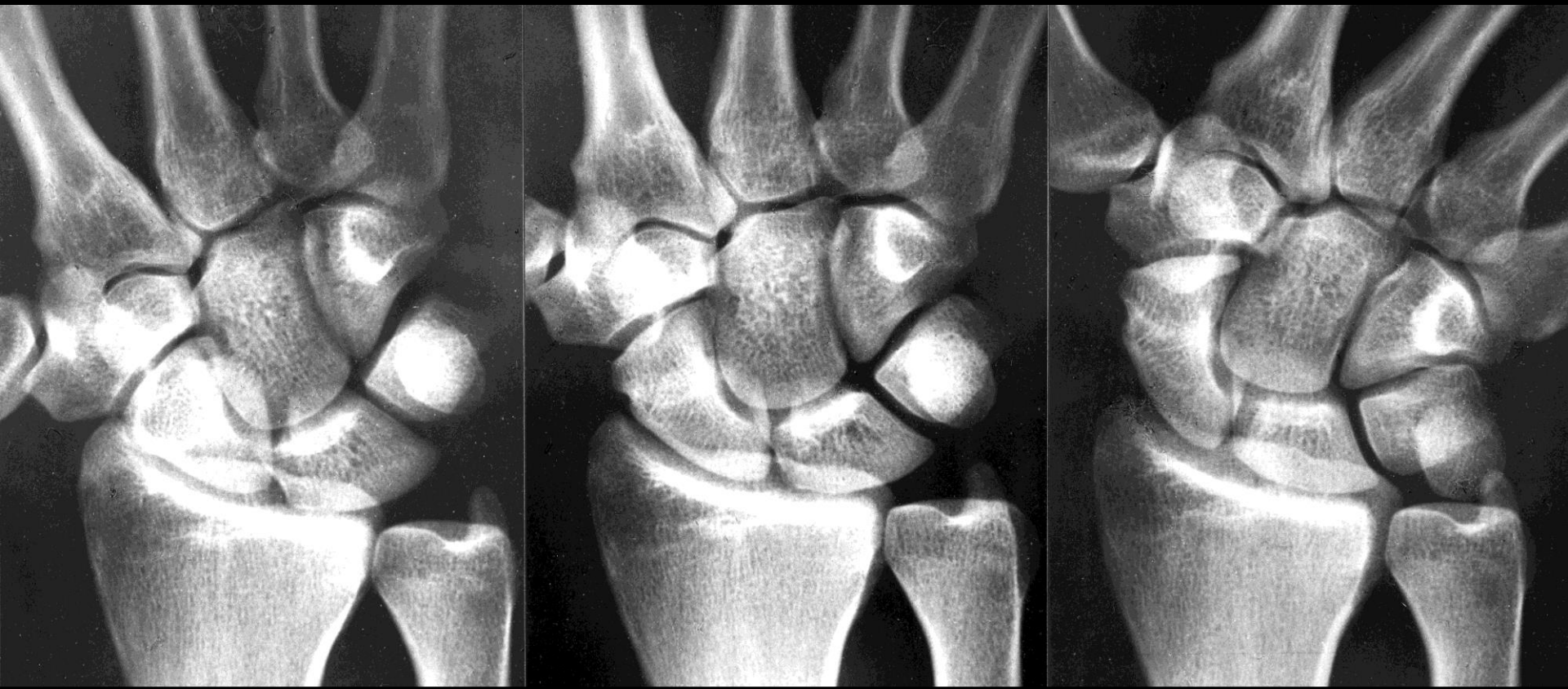

Biomechanika karpu

